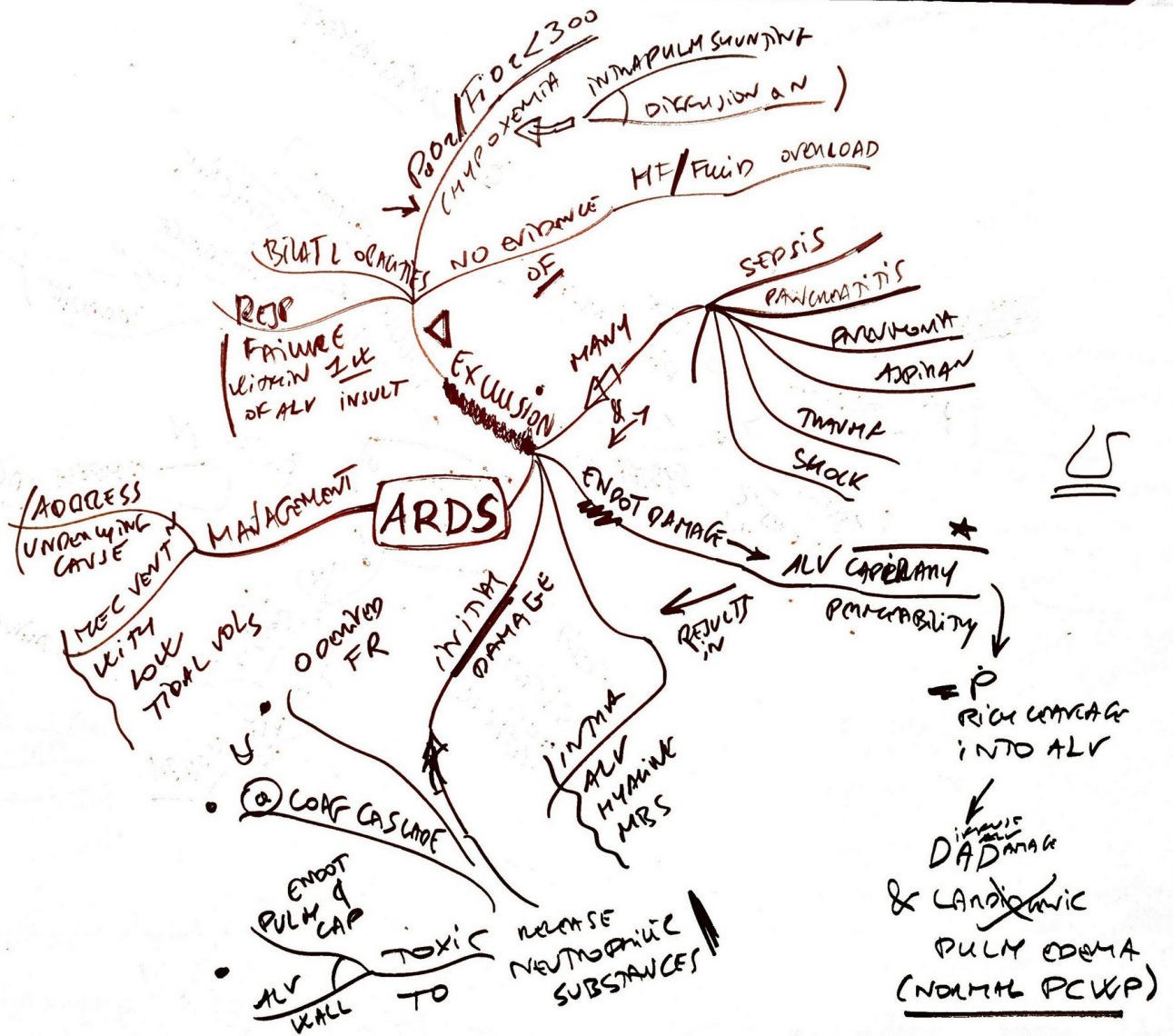
~~DEEP VEIN THROMBOSIS~~



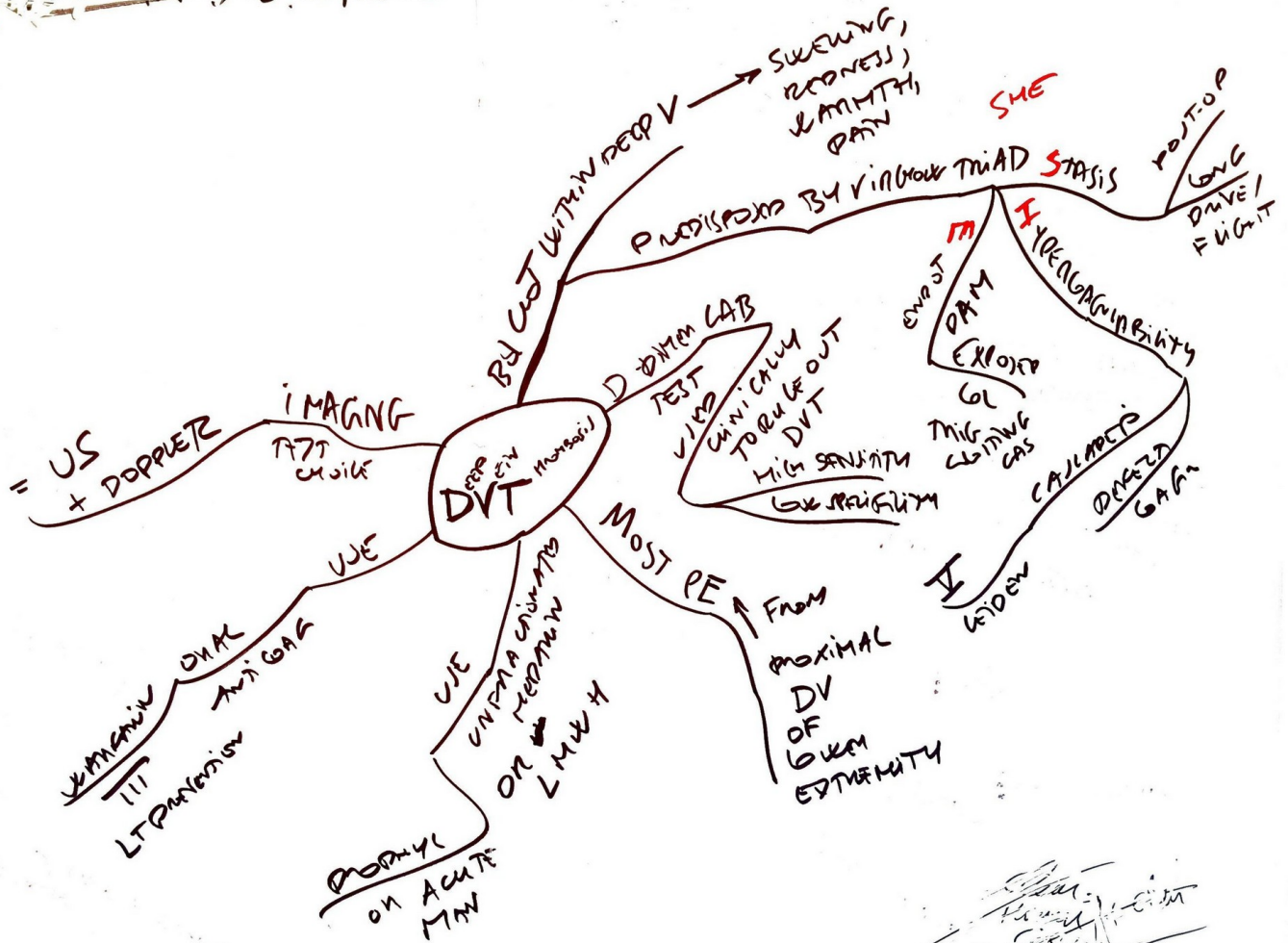

~~DEEP VEIN THROMBOSIS~~
DEEP VEIN THROMBOSIS

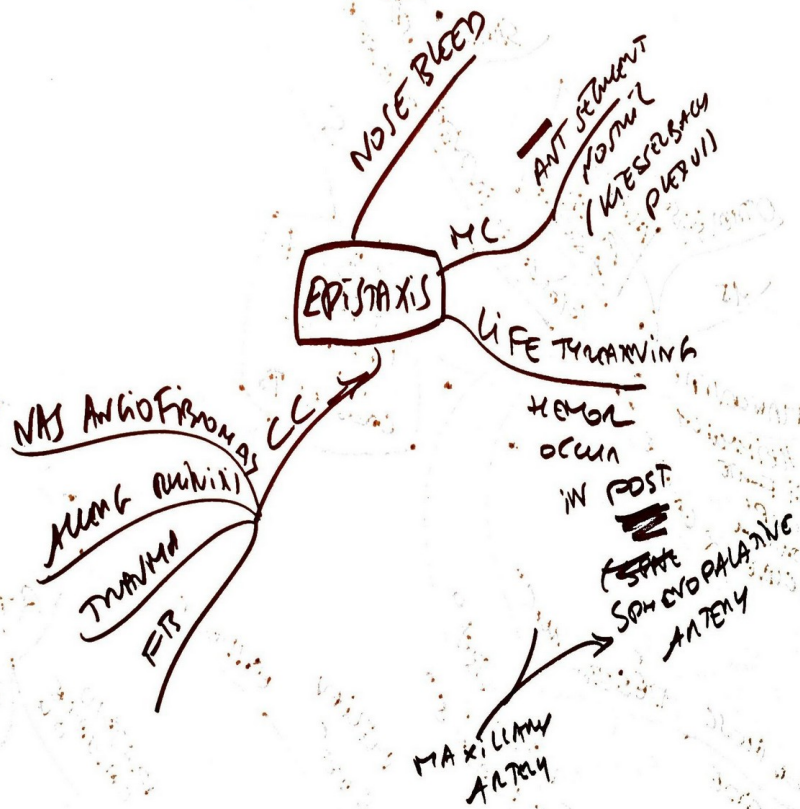

LUNG PHYSICAL FINDINGS

Q N	BREATHY SOUNDS	PERCUSSION	FREQUENCIES	TACTUAL DATA
PULMONARY OBSTRUCTION	} SIMPLE TEWJION	DULL		- ON AWAY FROM SIDE LES (IF LARGE)
ATELECTASIS (B O RSTV)				TOWARD SIDE OF LESION
		HYPER RESONANT	↓	-
				AWAY -
PNEUMOTHORAX	BRONCHIAL			
CONSOLIDATION (LP, PE) (PNE)			↑	-

- LATE IY CHARACTER
- EGOPHONY
- BRONCHOPHONY
- WHISPERED PECTHONIOLOGY

Flow/VOLUME loops





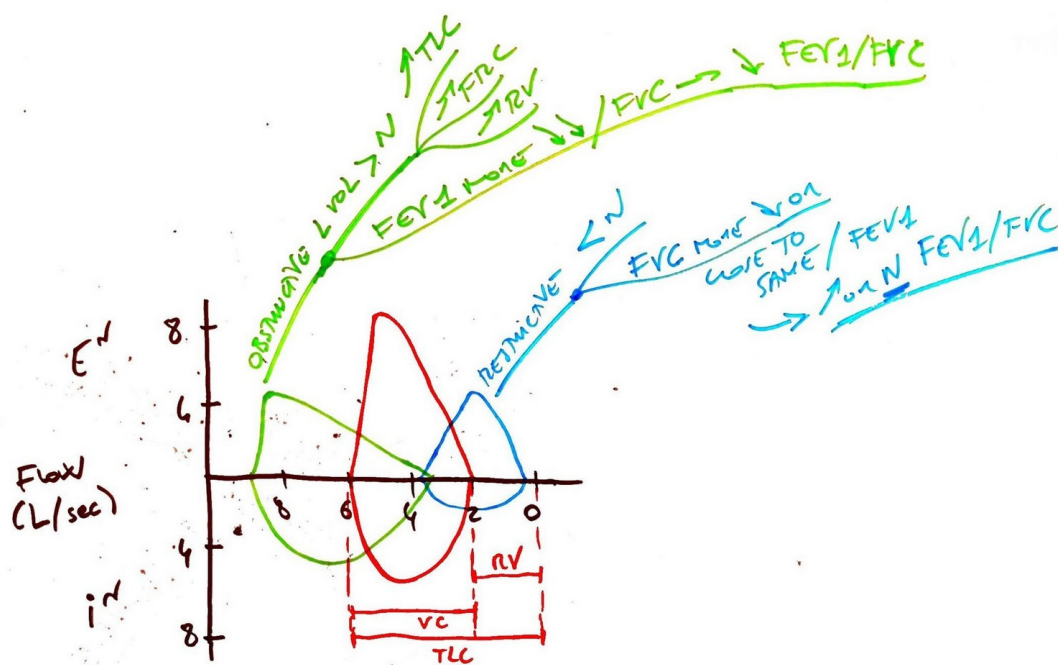

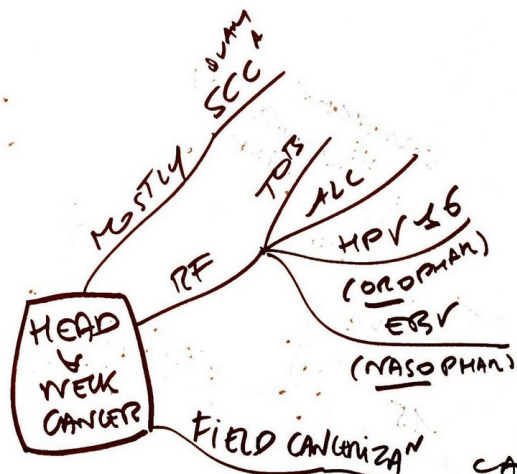

FIELD CANCERIZATION

CARCINOGEN DAMAGE
KIDNEY, LUNG, STOMACH, PANCREAS

MULTIPLE
TUMORS

* THAT DO NOT
INDEPENDENTLY
AFTER EXPOSURE

11D rejoin
18H





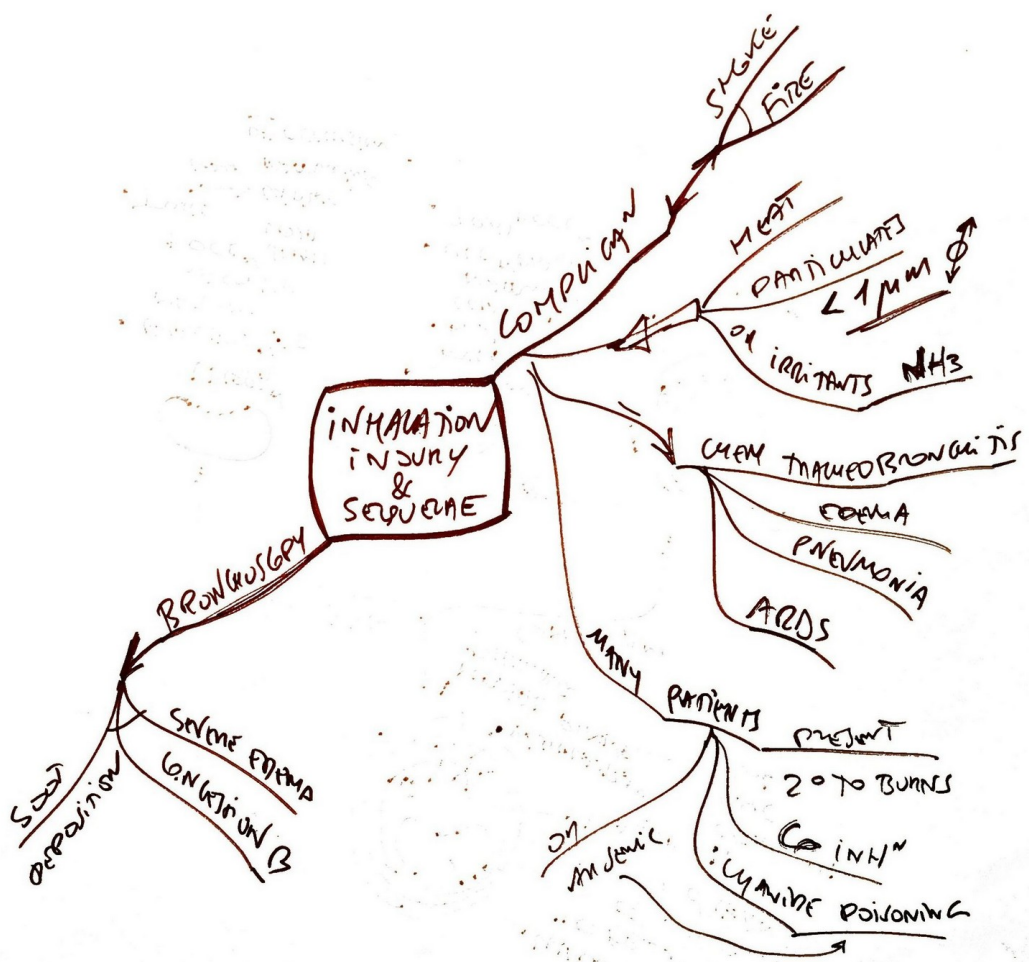

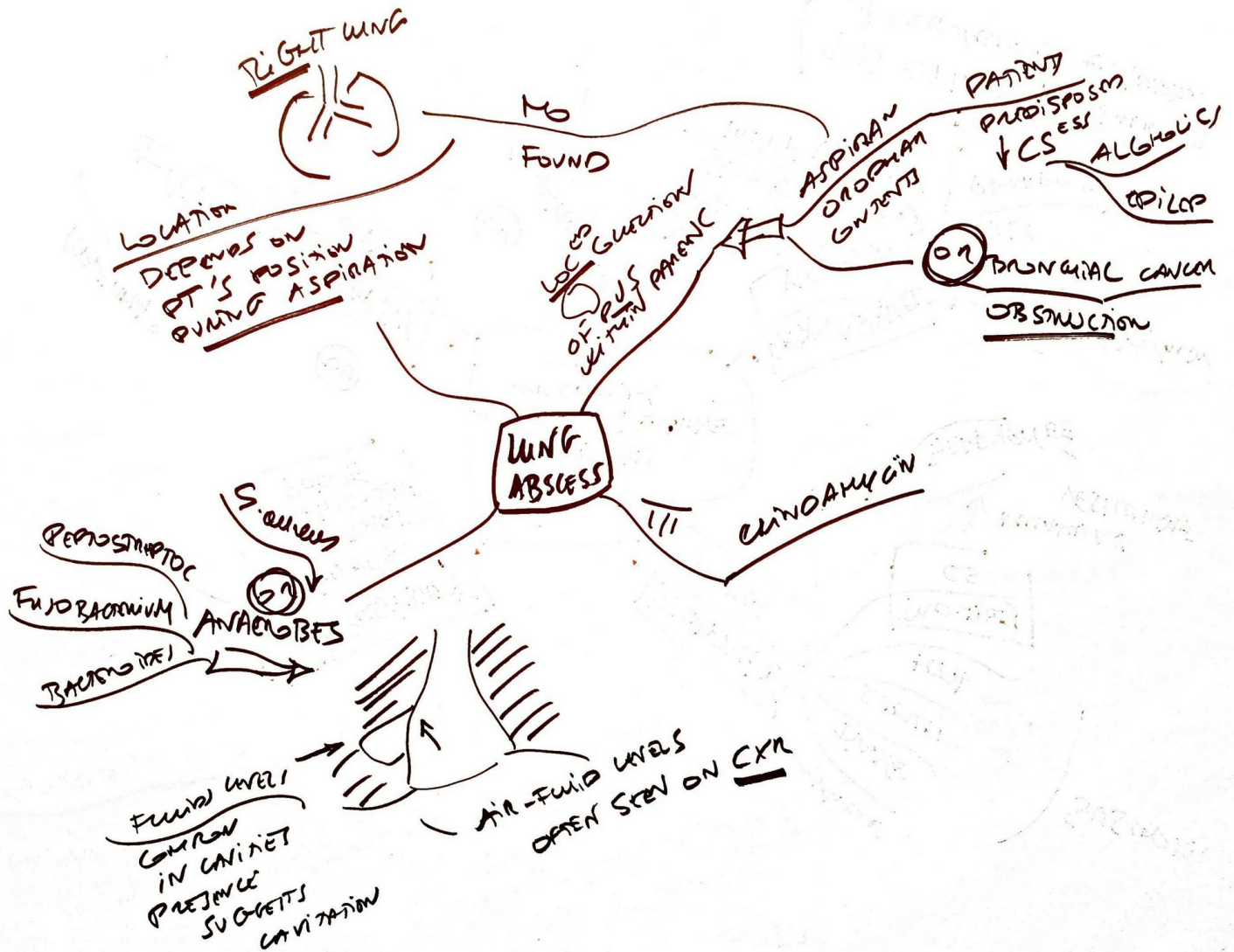

SPHERE OF COMPLICATIONS

- WHEEZING
- DIARRHEA
- FULMINATING
- NESTS OF NEUROENDOC
- CARCINOID SD
- MASS (ON) EFFECT
- SVC SD
- PANGASTIC TUM
- HORNER SD
- ENDOC (PANCREAT)
- REC LAR N COMPRESSION (HOARSENESS)
- EFFUSIONS (PNEUM on PLEUR)

HISTO

- BRONCHIAL
- CARCINOID
- SMALL
 - SQUAMOUS
 - ADENOCARCINOMA
 - SMALL CELL
- ADENOCARCINOMA
 - PERIPHERAL
 - CENTRAL
 - BRONCHIOALVEOLAR

LEADING CAUSE OF CANCER DEATH

- CIGARETTES
- AIR POLLUTION
- RADON
- ASBESTOS
- FAMILY HISTORY
- GENETIC FACTORS

PRESENTATIONS

- HEMOPTYSIS
- COUGH
- WHEEZING
- OBSTRUCTION
- PNEUMONIA
- METASTASES
 - LYMPHATIC
 - HEMATOGENOUS
 - DIRECT EXTENSION

MC THAN 10 NODS

- BRAIN
- BONE
- LIVER
- LUNG
- ADRENAL
- TESTIS
- OVARY
- BLADDER
- PROSTATE
- COLON
- RECTUM

RE

- STAGES
 - I
 - II
 - III
 - IV
- PROGNOSIS
- TREATMENT
 - SURGERY
 - CHEMOTHERAPY
 - RADIATION
 - TARGETED THERAPY

OTHER

- CARCINOMA IN SITU
- PRE-INVASIVE LESIONS
- ACTH (CUSHING SD)
- SIADH
- ANTIBODIES AGAINST PRESYN CO
- PARANEOPLASTIC SYNDROME
- NEURONAL
- PANCREATIC
- SVC
- SUBCUTANEOUS
- PERIPHERAL
- MYOGENIC
- CHONDROGENIC
- OSSEOUS
- HEMANGIOMA
- TERATOMA
- LIPOMA
- ANGIOMA
- NEURINOMA
- GLIOMA
- EPENDYMOGLIOMA
- OLIGODENDROGLIOMA
- ASTROCYTOMA
- OLIGASTROCYTOMA
- GLIOBLASTOMA
- MELODYSPLASIA
- MYELOID
- LYMPHOID
- PLASMA CELL
- MYELOID
- LYMPHOID
- PLASMA CELL





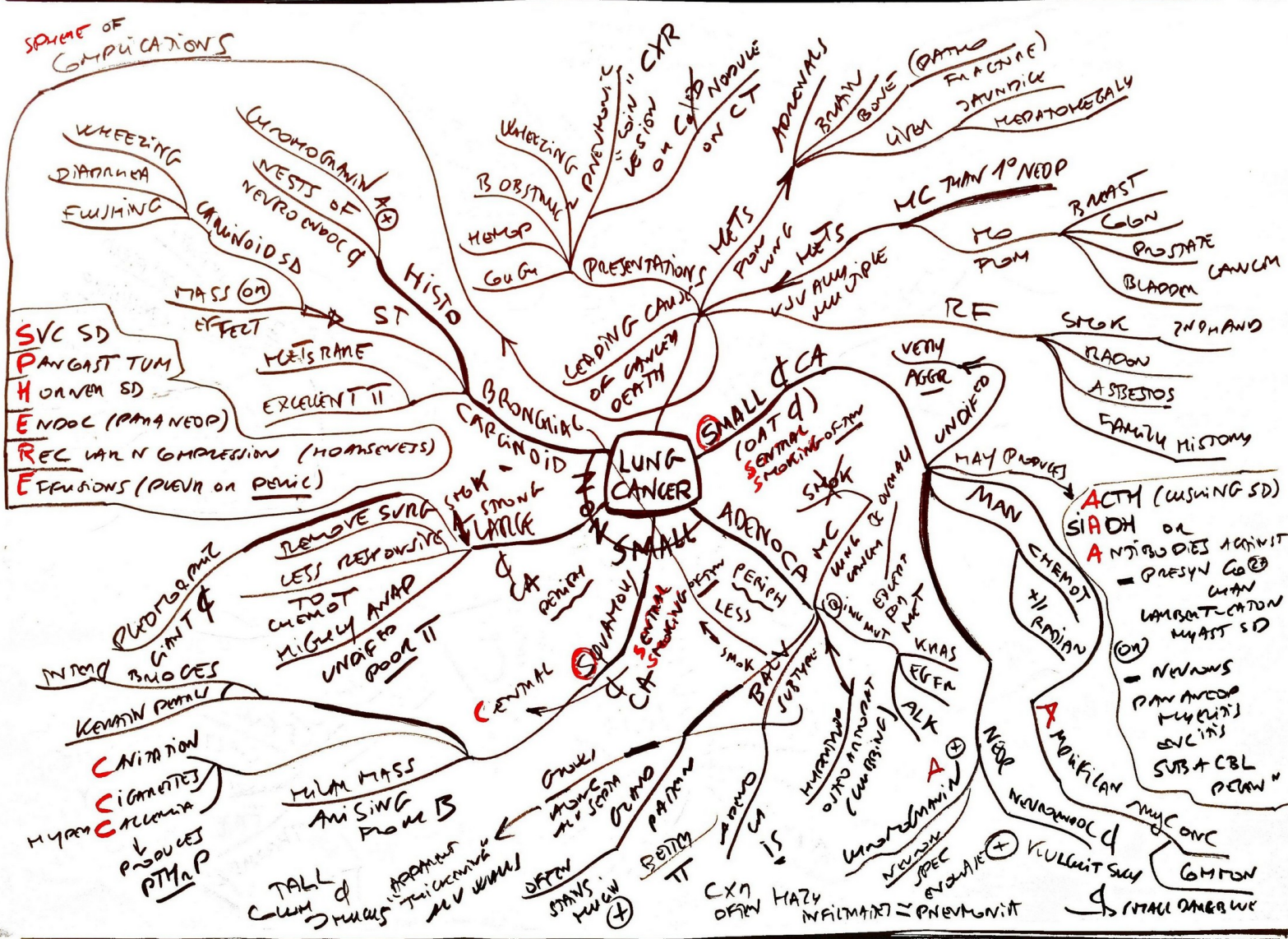

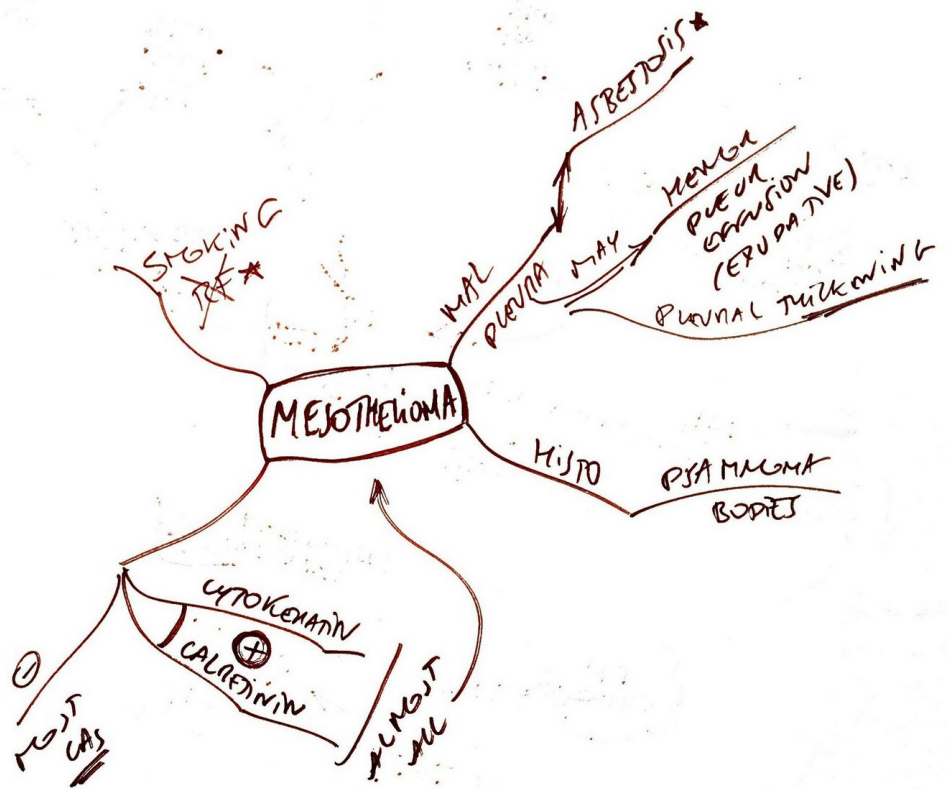

BC
SM-HYPERTROPHY
CUNSCUTAN SPINALS
(SHOOPIT FORMS)
COMMON & MUCUS (PUG-1)
- CHANCOT
LEADEN
CUNSTALS
LEDIC HEADGONE
DOUBLE POINTED
NEEDLE LIKE
B. T. M. O. O. K.

MEDIA CHONDRINE
CHALLENGE
SQUAM
STRESS
ALONG
VIRA UNIS
MUCUS PLUGGING
PULSUS PARADOXUS
HYPOXEMIA
TRACHEA

PULMONAT SPUT
REC
HEMOP T
DIG CURRING
PENMANENTLY
BOSSIN
DILAT
AIR TRAPING
A LUMEN CLOSURE
PREMATURELY
AT HIGH L VOL
PFTS
V/Q MISMATCH
C HYPOXIC PULM VC
CHRONIC BRONCHITIS

↑ PVR & ↑ FRC
ATLC
↓ FEV1 (MALLMAN)
↓ FEV1
↓ FVC

OBSTRUCTIVE
LUNG
DISEASES
ASTHMA
EMPHYSEMA
"PINK PUFFERS"
"BLUE BOATERS"

CHRONIC BRONCHITIS
"BLUE BOATERS"

FINDINGS
WHEEZING
CRACKLES
CYANOSIS
(HYPOXEMIA
DYSPNOEA)
CO2 RETENTION
2° POLYCYTHEMIA
HYPER TROPHIA
- PHISIA

PATHO

PROLIFERATIVE
GUM
73M
IN 1Y 2 WEEKS
FOR 75006

MUCUS SECRETING
GLANDS IN
BRONCHI

RED INDEX
= GLAND/WALL

CARTILAGE

WALL

EXHALAN
THROUGH
PUPPY LIPS
BARREL
SHAPE
CHEST
CXR
PAINFUL
CXR

PARANASAL
SINUSITIS
OFFIC
THRO LOXN LGBES
SMOKING
FRIES
UPPER LOBES
"SPICE
MIST"
UP

↑ Compliance
↑ ALBI
↑ Elastic
FIB
↑ ELASTIC
ACTIVITY
↓ DLCO
↑ Compliance
↓ RESIL
ENLARGEMENT
IN SPACES

FINDINGS
CUGH
WHEEL



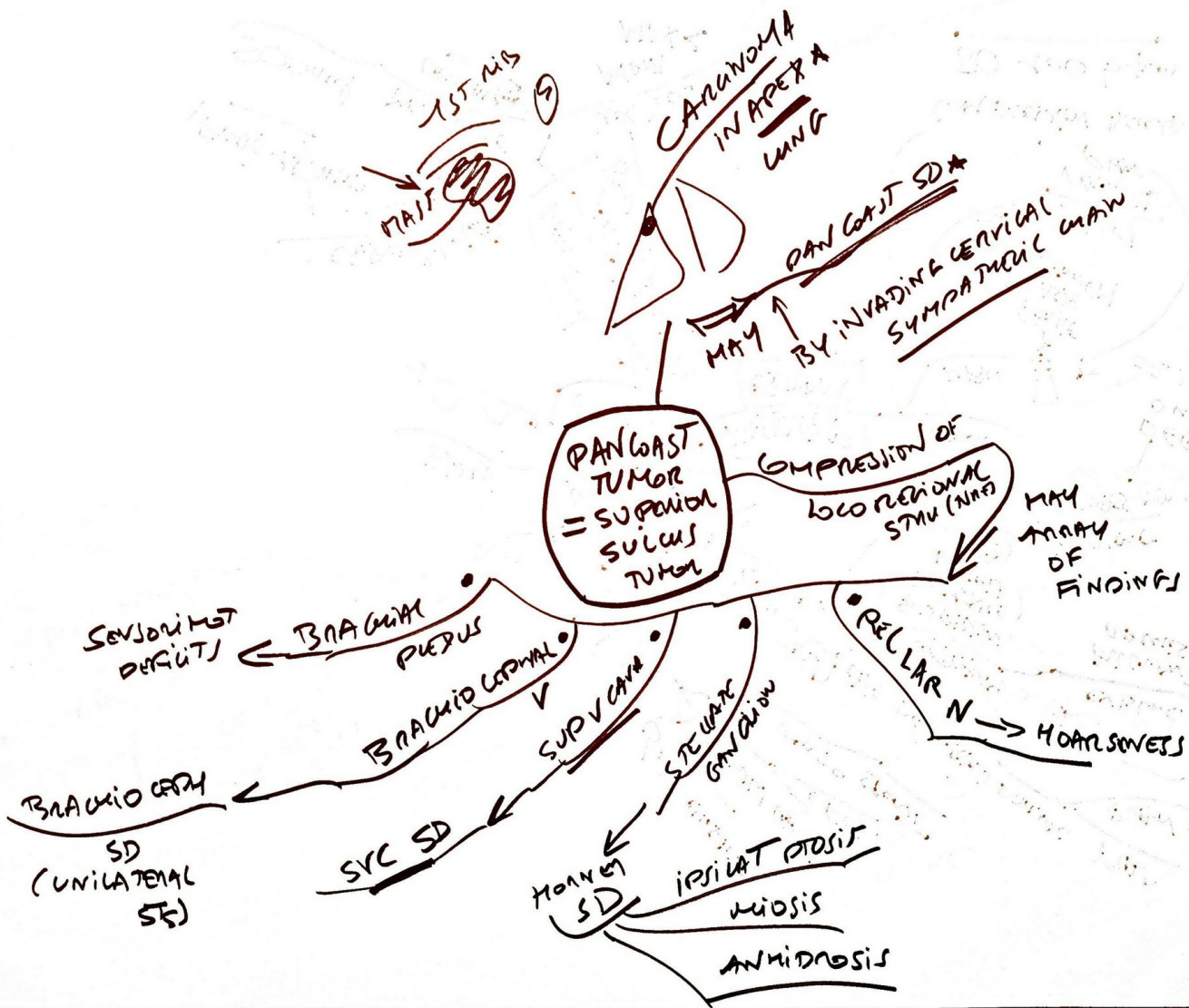

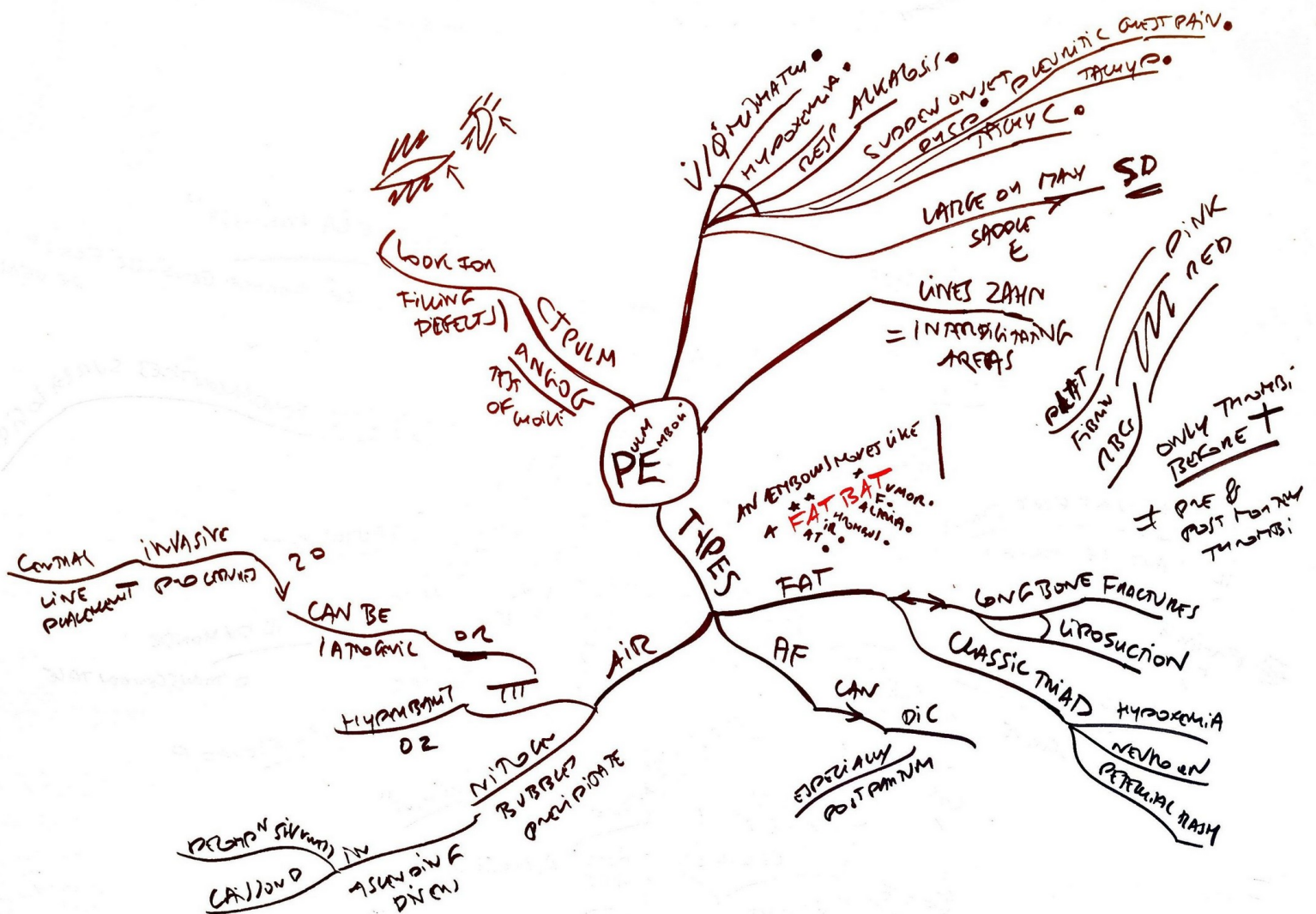

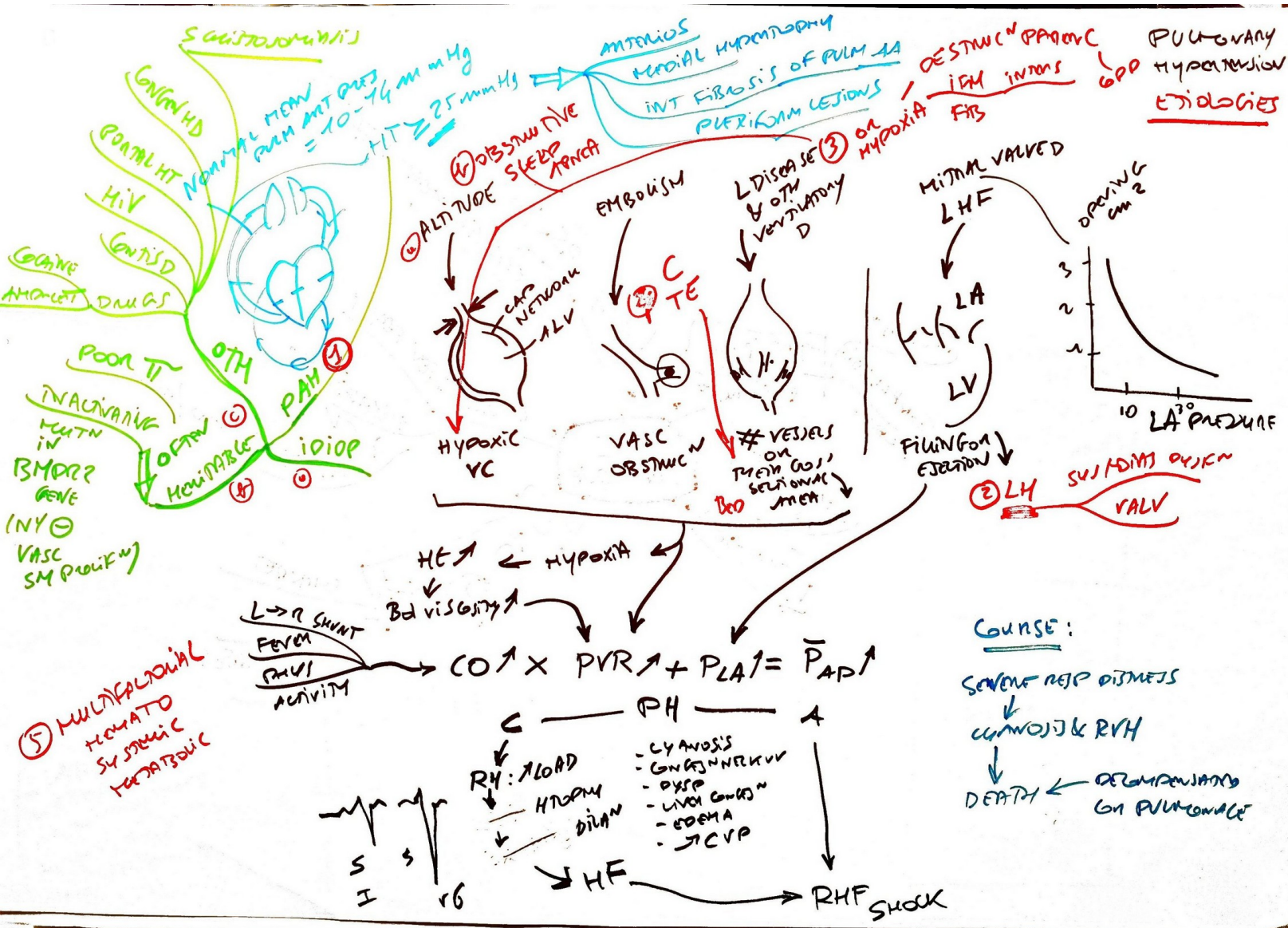

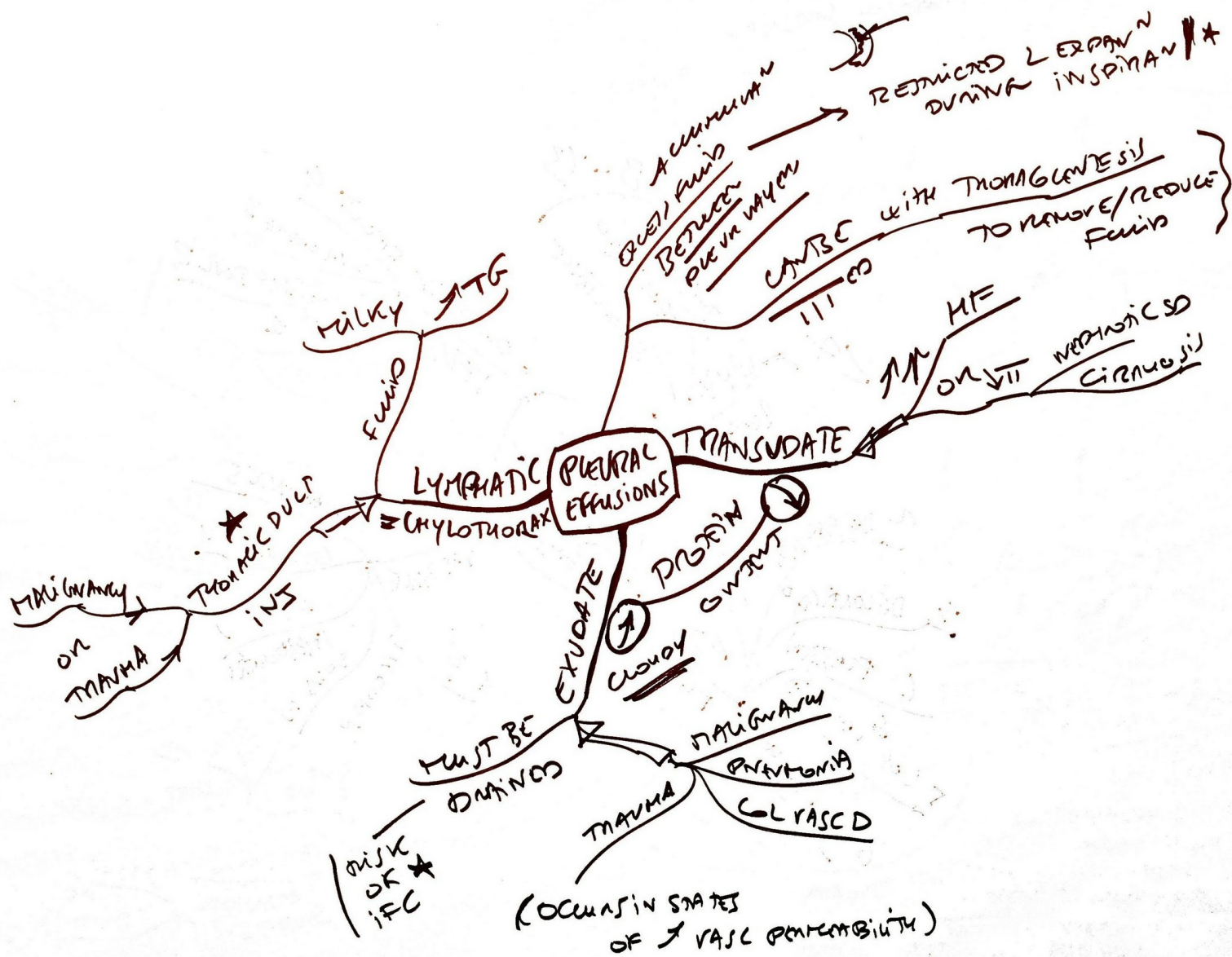

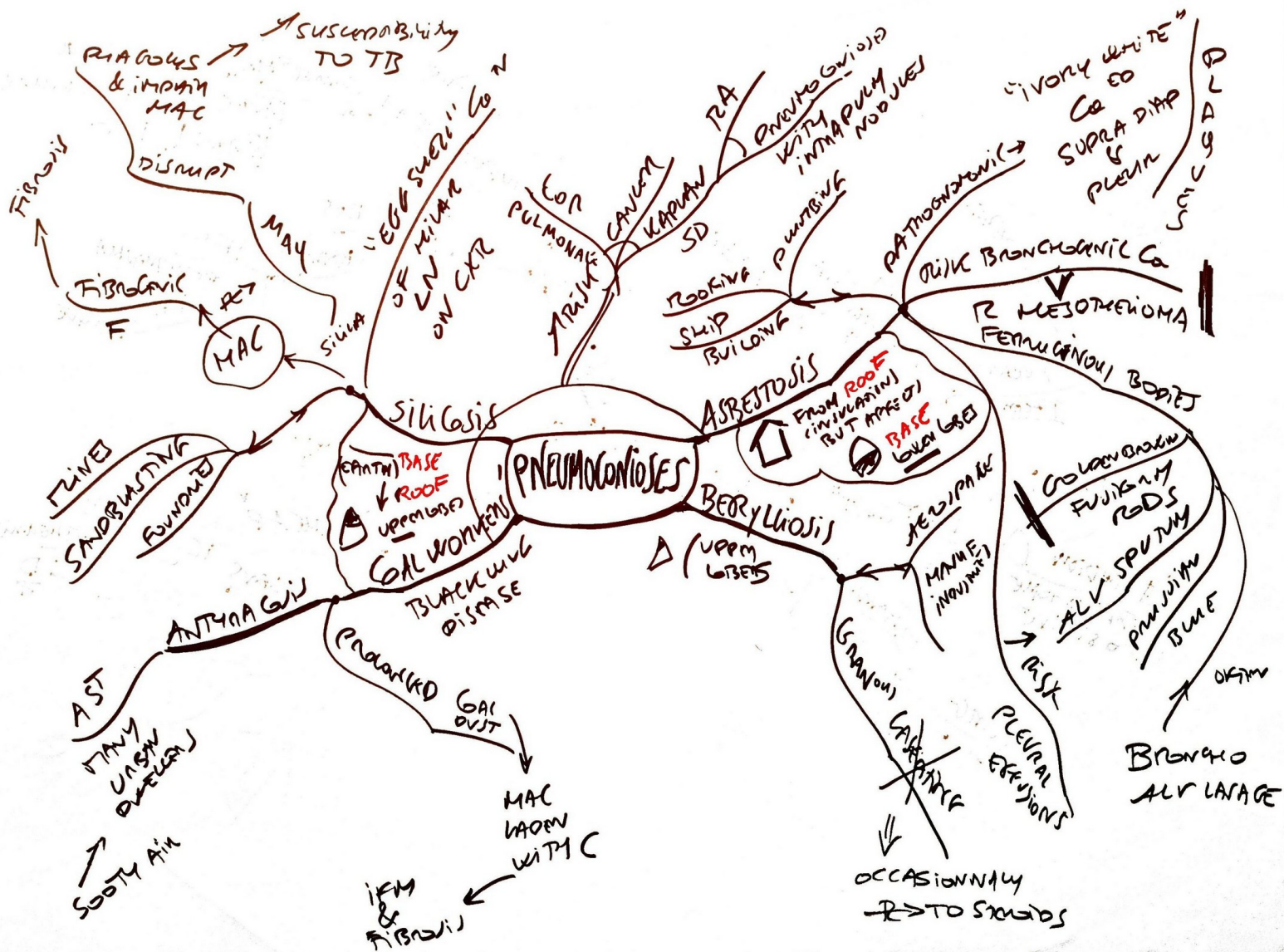

DAYS	CONGESTION 1-2	RED HEPATIZA ⁿ 3-4	GRAY HEP ⁿ 5-7	RESOLUTION 8+
FINDINGS	<u>RED PURPLE</u> PARTIAL CONJUGATION EXUDATE WITH MOSTLY <u>RBCs</u>	<u>BROWN</u> CONSOLIDATED * <u>FIBRIN, RBCs & WBCs</u>	<u>UNIFORM</u> <u>WBCs & FIBRIN</u>	ENZ DIGEST COMPONENTS OF EXUDATE



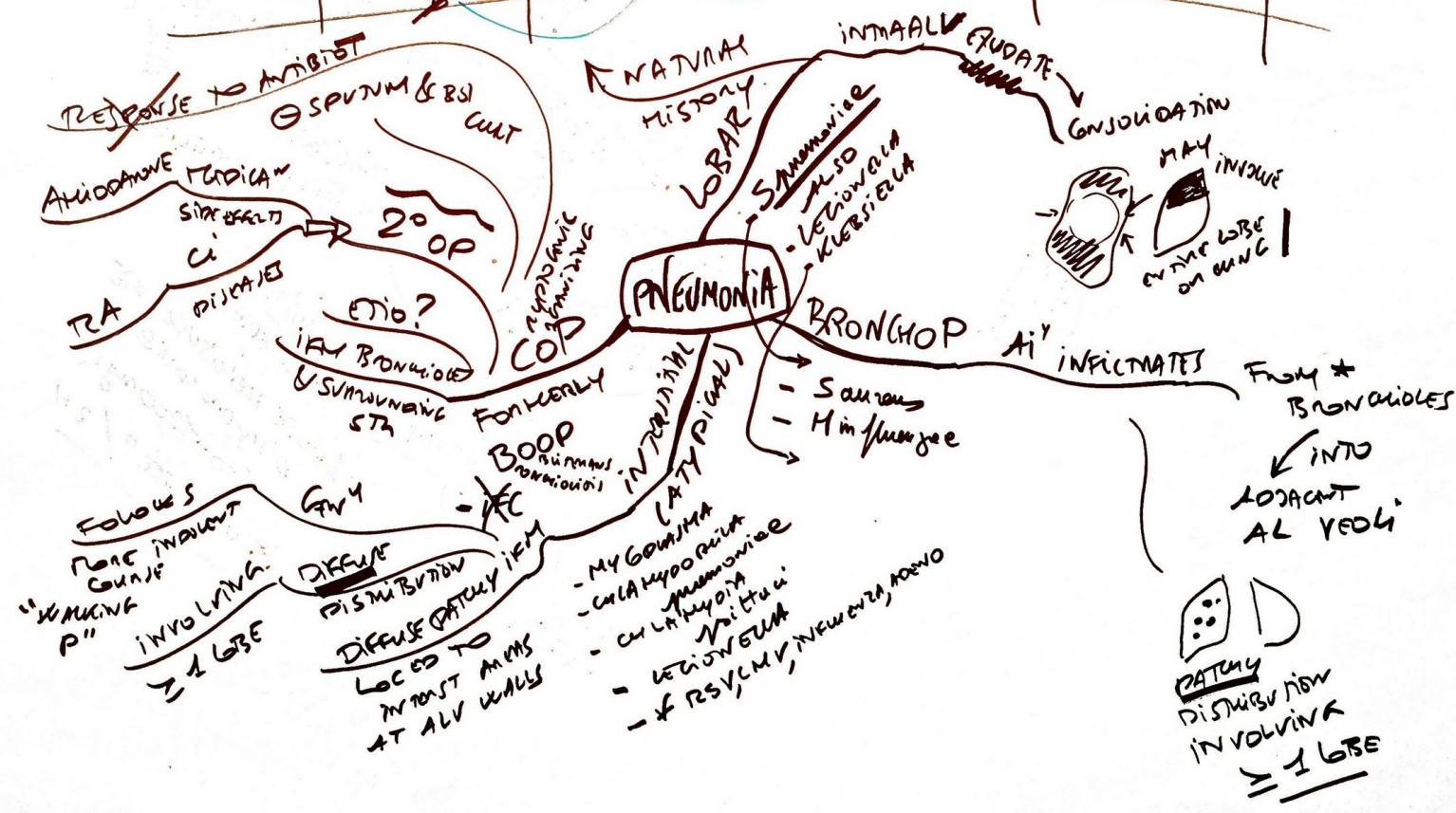

- DYSPNOEA, UNEVEN CHEST EXPANSION
- CHEST PAIN, TACTILE FREMITUS, HYPERRES & BUBBLY SOUNDS ALL ON THE AFFECTED SIDE *



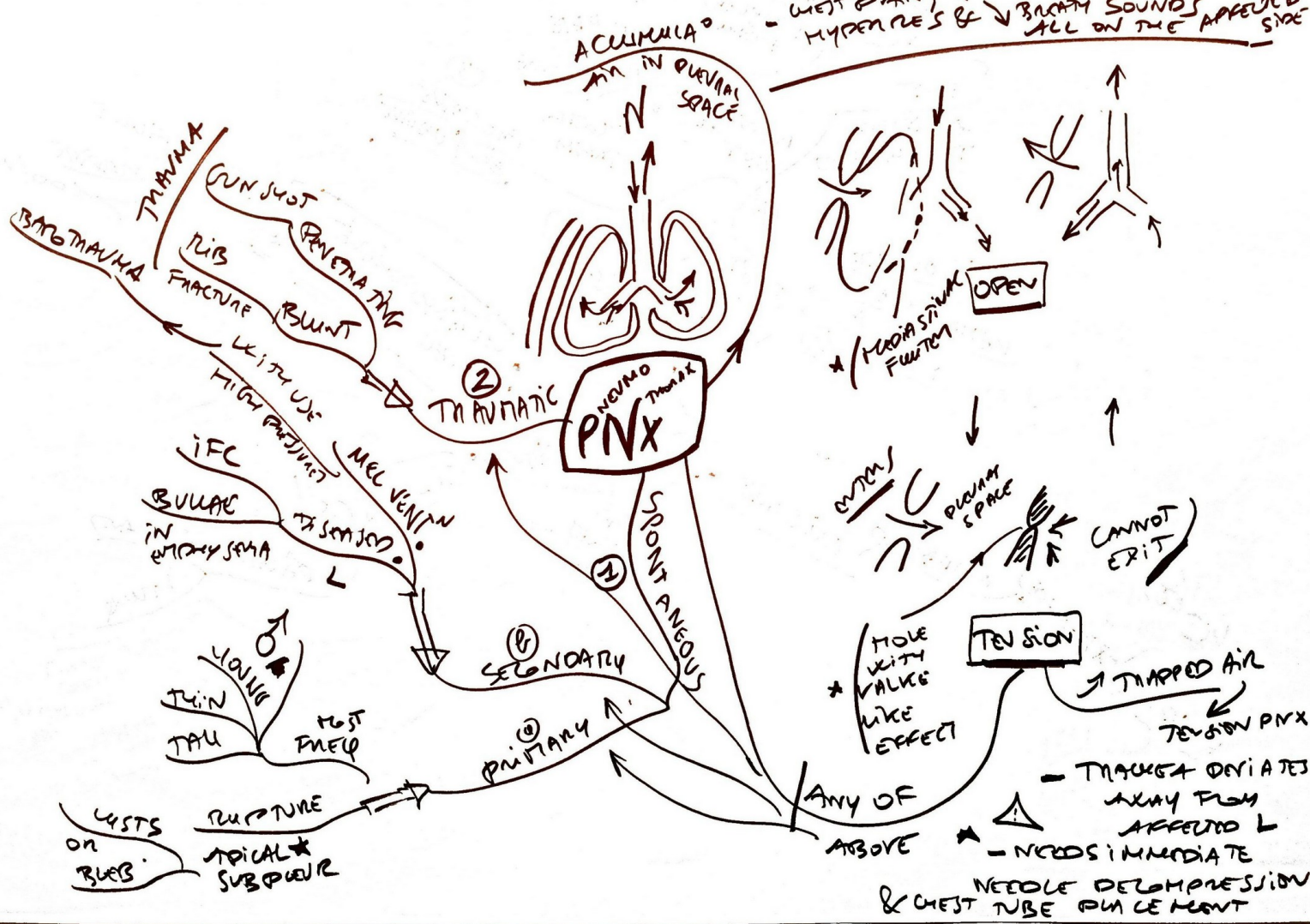

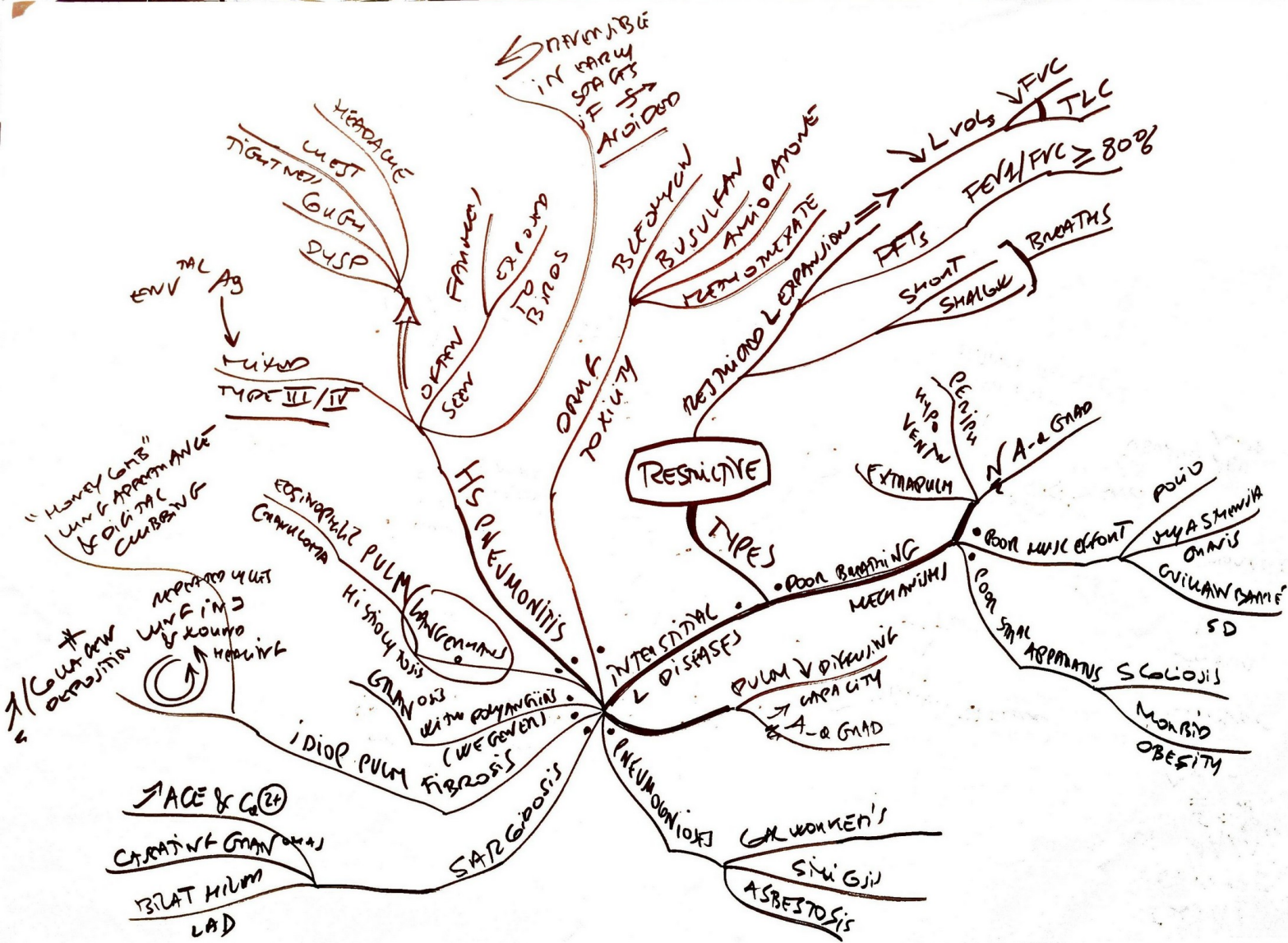

RHINOSINUSITIS

OBSTRUCTED SINUS
DRAINAGE
INTO NASAL
CAVITY

IFM (PAIN
OVER
AFFECTED
AREA)

(TYPY
MAX)



FILLED
WITH FLUID

↓ DRAIN
INTO
MIDDLE
MEATUS
IN ADULTS

ACUTE
MCC

VIRAL URI

SUPERIMPOSED
IFC MAY

H. catarrhalis
H. influenzae
S. pneumoniae

MCC



