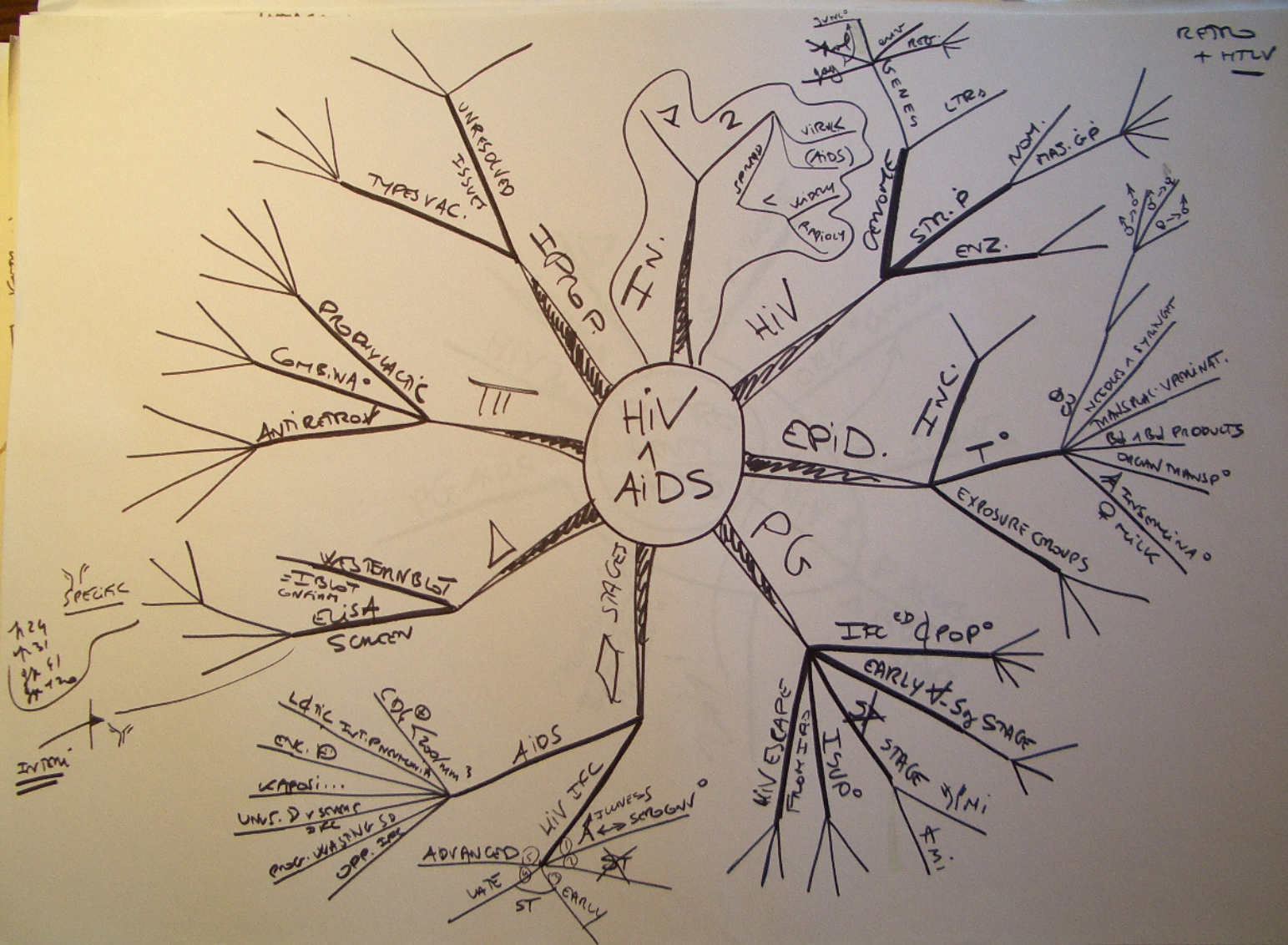
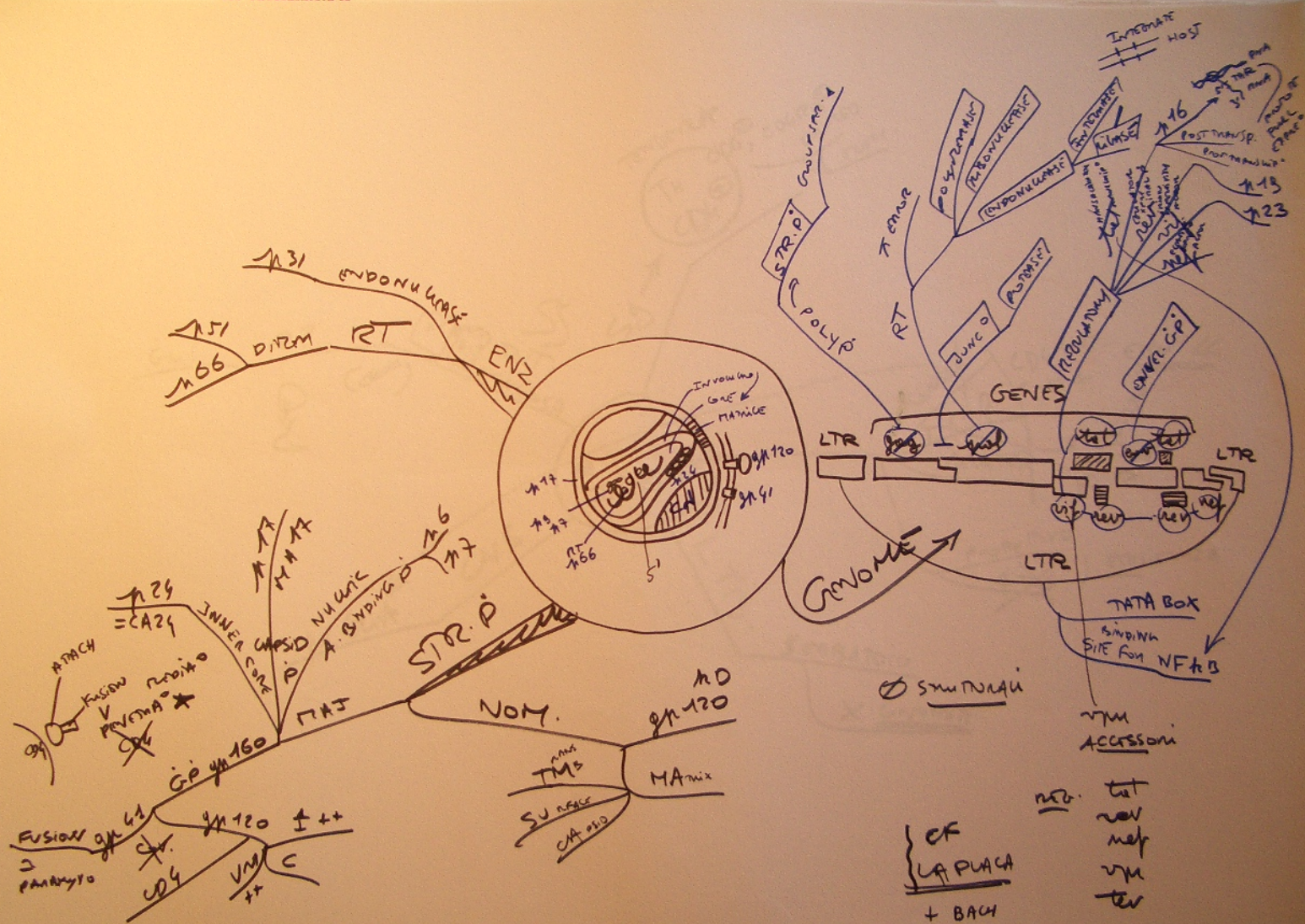
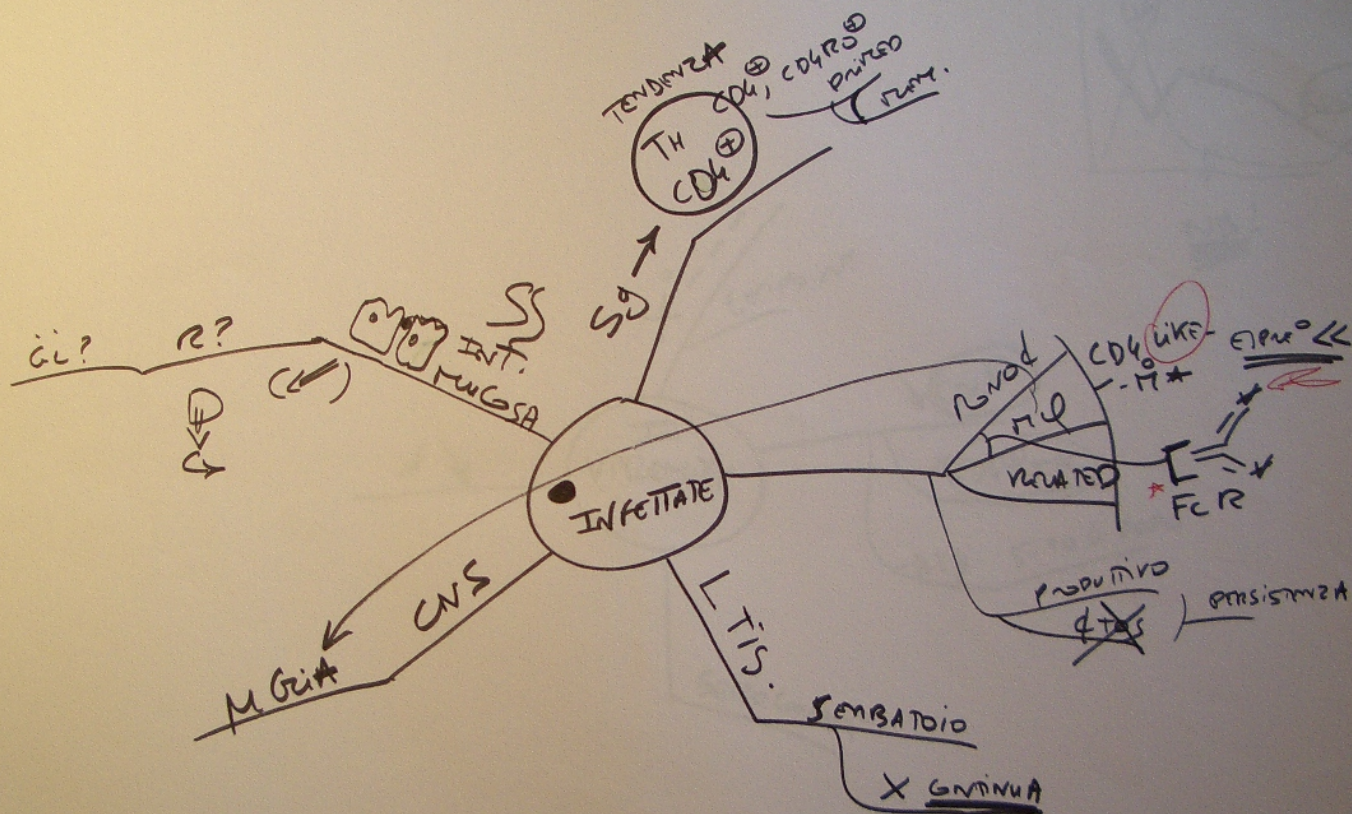




HISTOGRAM

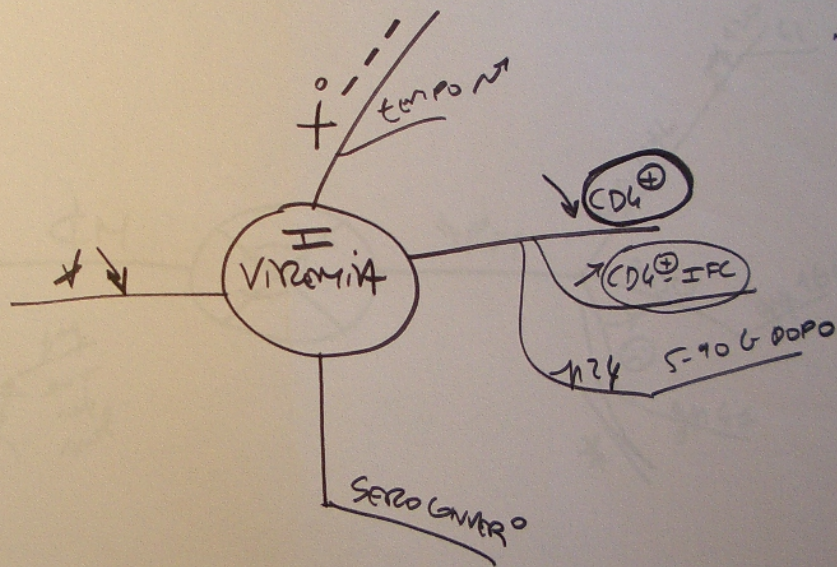

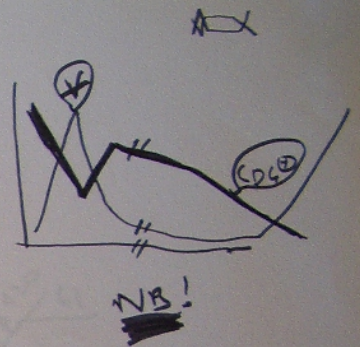

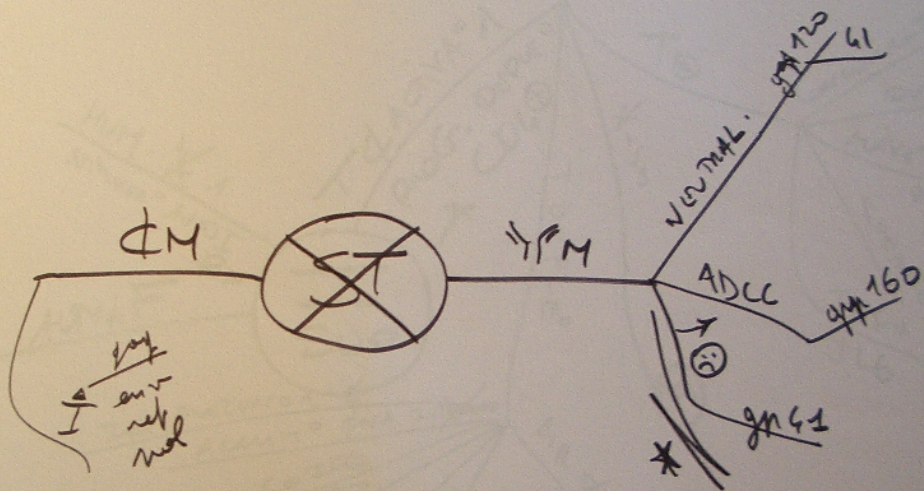

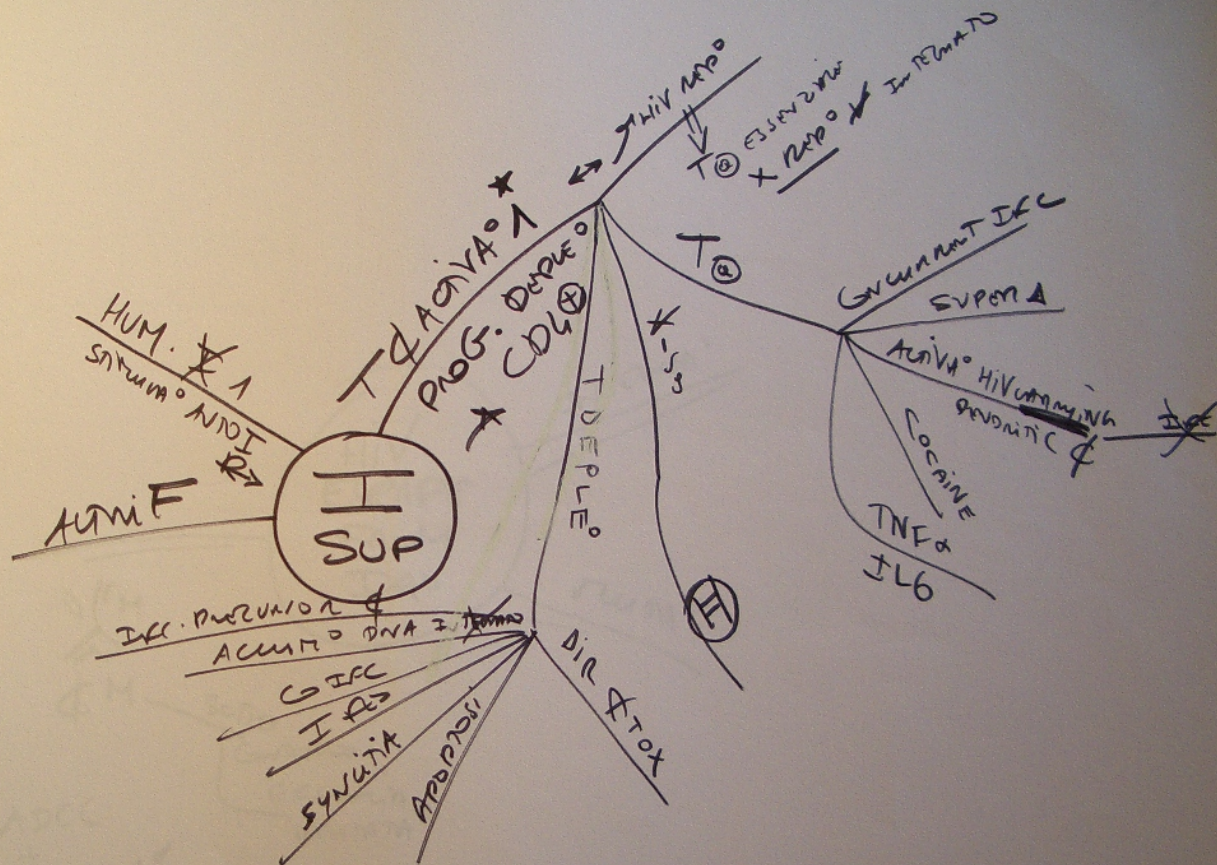

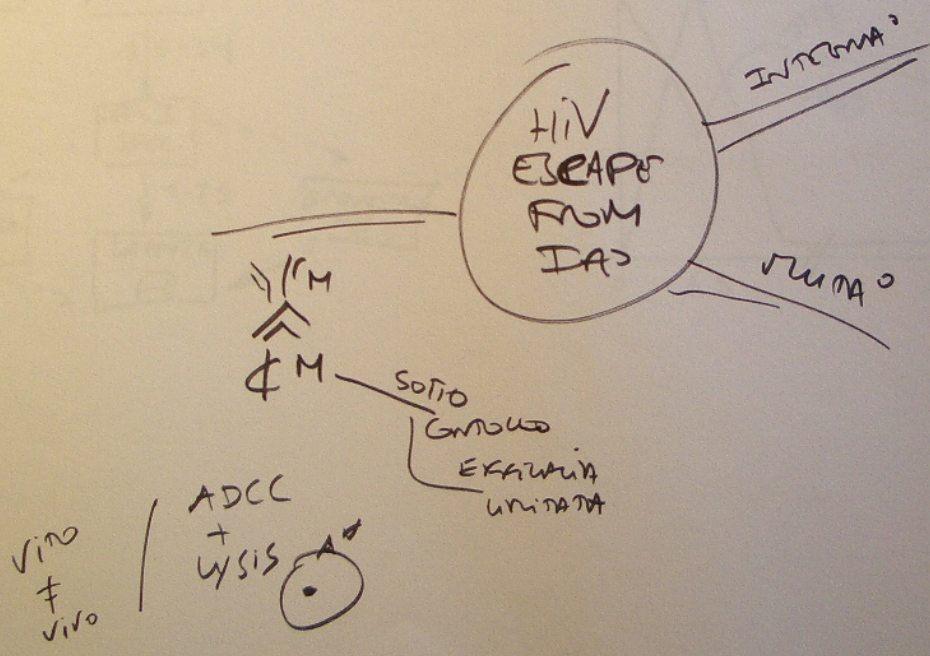

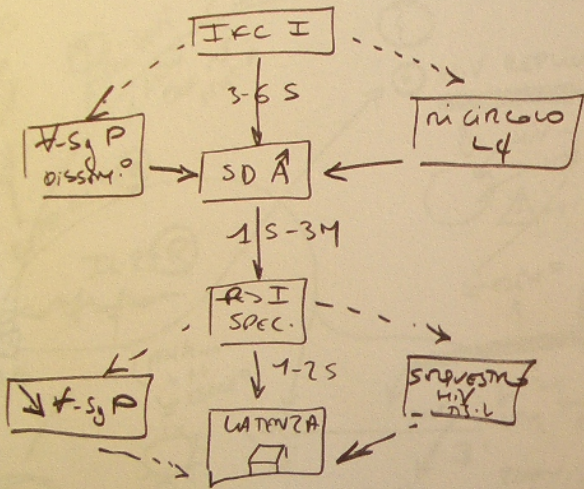

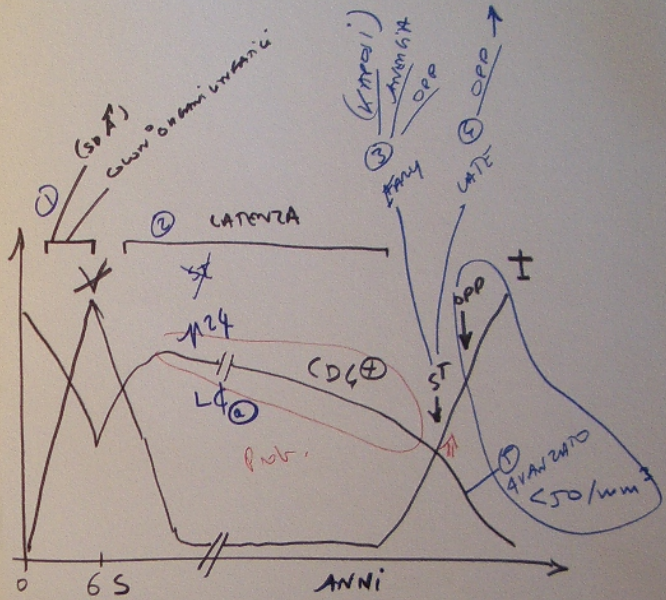

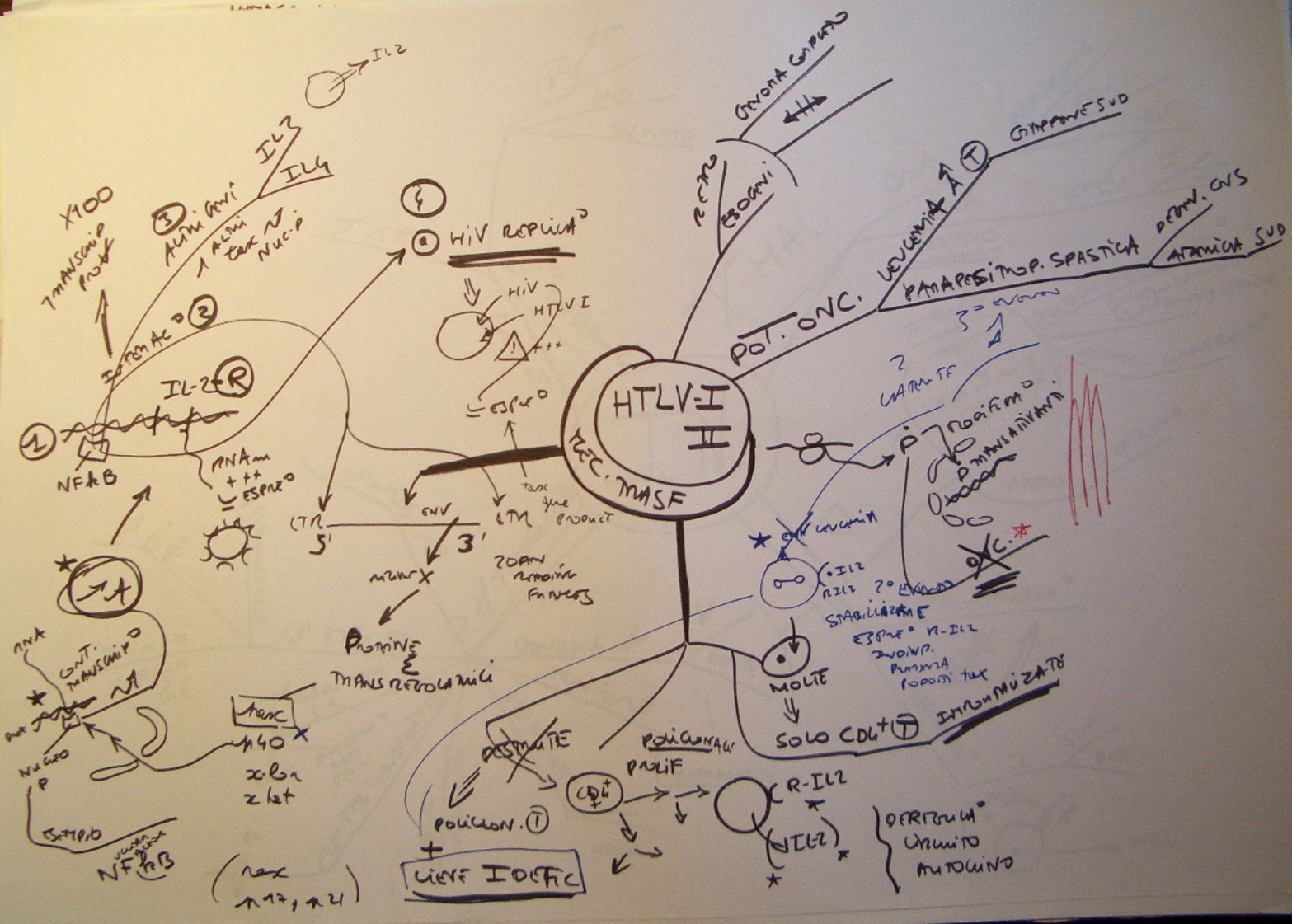

Remission:

Zidovudine
AZT

AIDS
dementia
PR

RETRO

PARADOXES!
IMMUNE
SPASTICA

HTLV-1

EPID.

PG

* Tdlevart

OSP

CN

ST

PHEN

PR
LIT
RET. 17

LA NT
20-30 Anni
95% remission

HIV-1



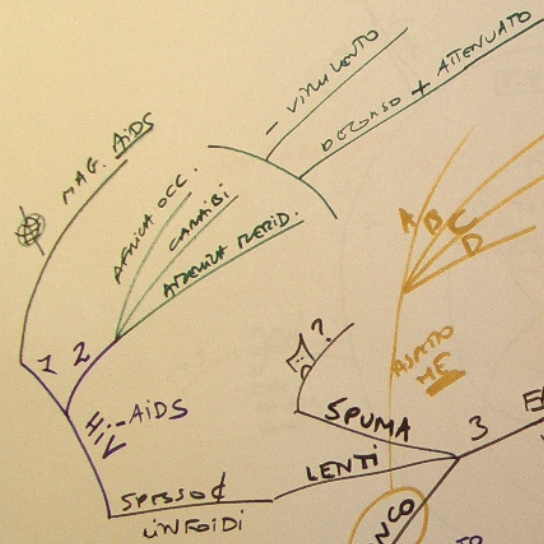

RETRO

PATOGENI

FAM

VIRUSAE

NOVI

CRIVI

REGULAMIA

ACCESSORIE



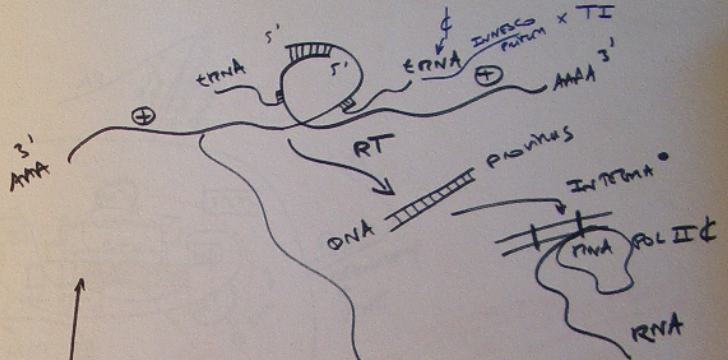

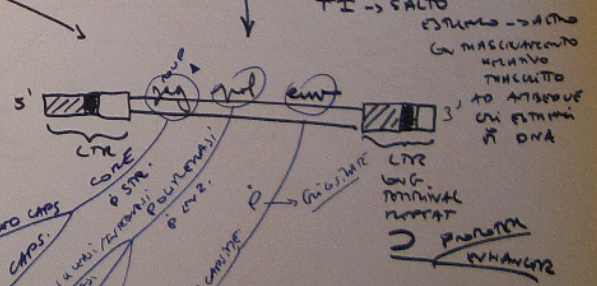

TI - "SALTO"

ESTRUCO -> ACHO

MASSUARETO

TRASCUTTO

TO ANTIGUO

UN ESTIMIA

DI DNA

HIV-1

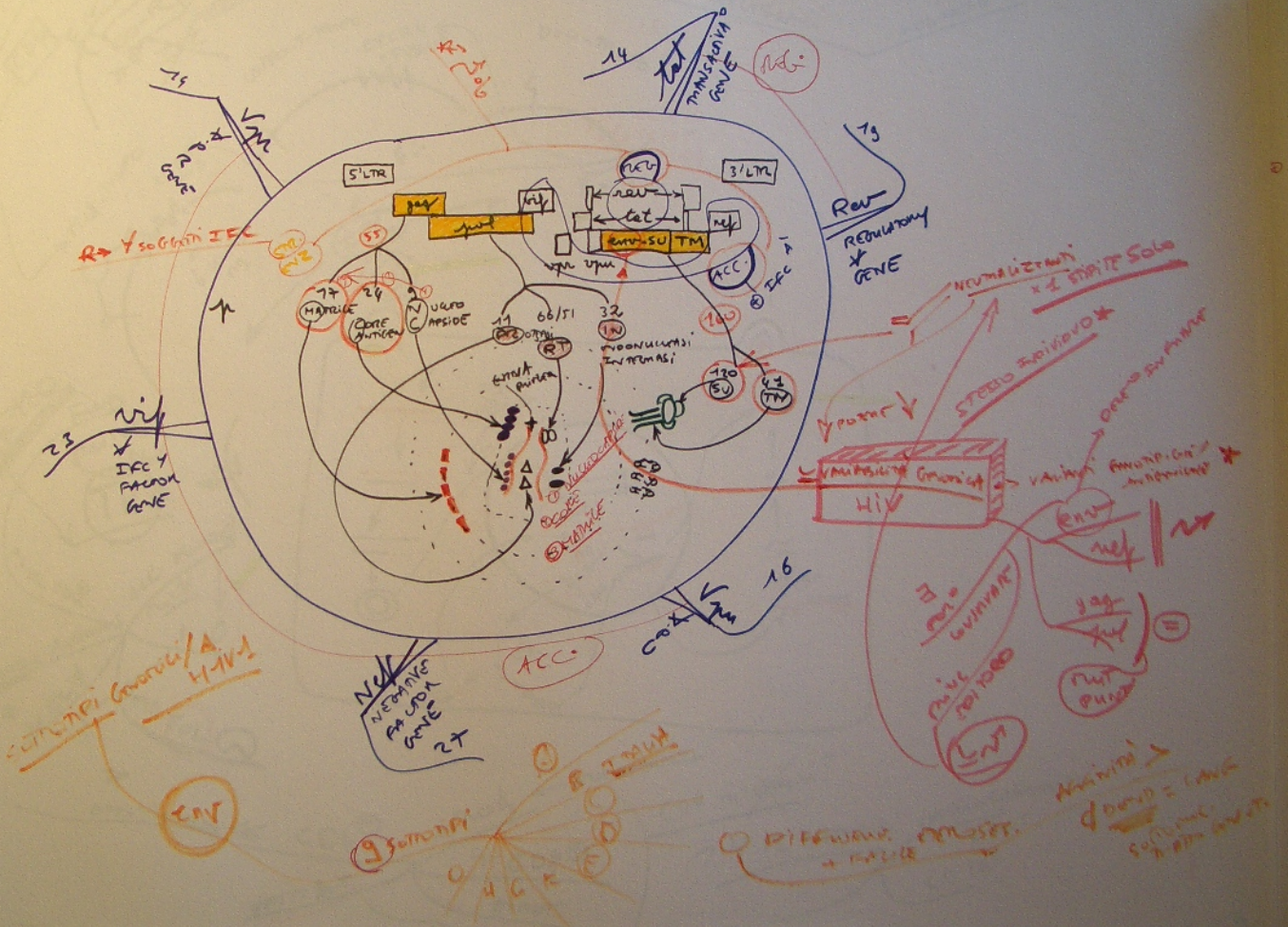

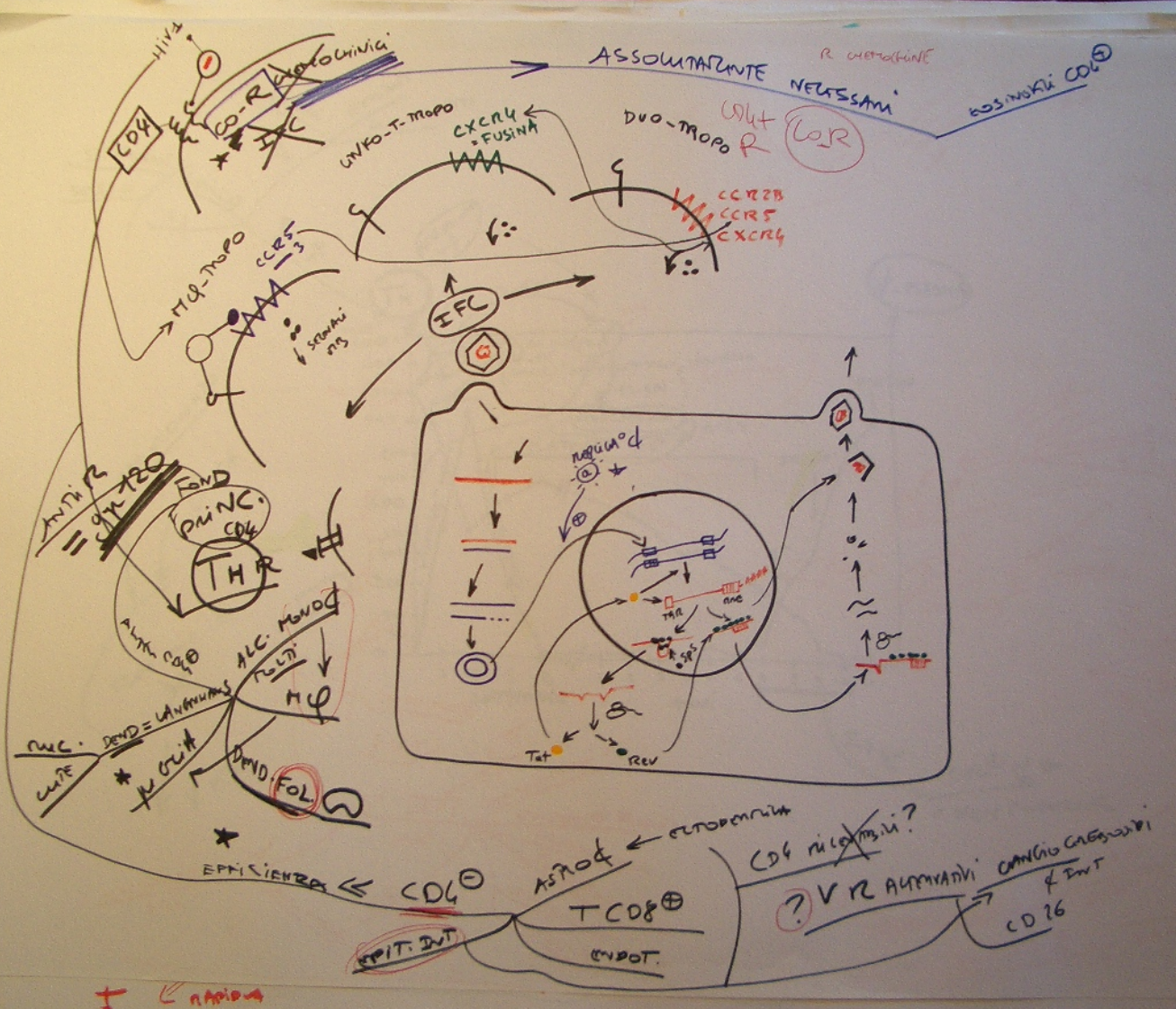

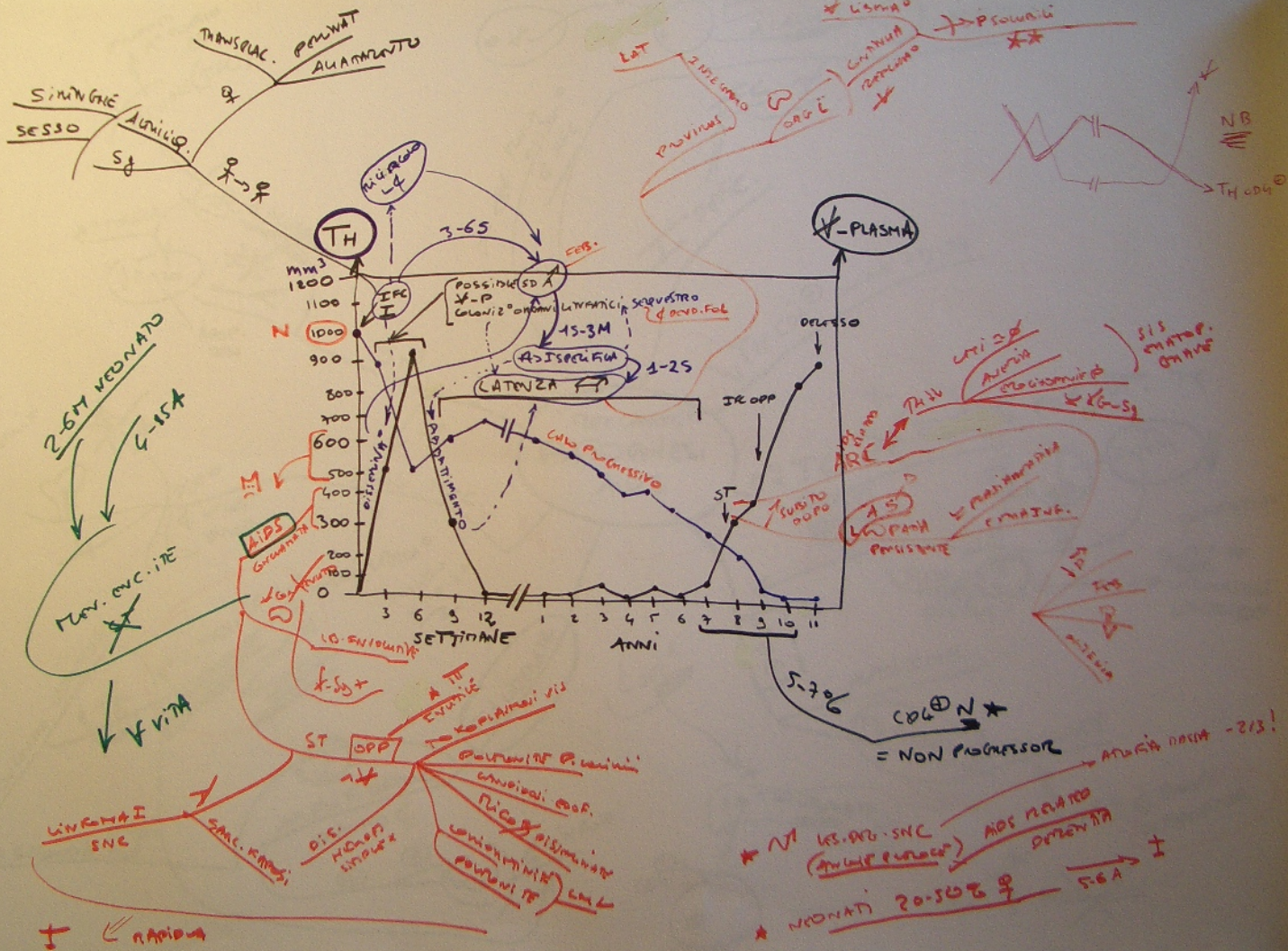

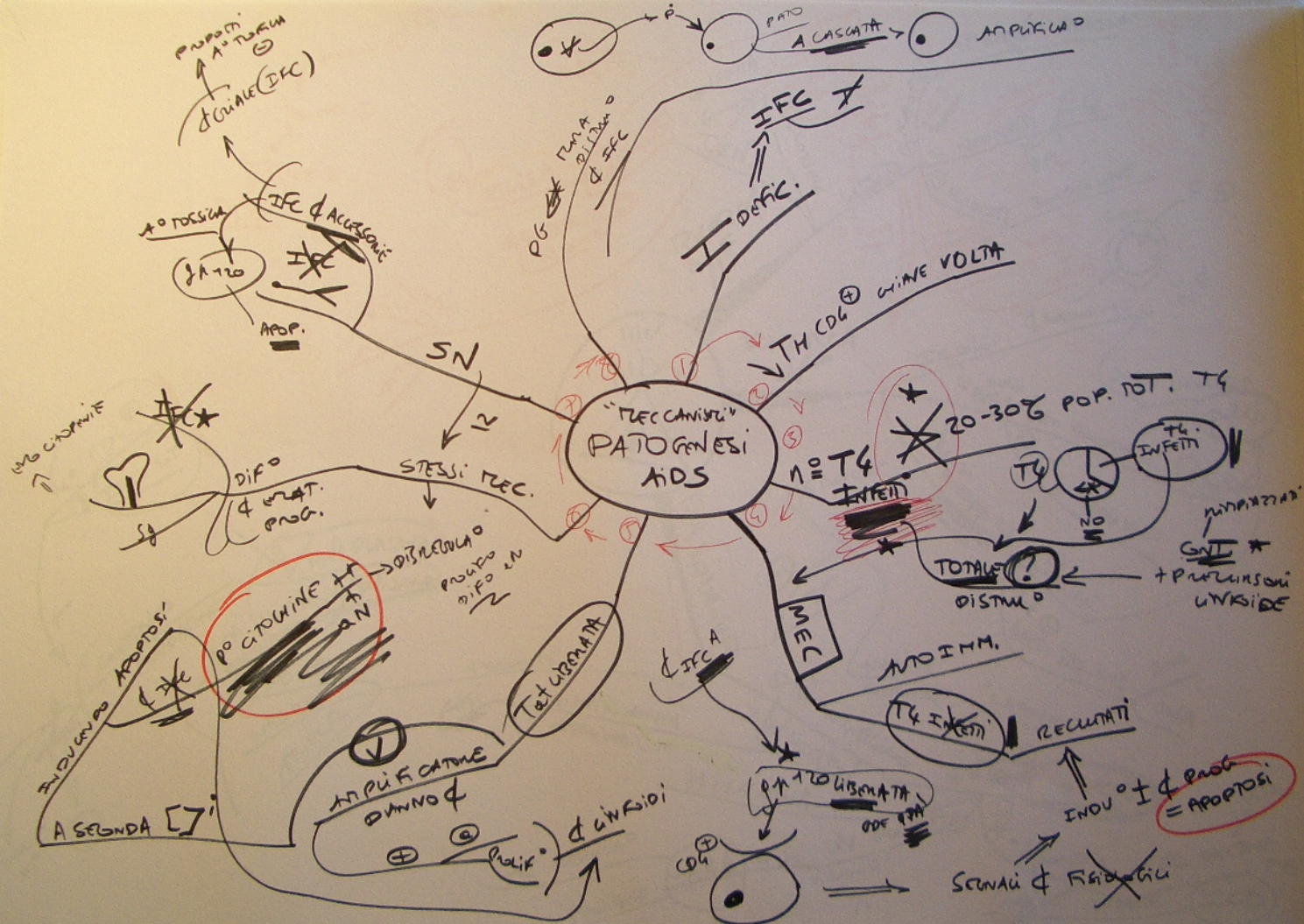

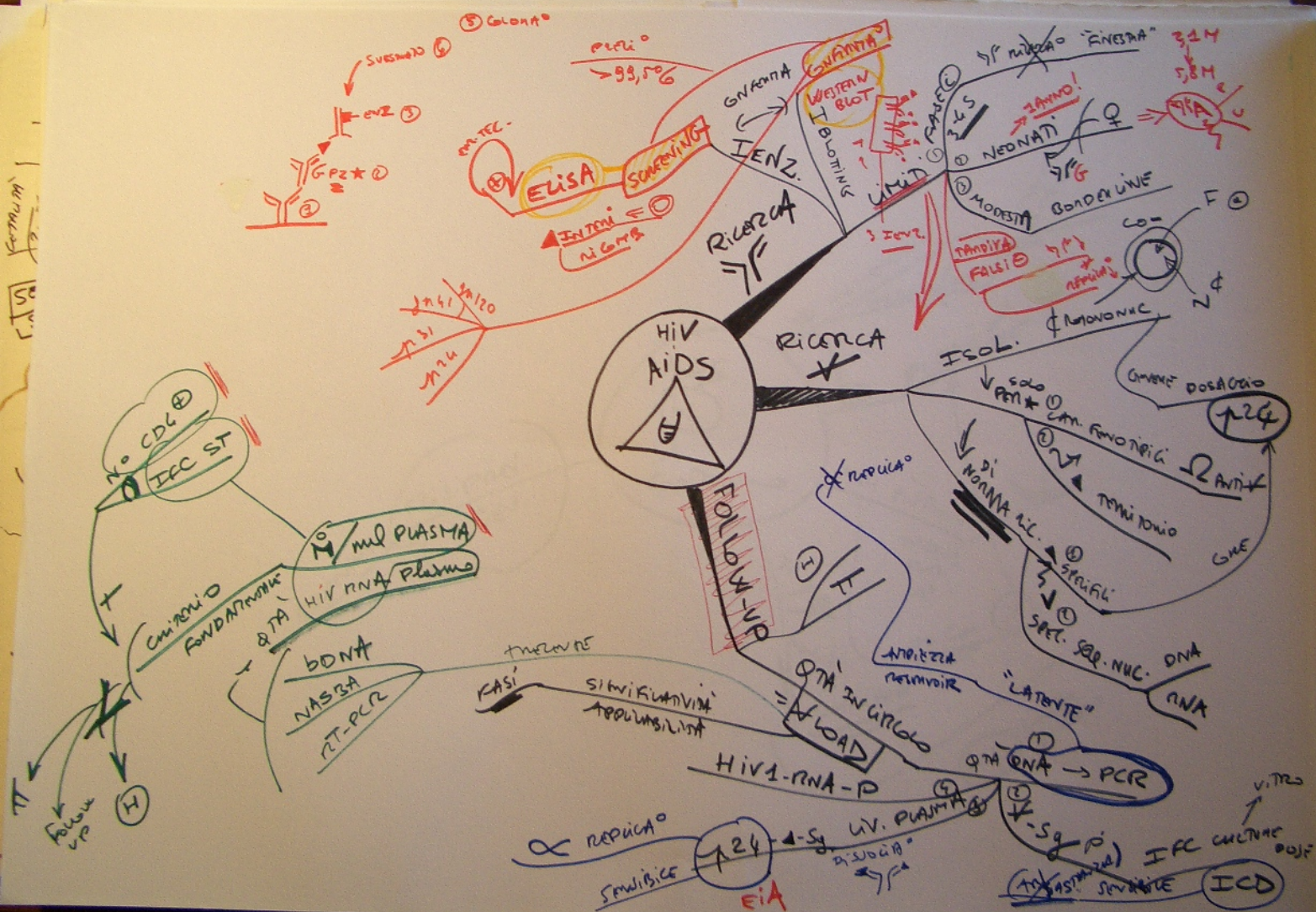

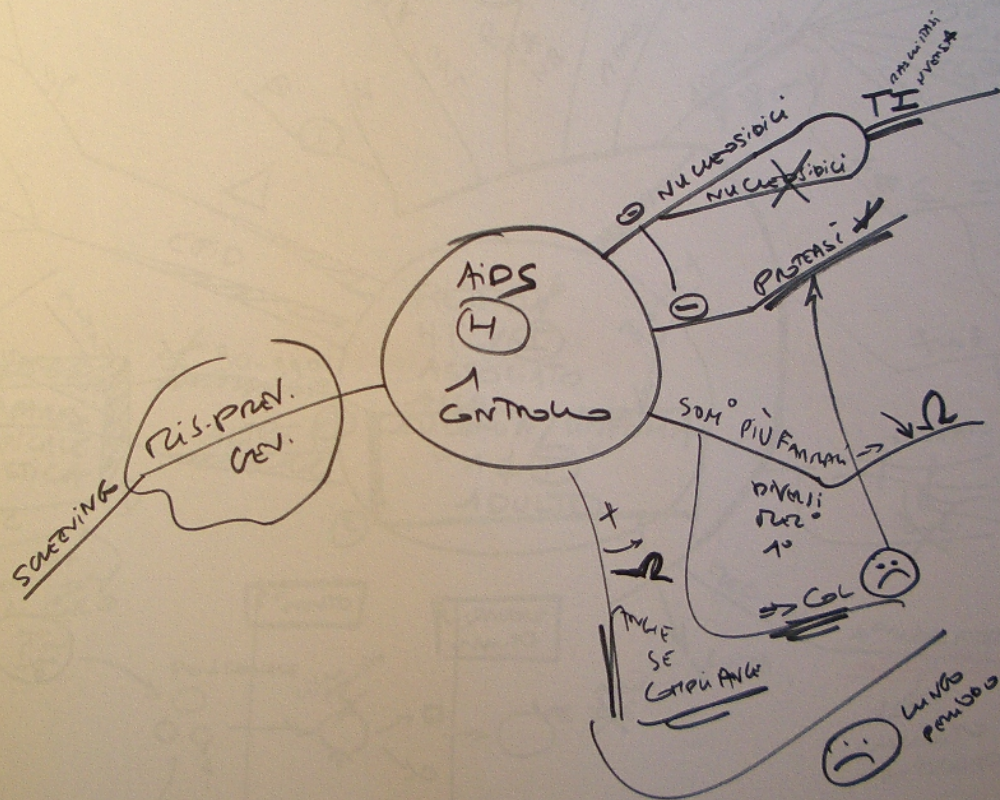

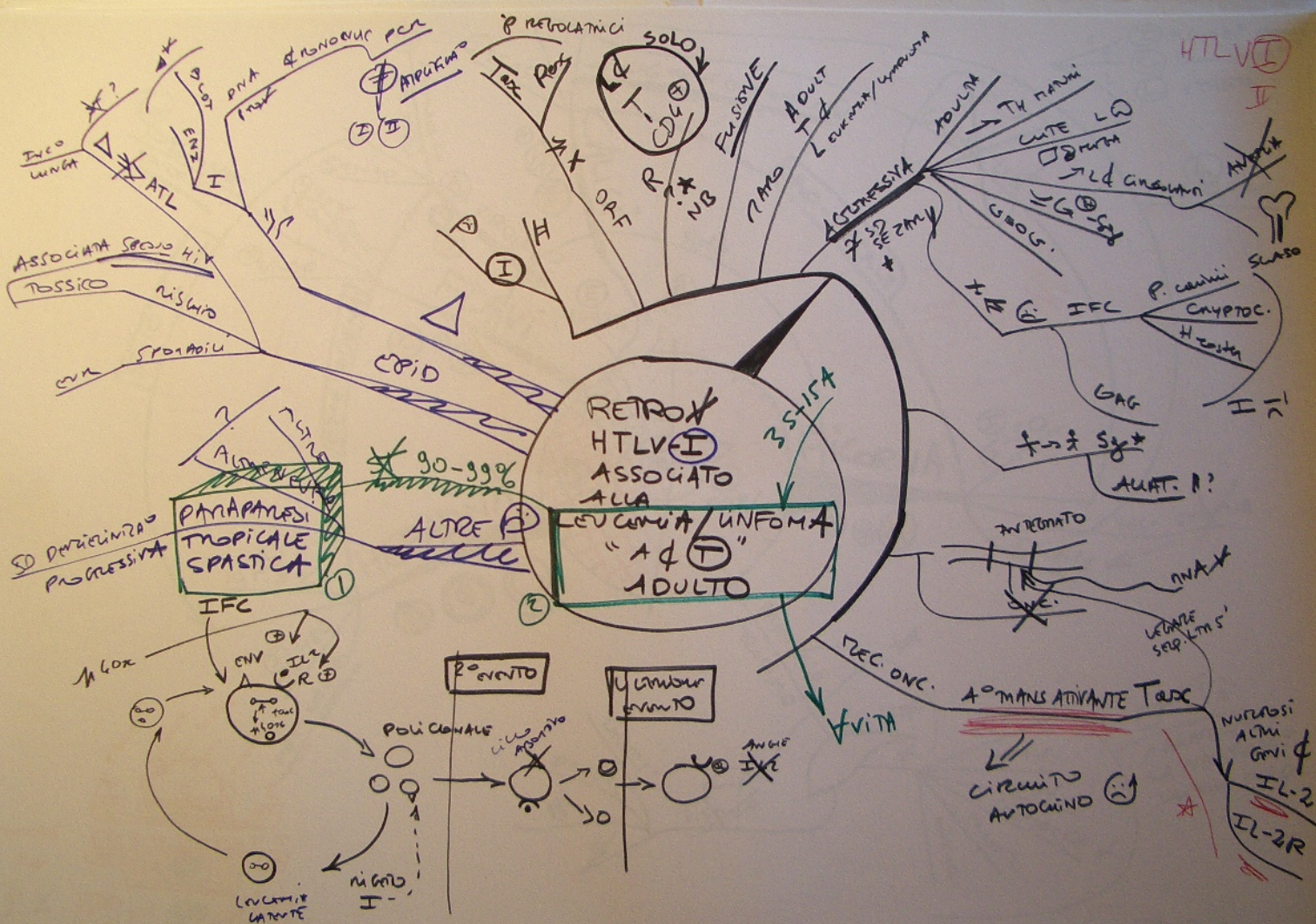

- env
yr 160









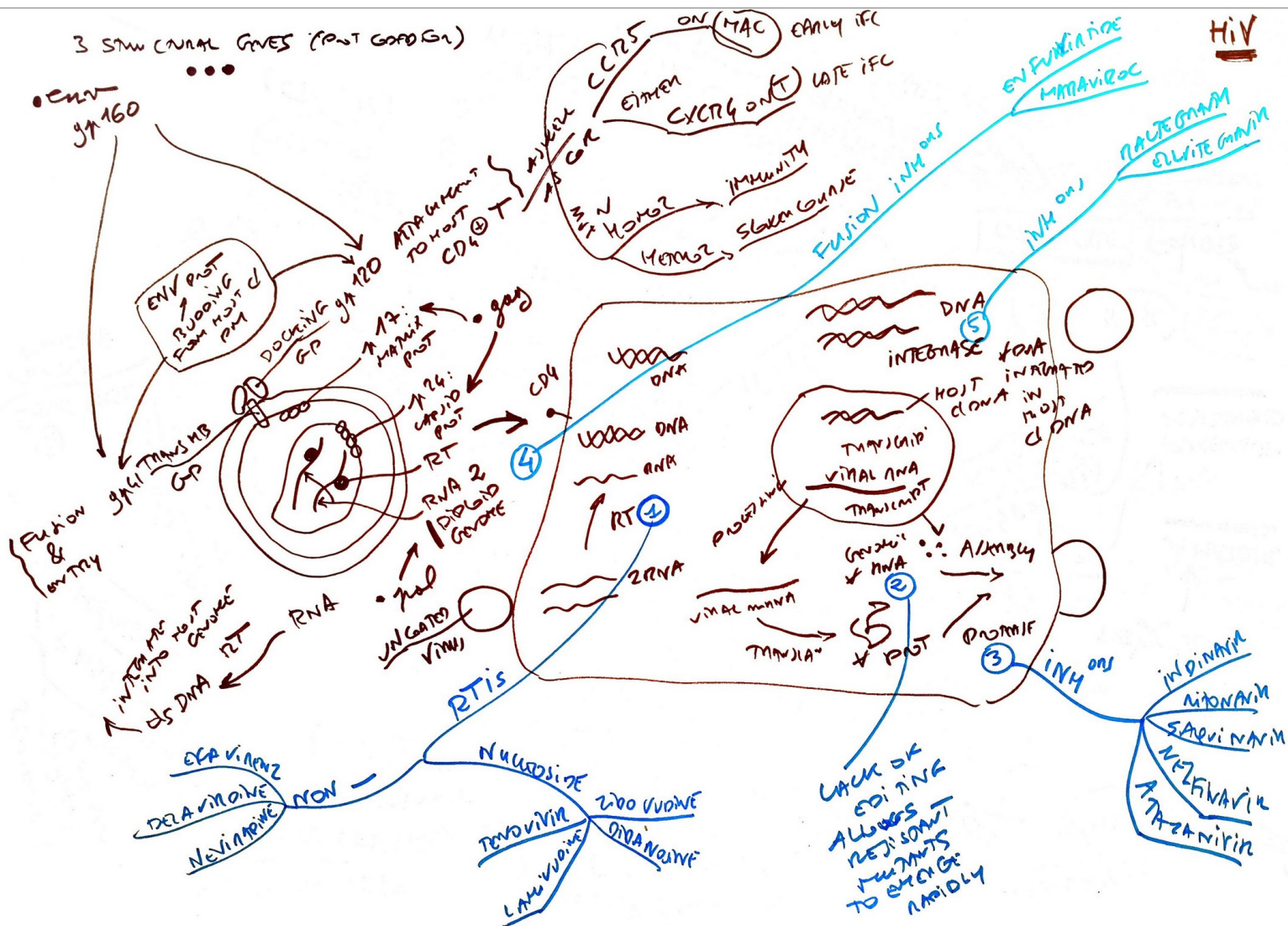

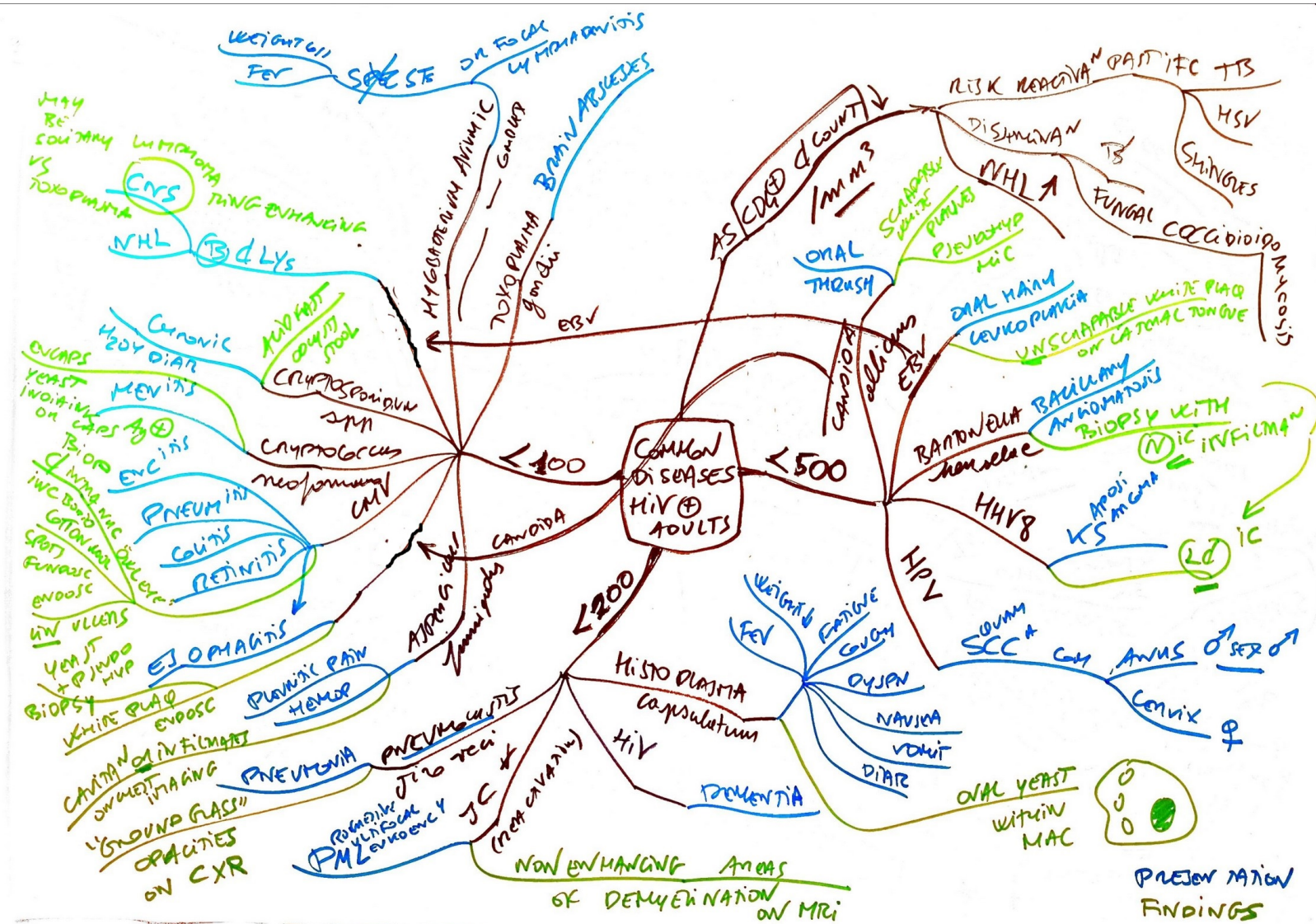

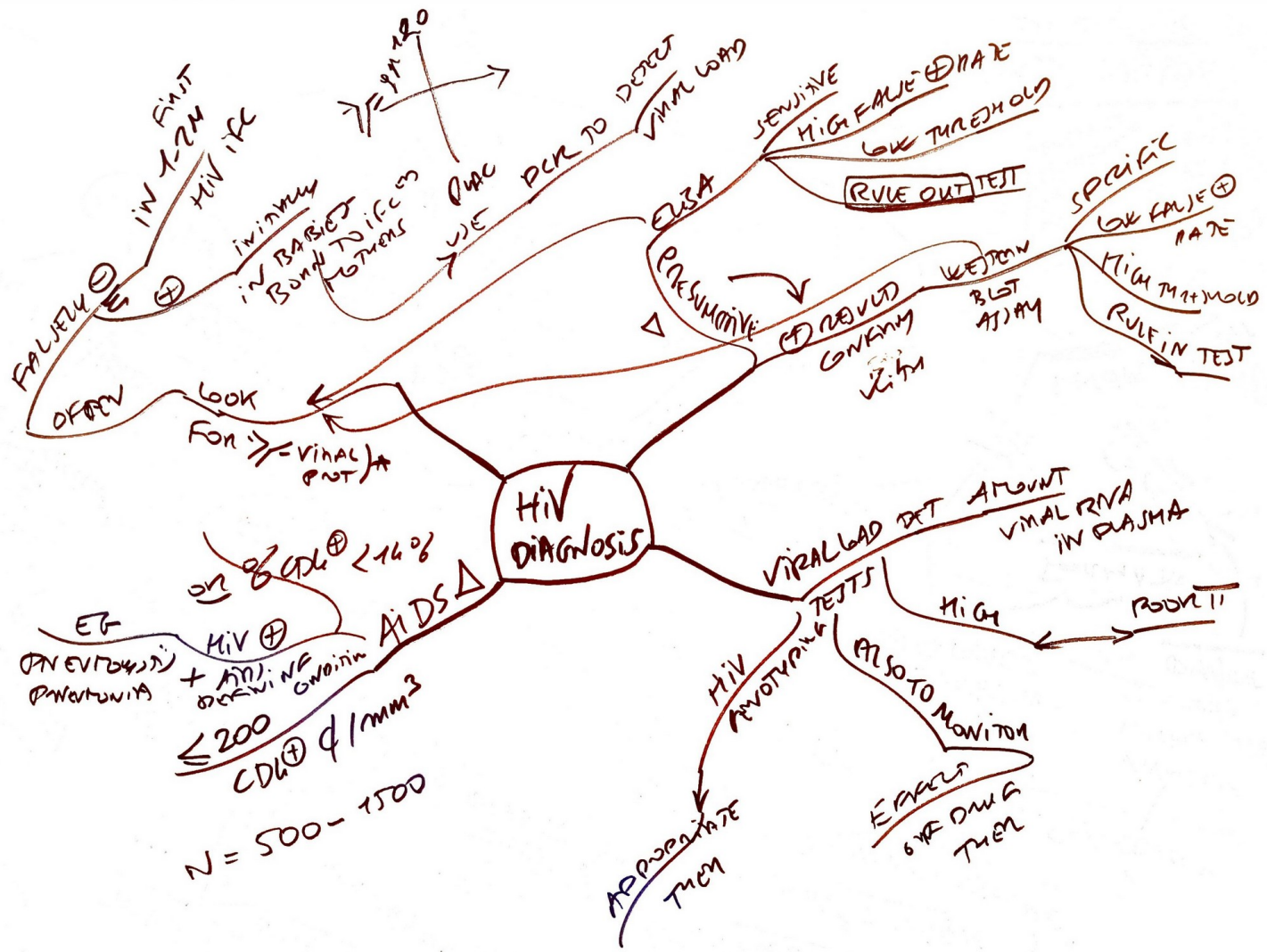

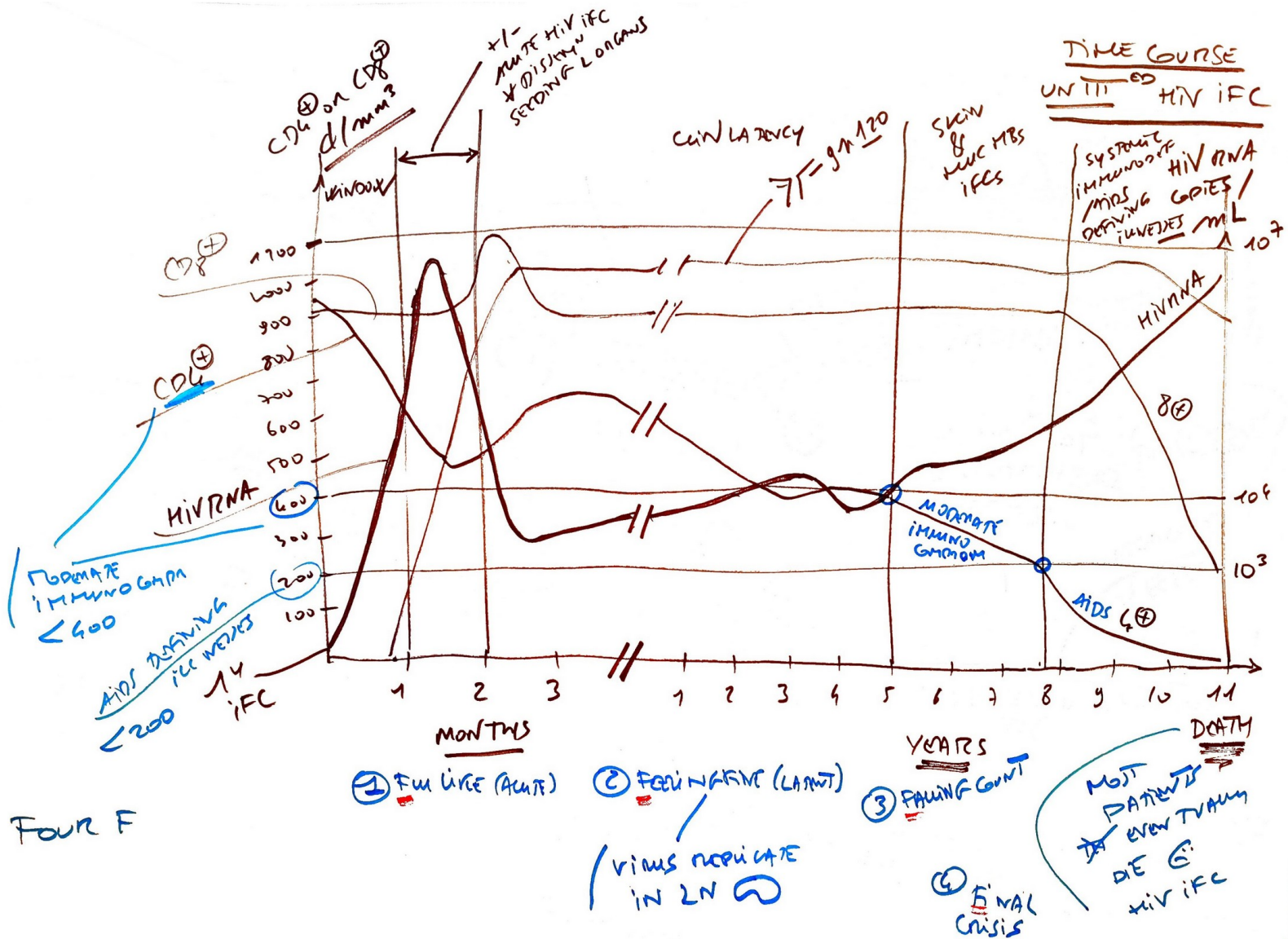

Four F