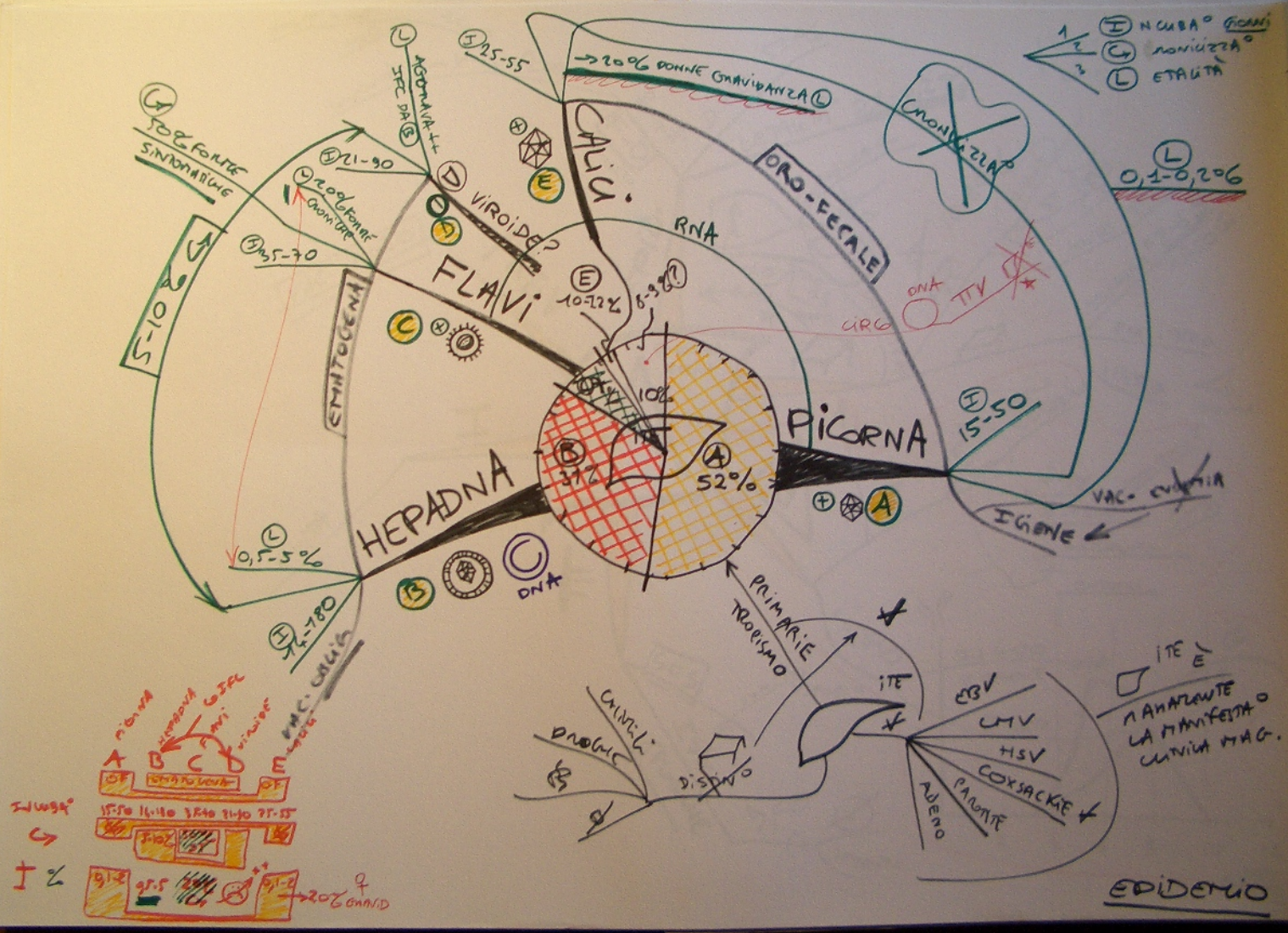
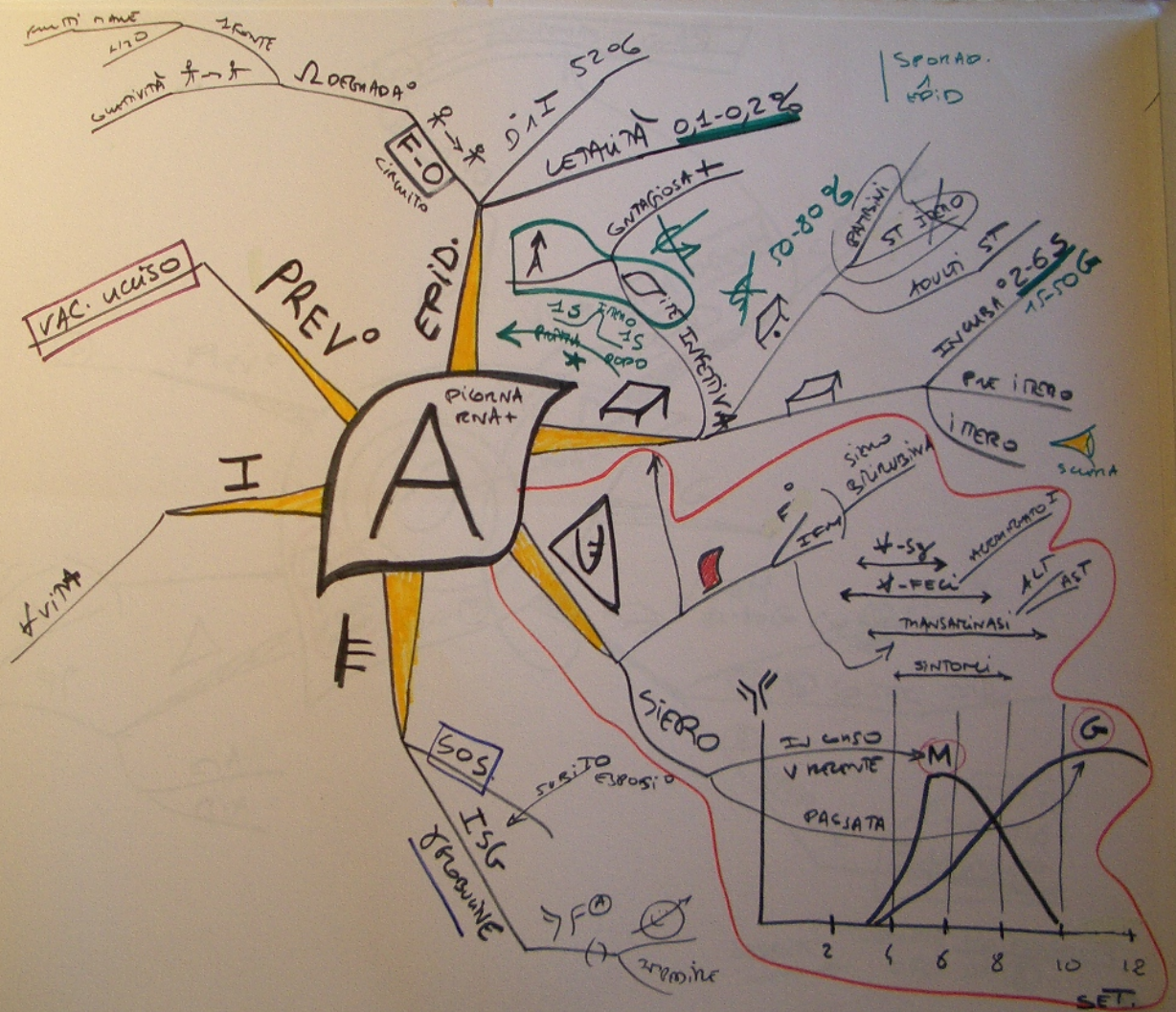
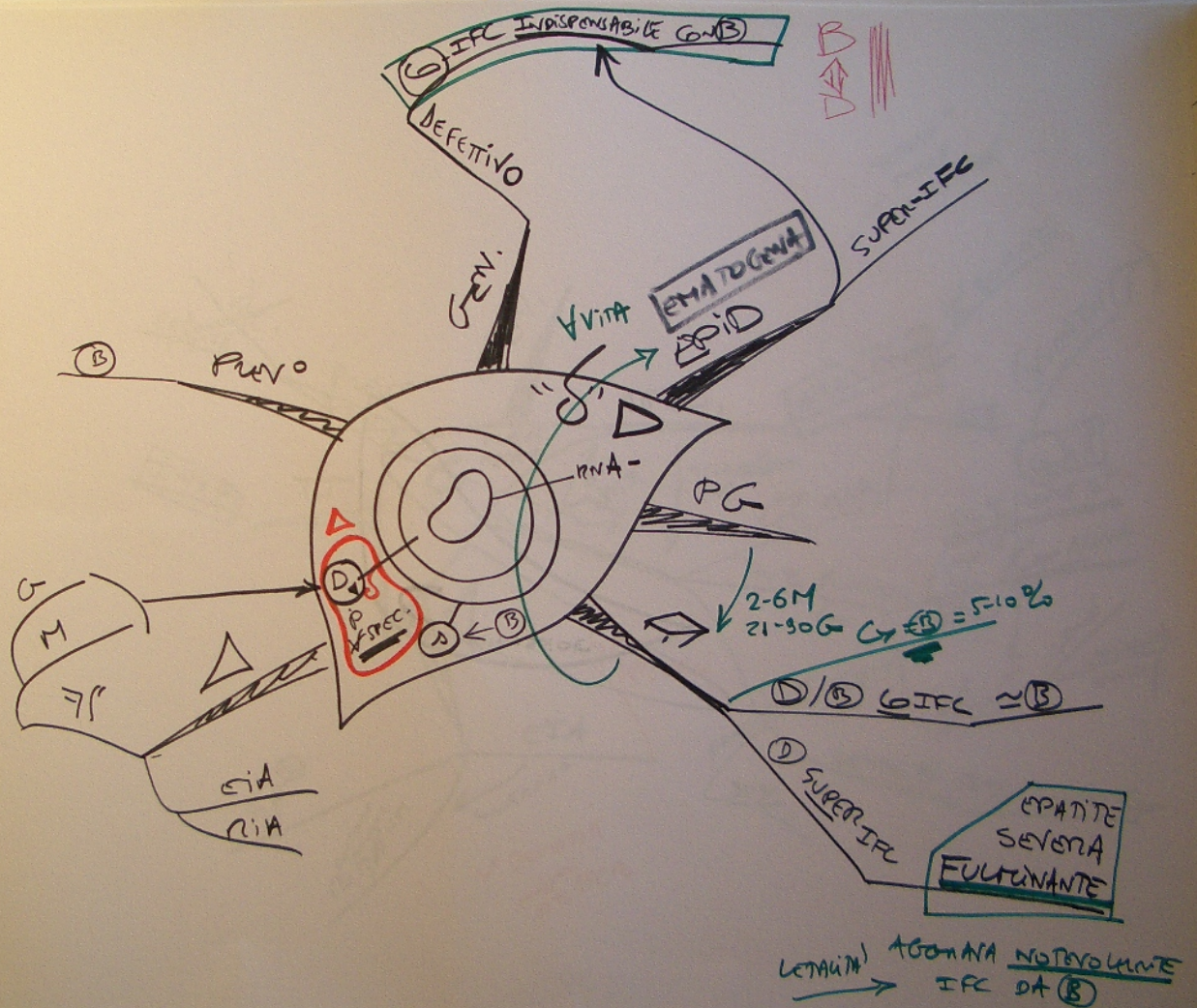
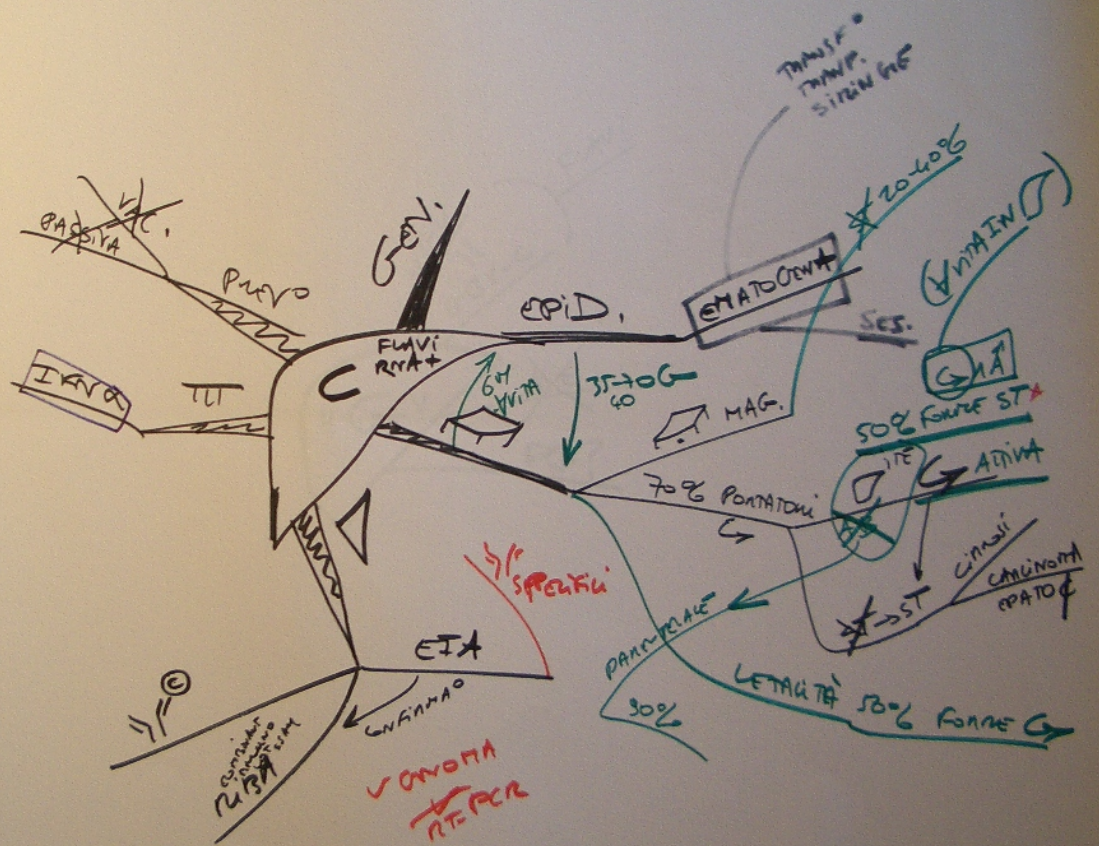
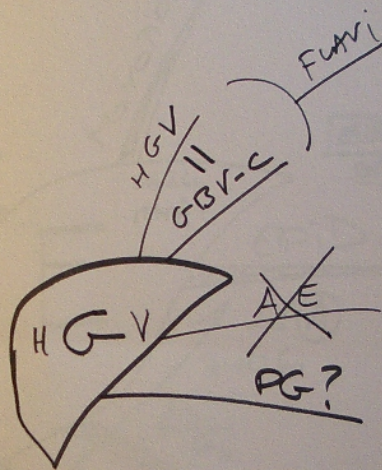


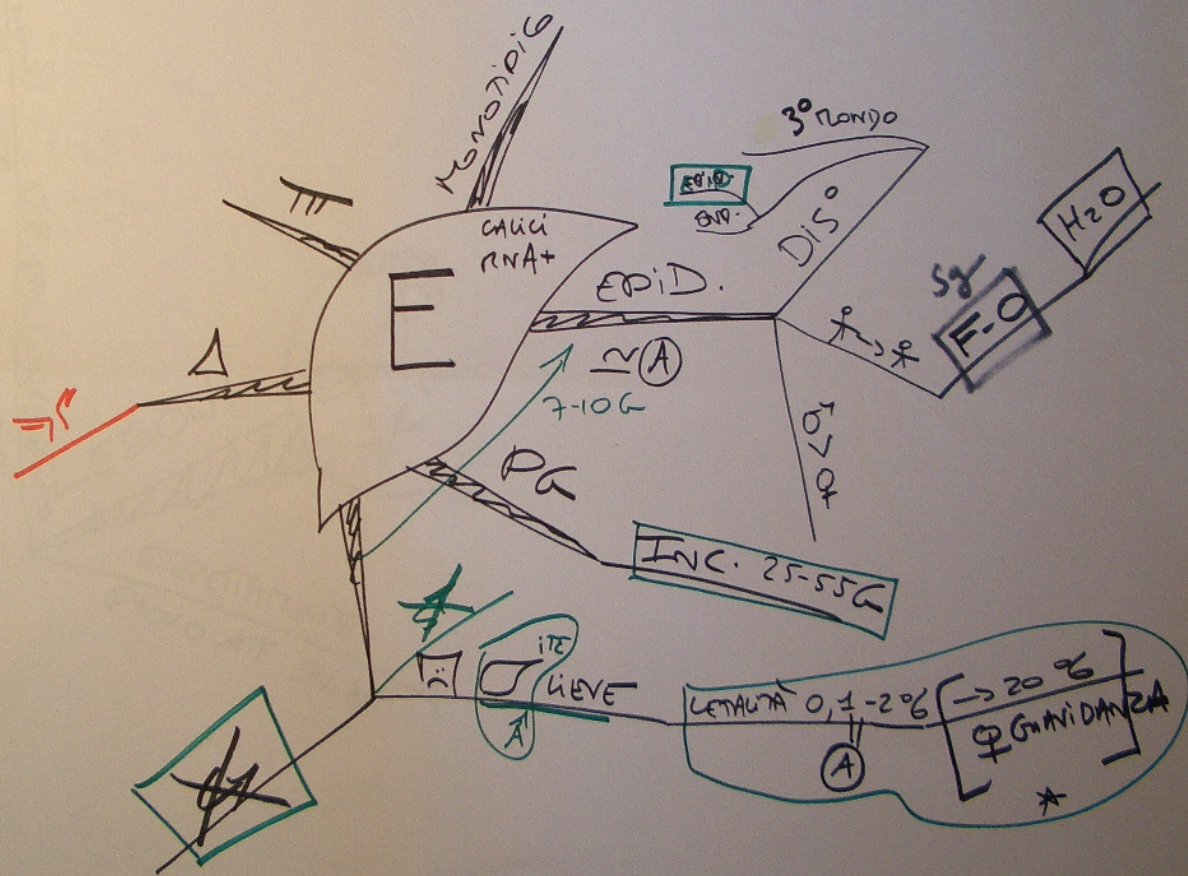


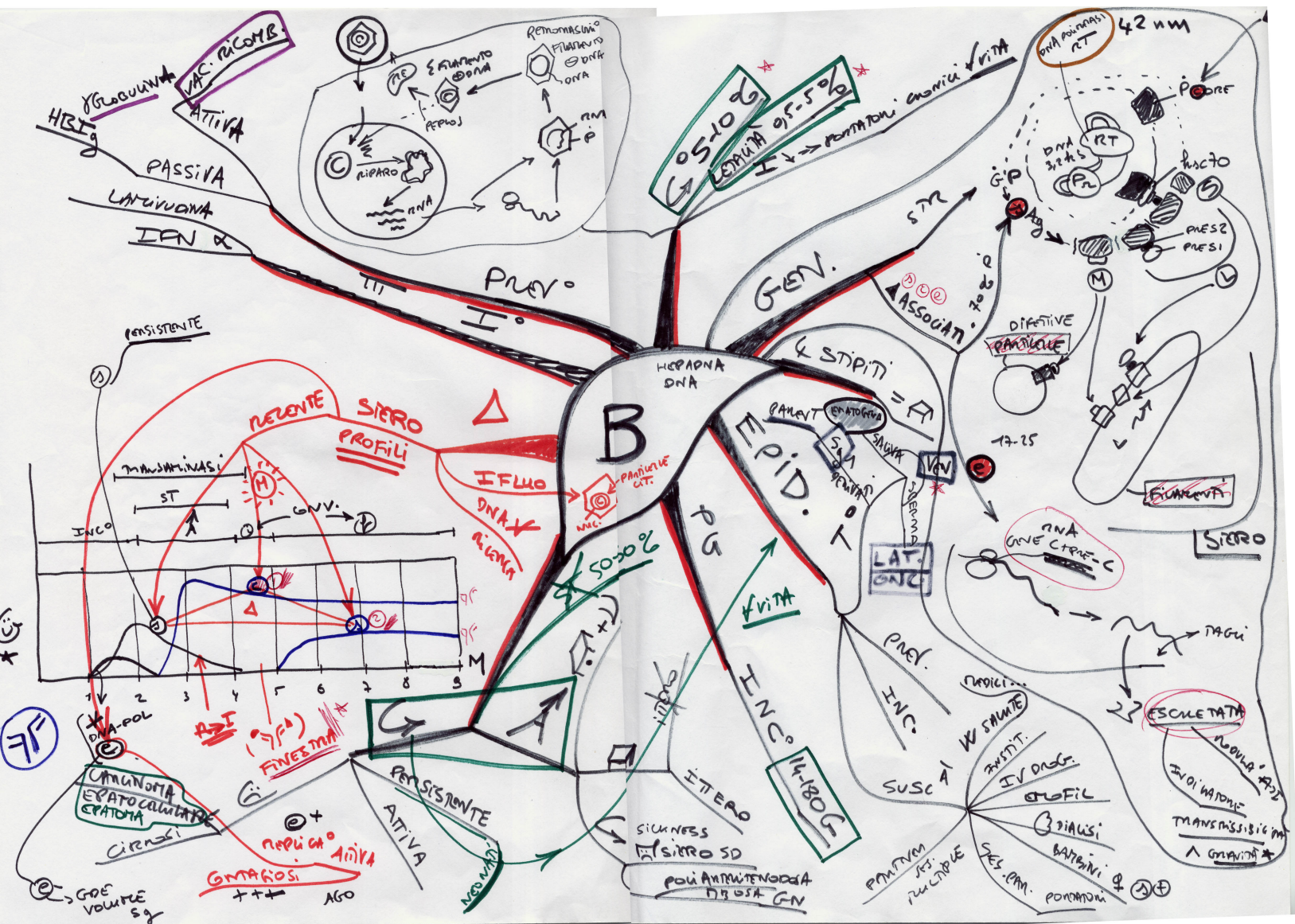






- HEPATO CY SURFING
- TUNOD IN FILM ~
- GUNGE MAN BODIES

- GRANULAR EOSINOPHILIC "GROUND GLASS" APPEARANCE
- TYPICAL MODERATE DAM





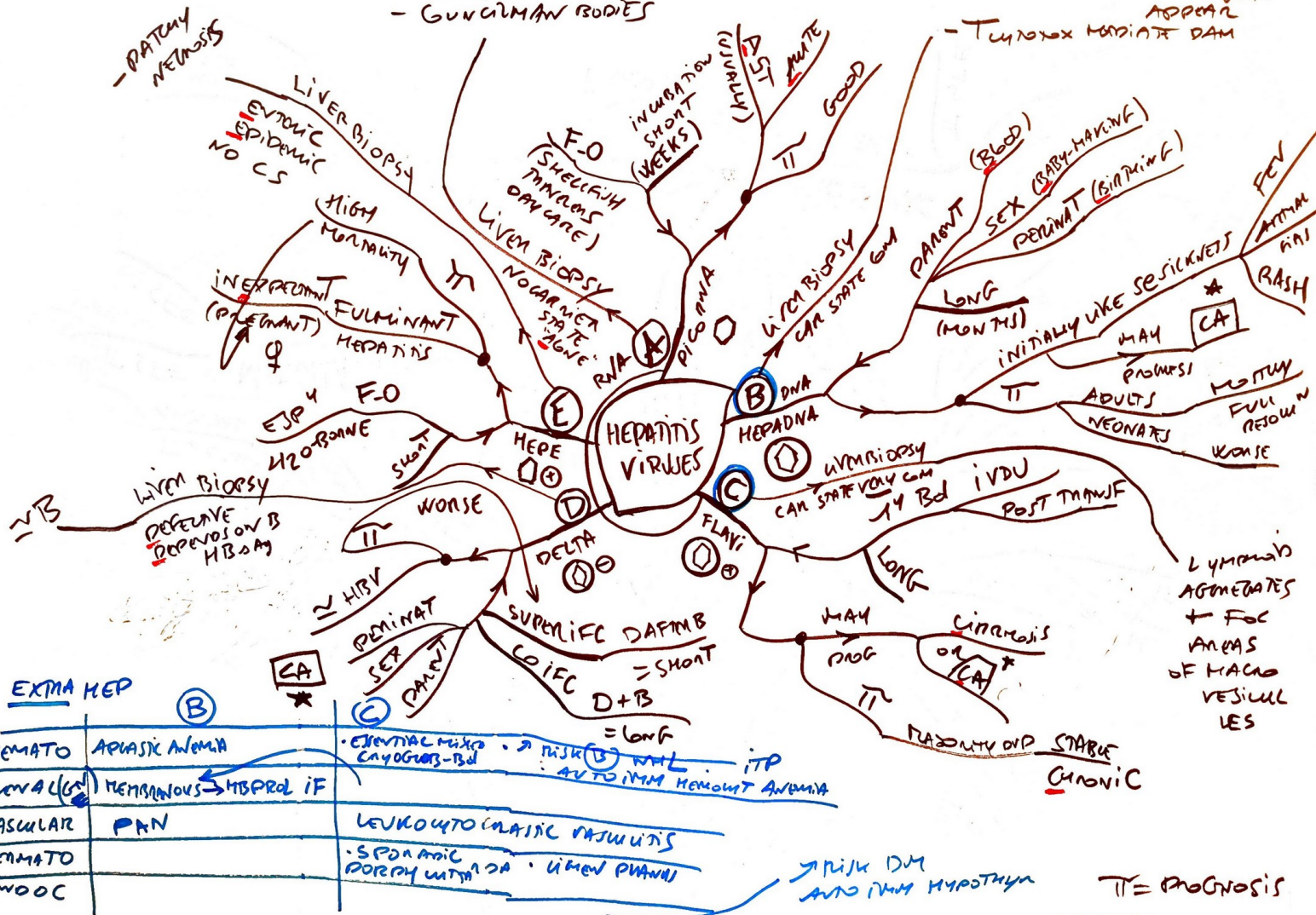

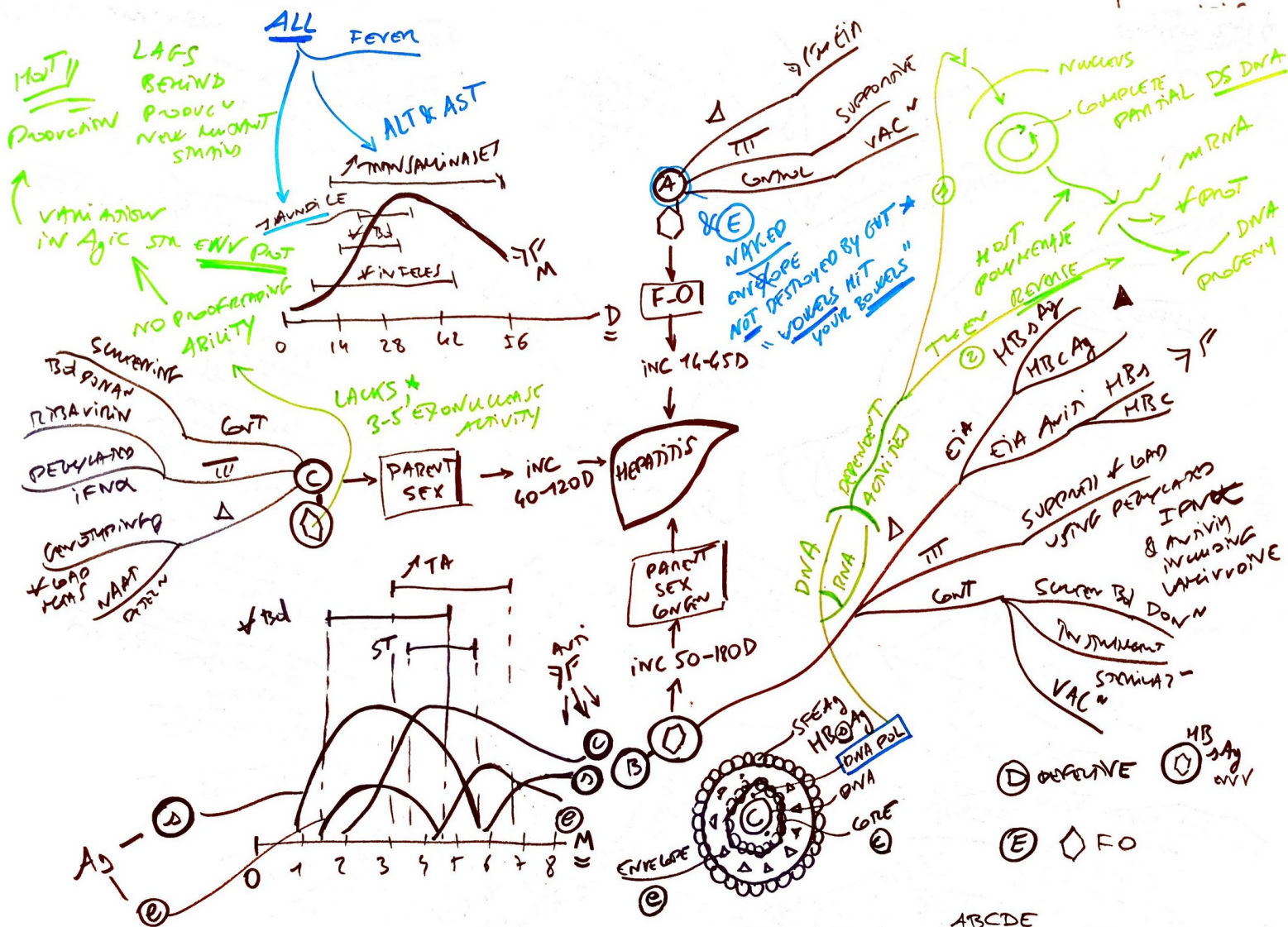

ABCDE

HEPATITIS serologic markers



	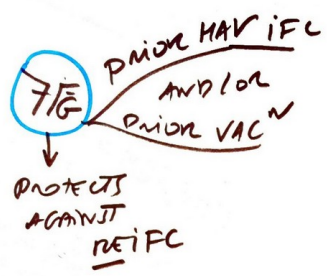 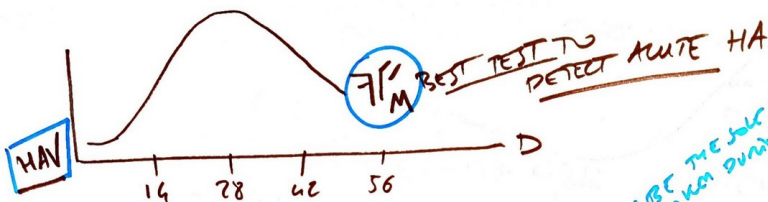 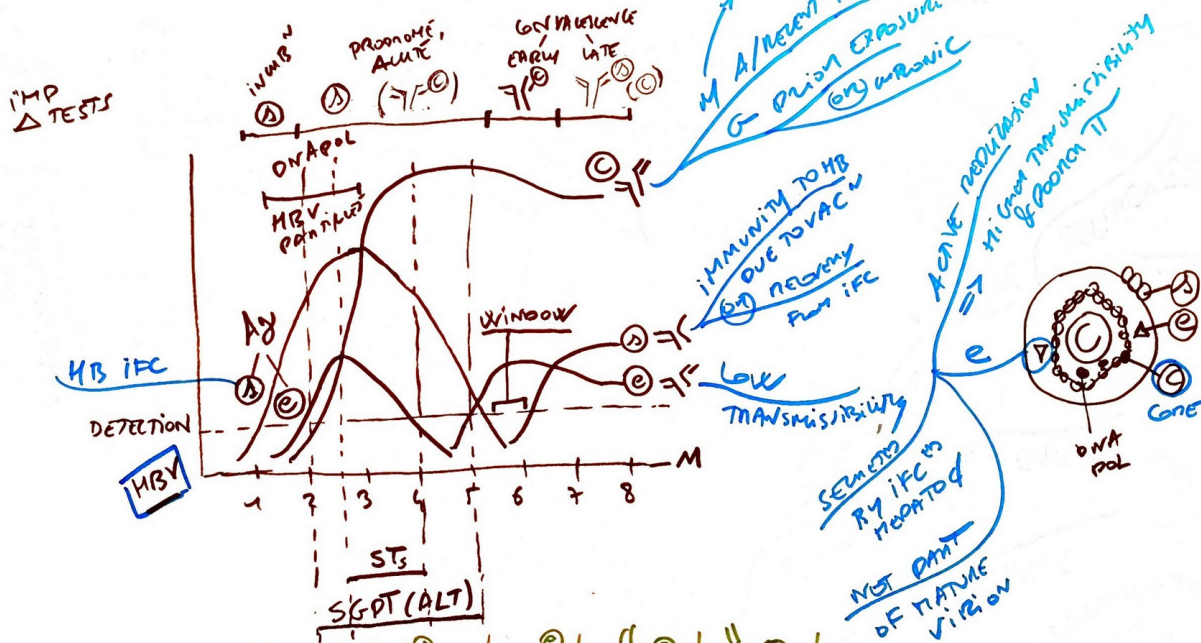 ①	②	③	④	⑤
ACUTE WINDOW	X		X		M
CHRONIC HIGH IFC	X		X	X	M
LOW	X			X	F
RECOVERY		X		X	F
INTERMITTENT		X			

SUNKER
ENVOLPE
CORE