③ SUTURES & FONTANELLES FOETAL SKULL



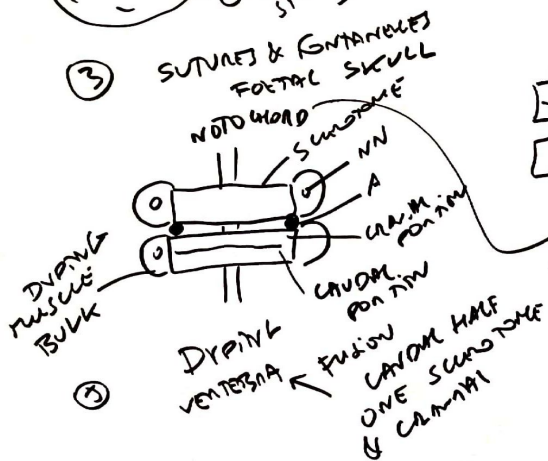

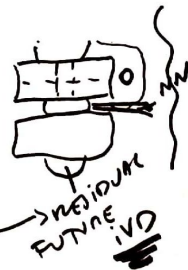

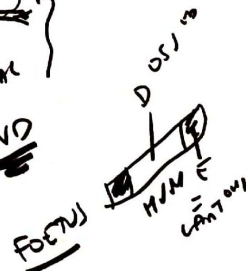

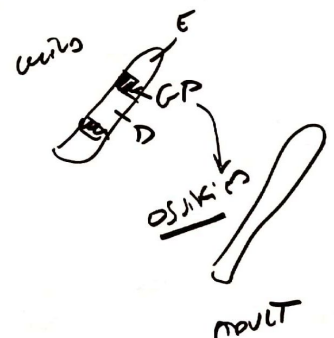

⑥ OSSIFICATION OF BONE WITH AGE



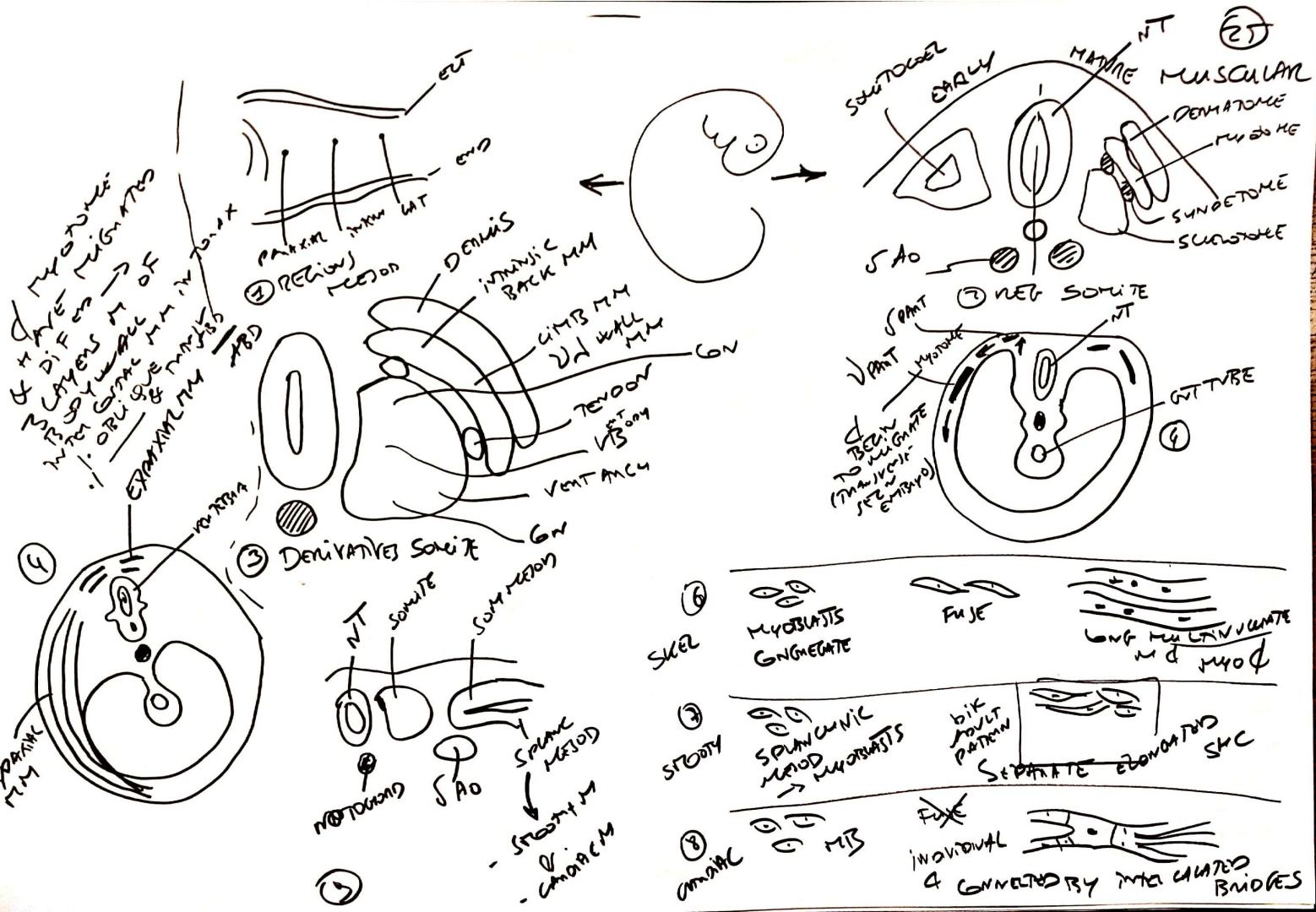

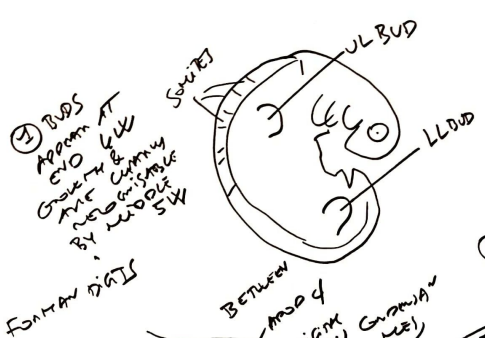

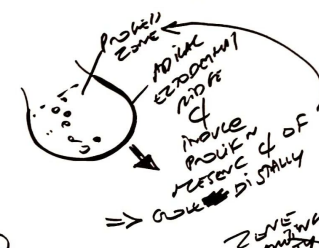

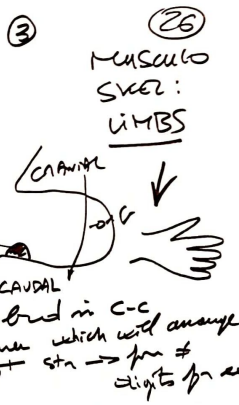

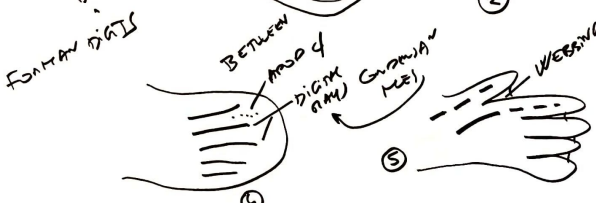

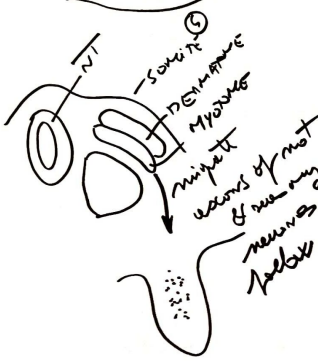

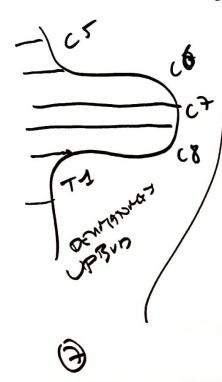

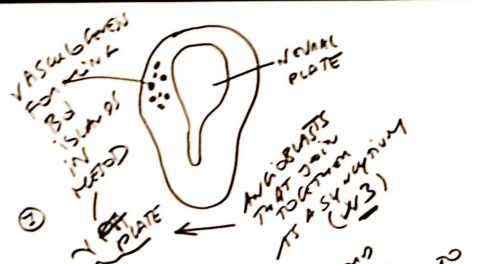

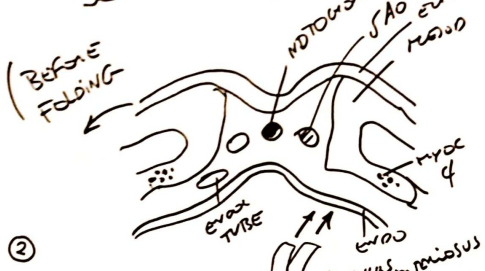

④ EARLY 22D



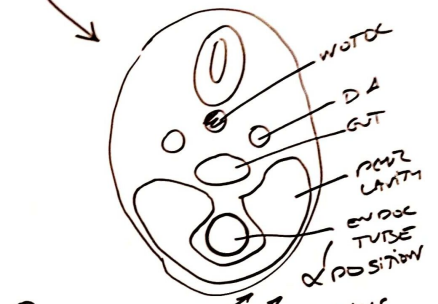

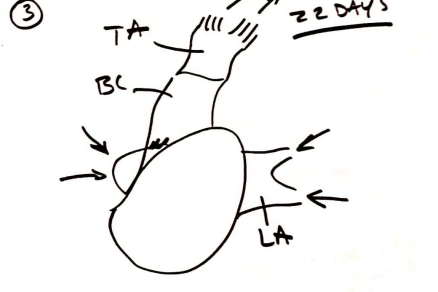

⑤ FOLDED 28D

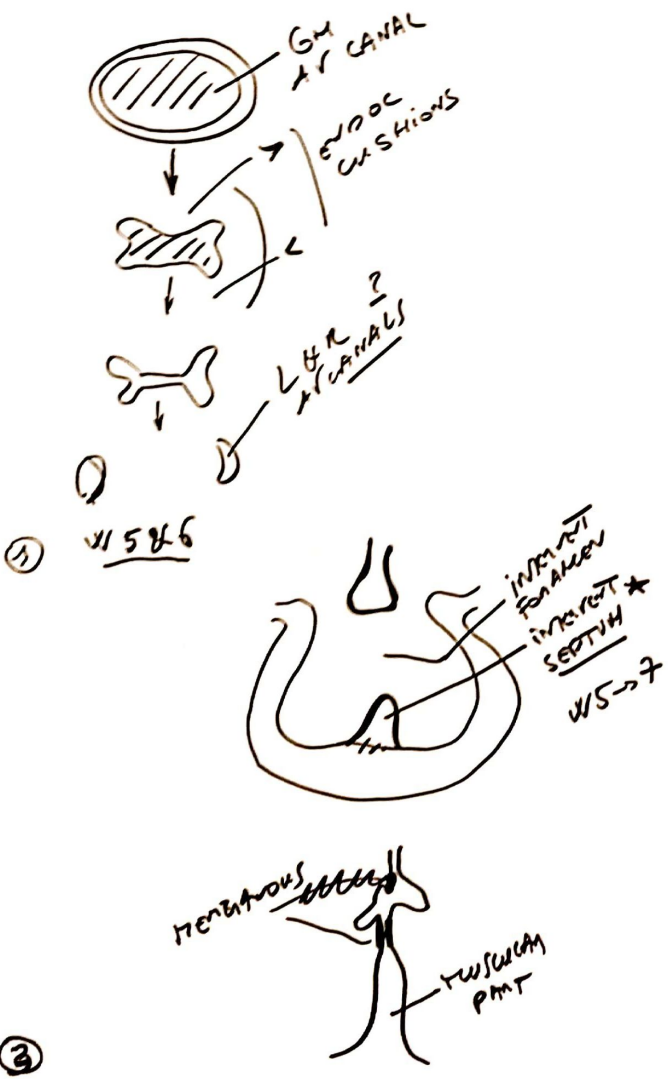

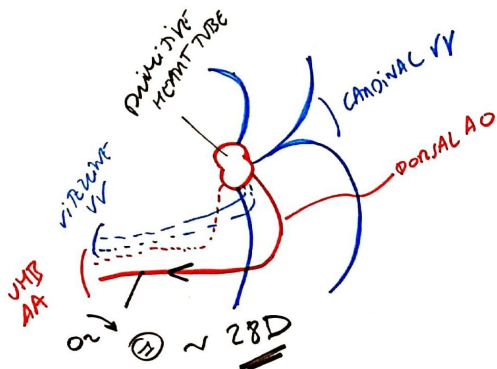

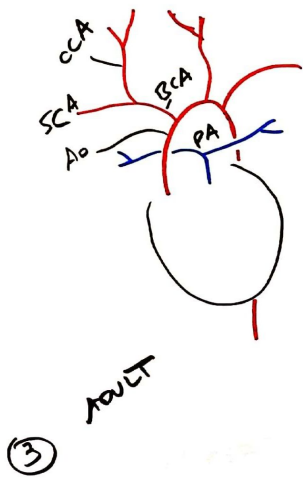

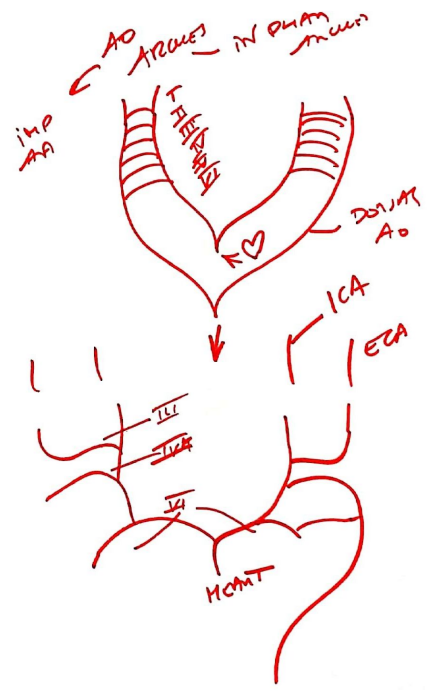

25
 BA VESSELS

2

30
EMBRYONIC
VV



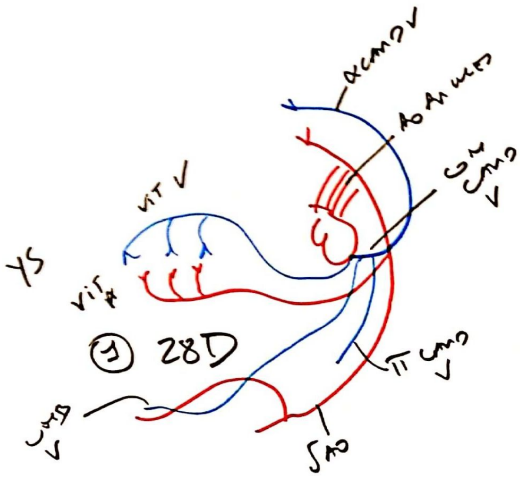

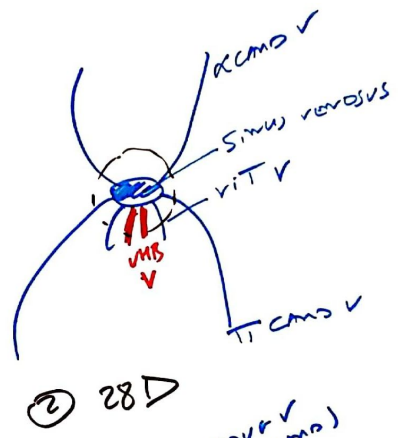

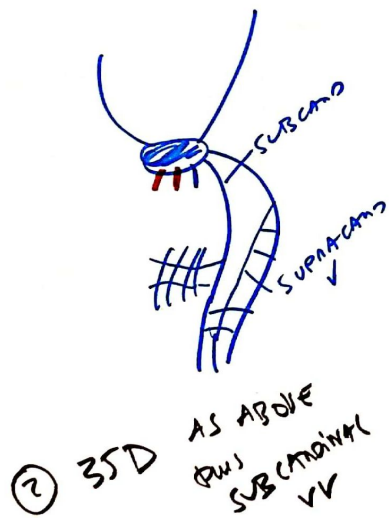

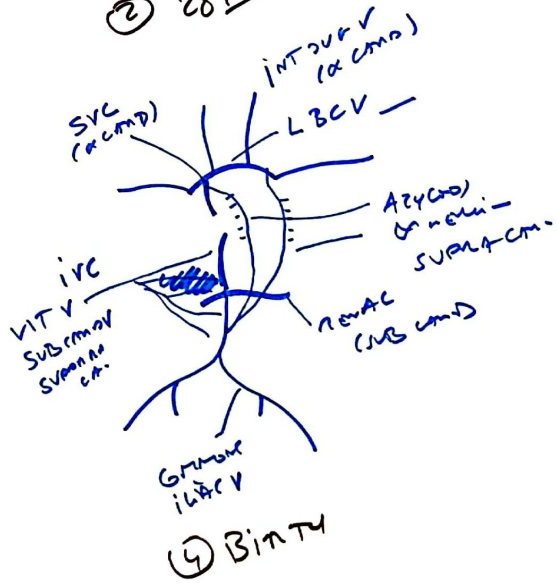

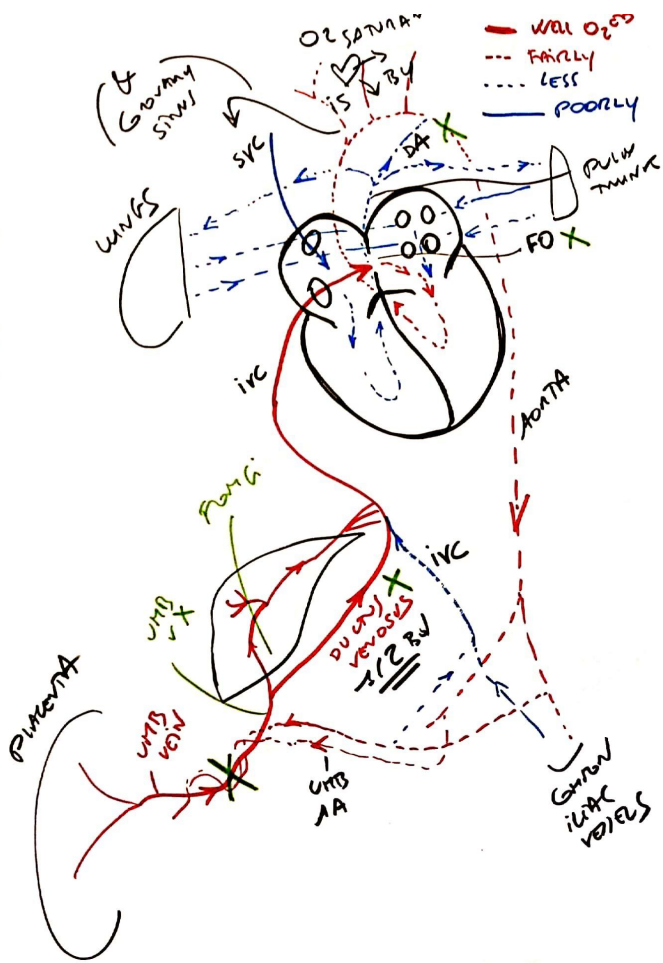

(31)
CHANGED AT BIRTH

32
RESP

① EARLY LUNG BUD FORMATION

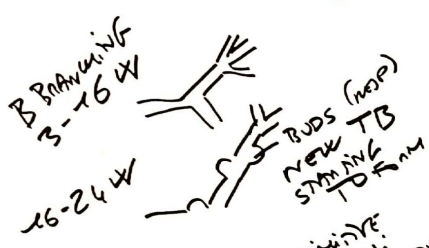

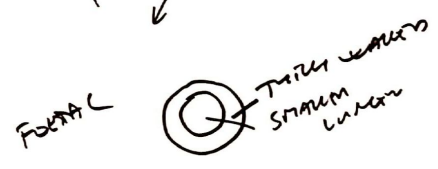

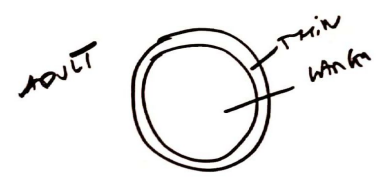

② RESP TREE DYP

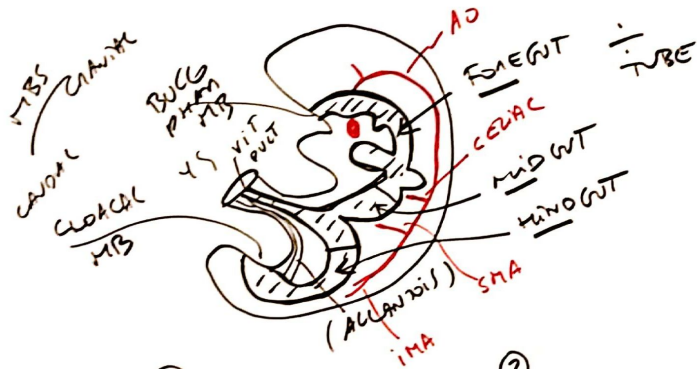

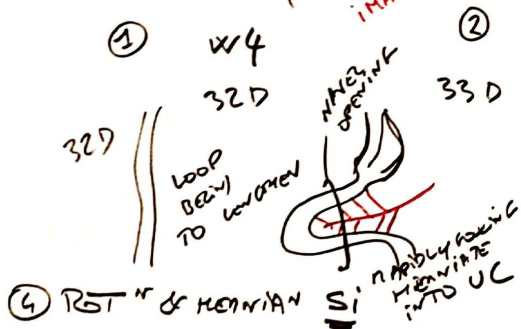

③ ROTATION OF GASTRO ALONG HON AXIS

W4-6







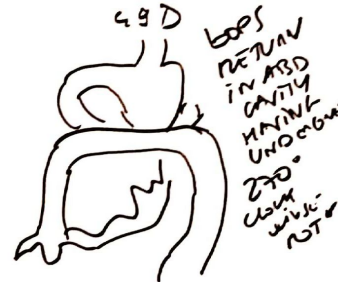

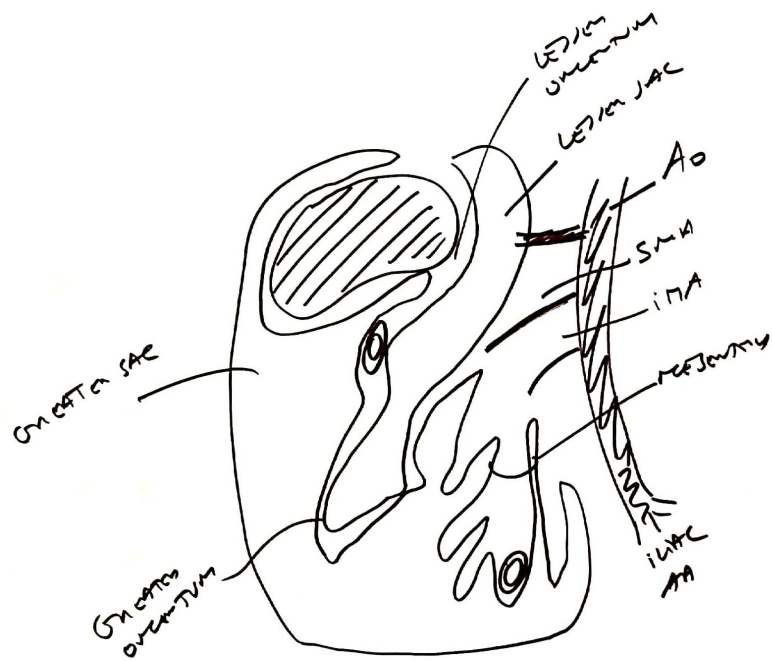

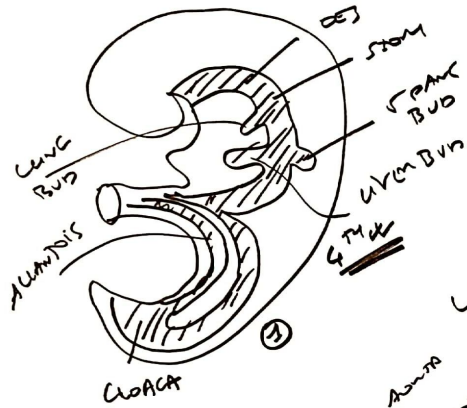

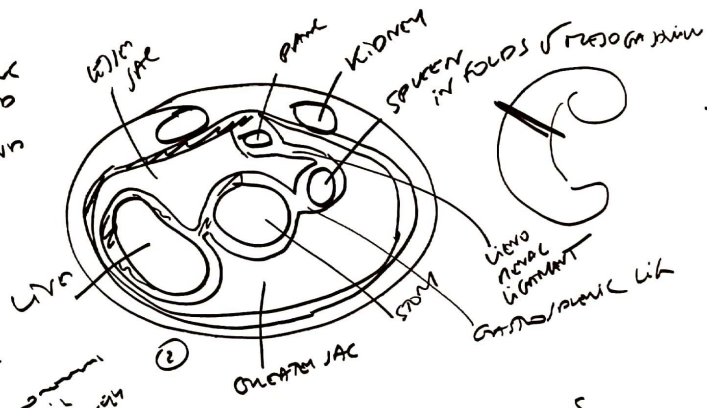

(30)
DIG ASSOCIATED ORGANS



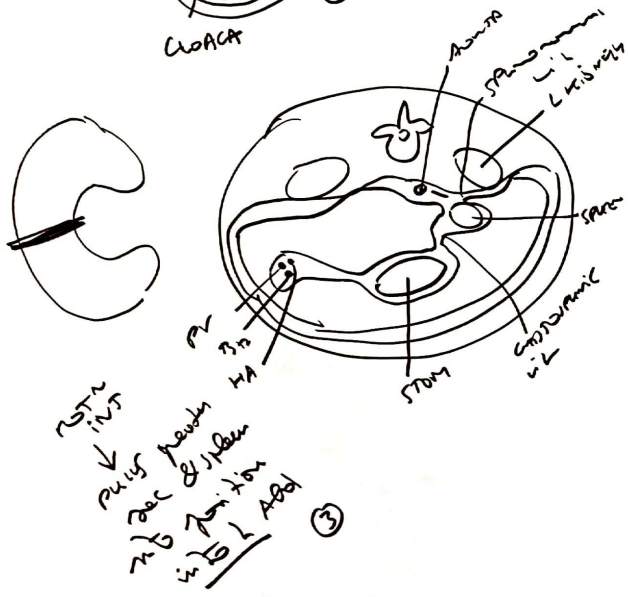

(5) NOT → liver
→ vesicopreloal lig due to V---



② PANG MEET
MEET → LIM NY 30D



TE FISTULA



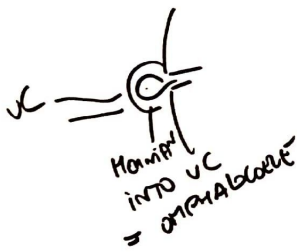

can see nasal cavity
isolated left palate
Diga GORGEAN 35

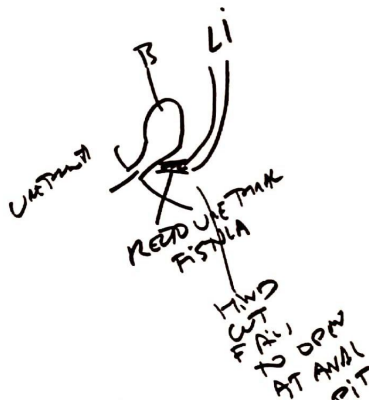

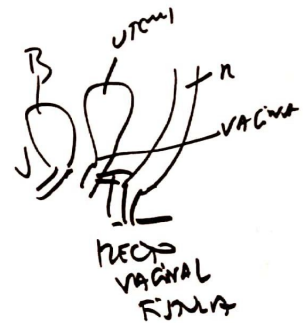

can see
nasal cavity
isolated left palate

35
DIG
GROG/AN

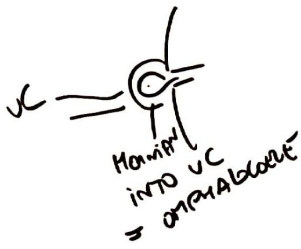

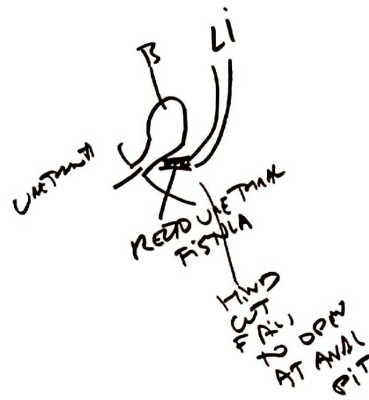

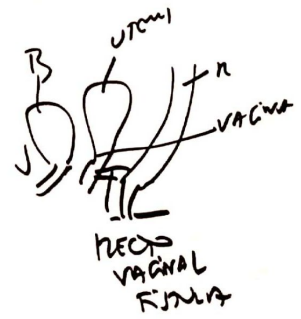

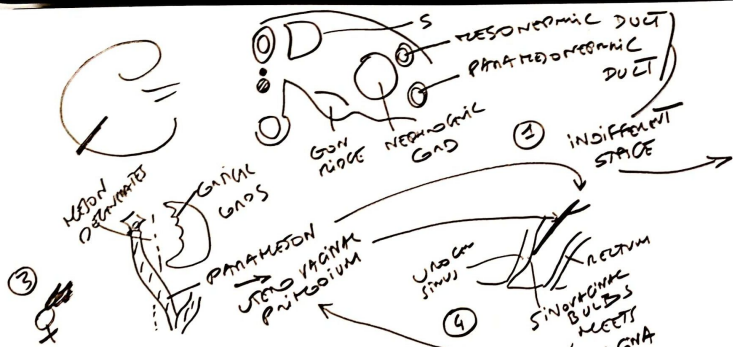

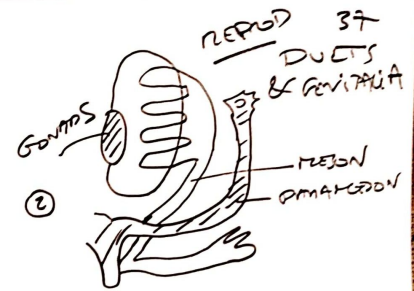

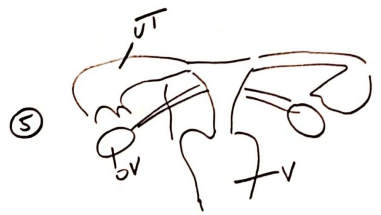

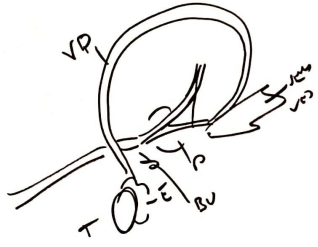

INDIE
4-6-7



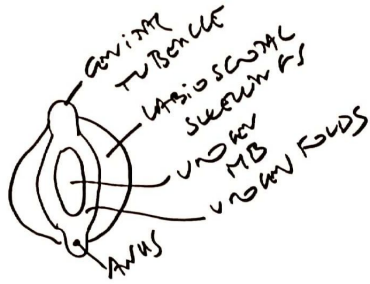

ROUND
11 W

12 W



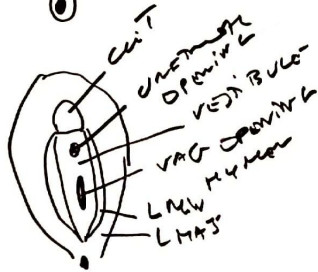

♀

EXTERNAL
GENITALIA



♂





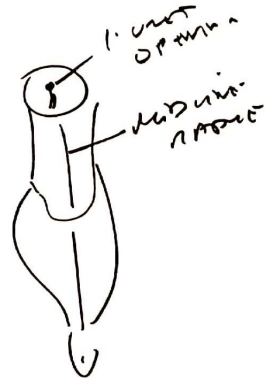

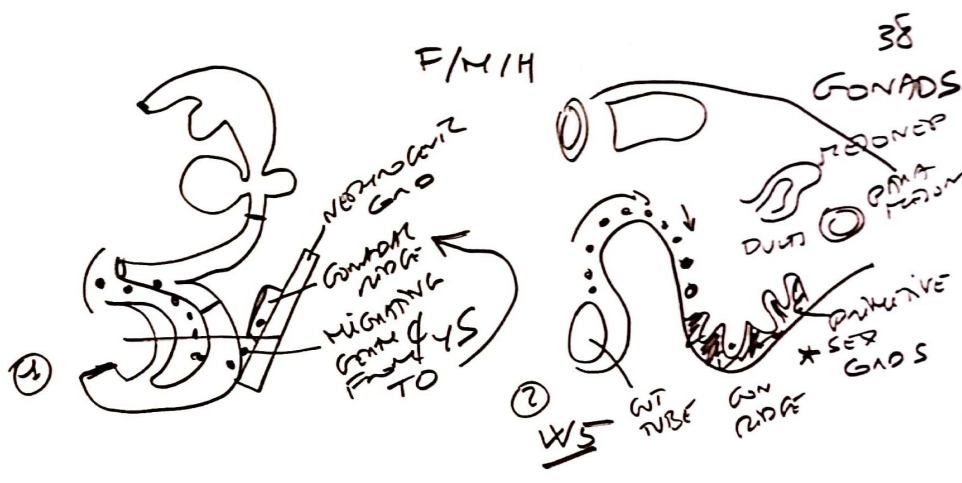

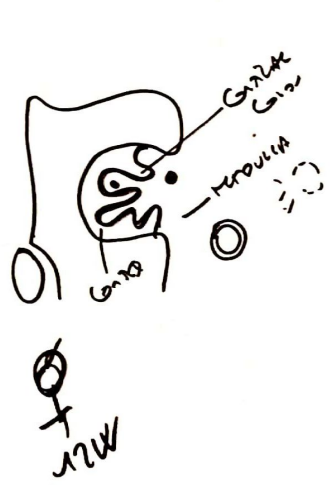

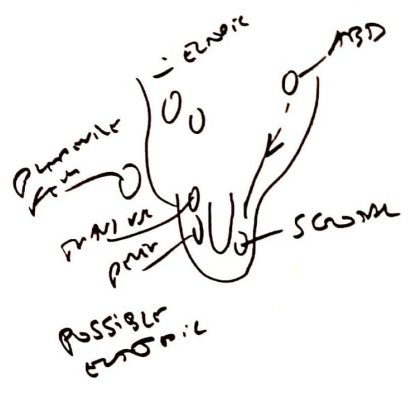

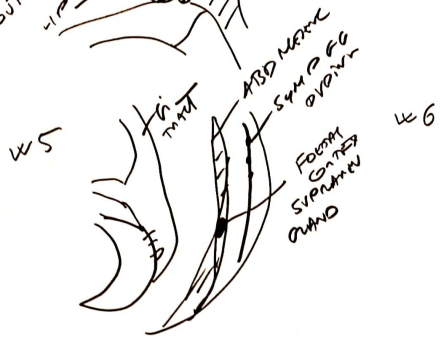

Feet

ADR

84



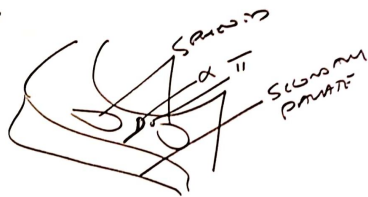

33
ENDOC



PUNCTURE
→ METABOLISM

ONE YEAR
AFTER
BIRTH





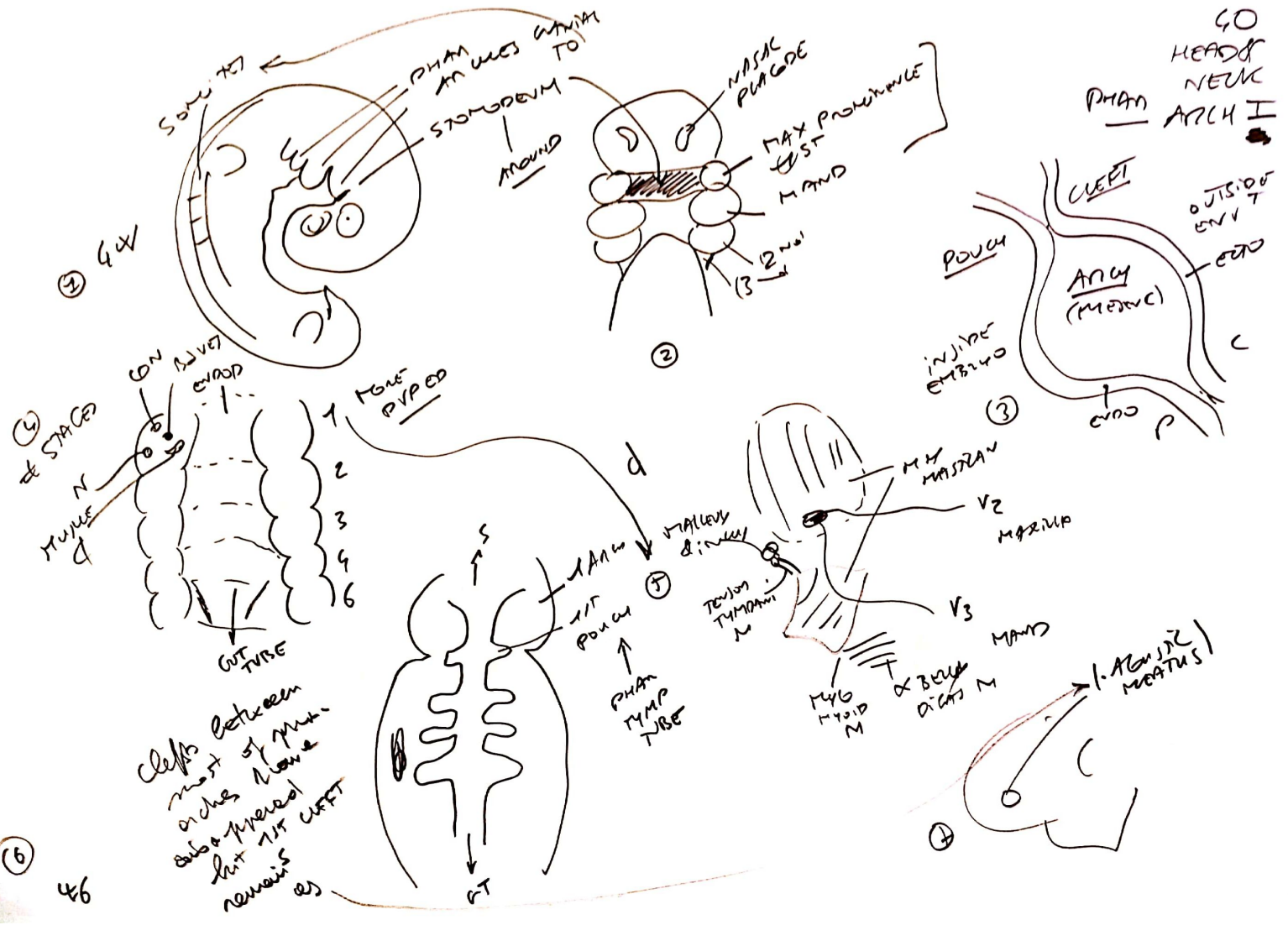

Clefts between most of pharynx sub-merged but air cleft remains



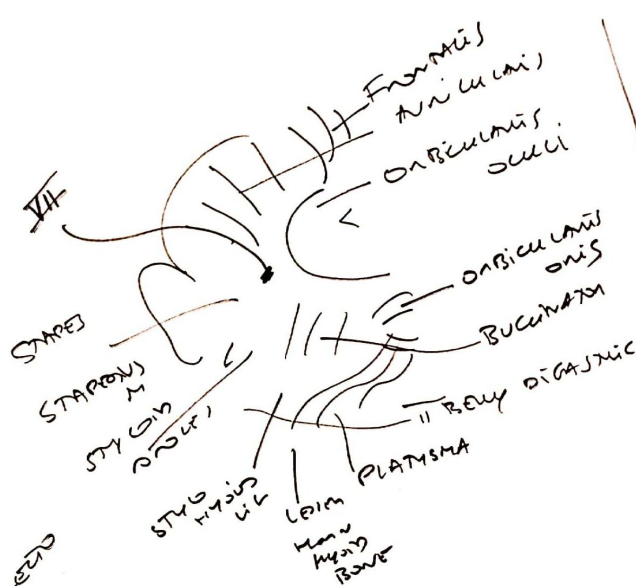

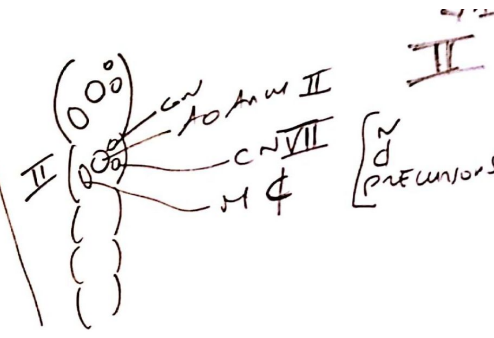

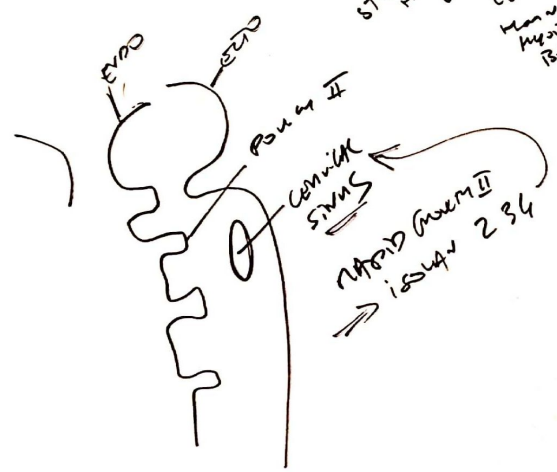

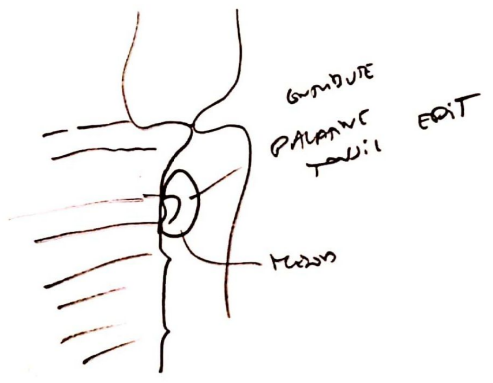

42
III

III () IX

II T Guard

IV () → LAR V X
VI () → NEC LAR V X

(EVASD KEM PALAMMI)

PHAN
GUT
MAY

LAR
CARTILAGE

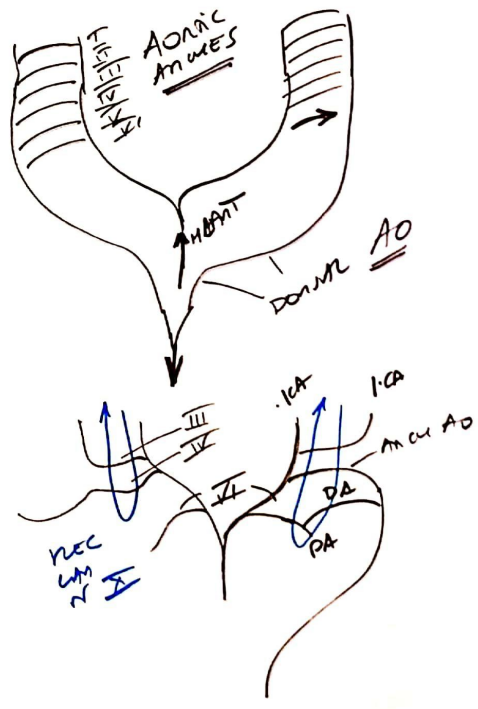

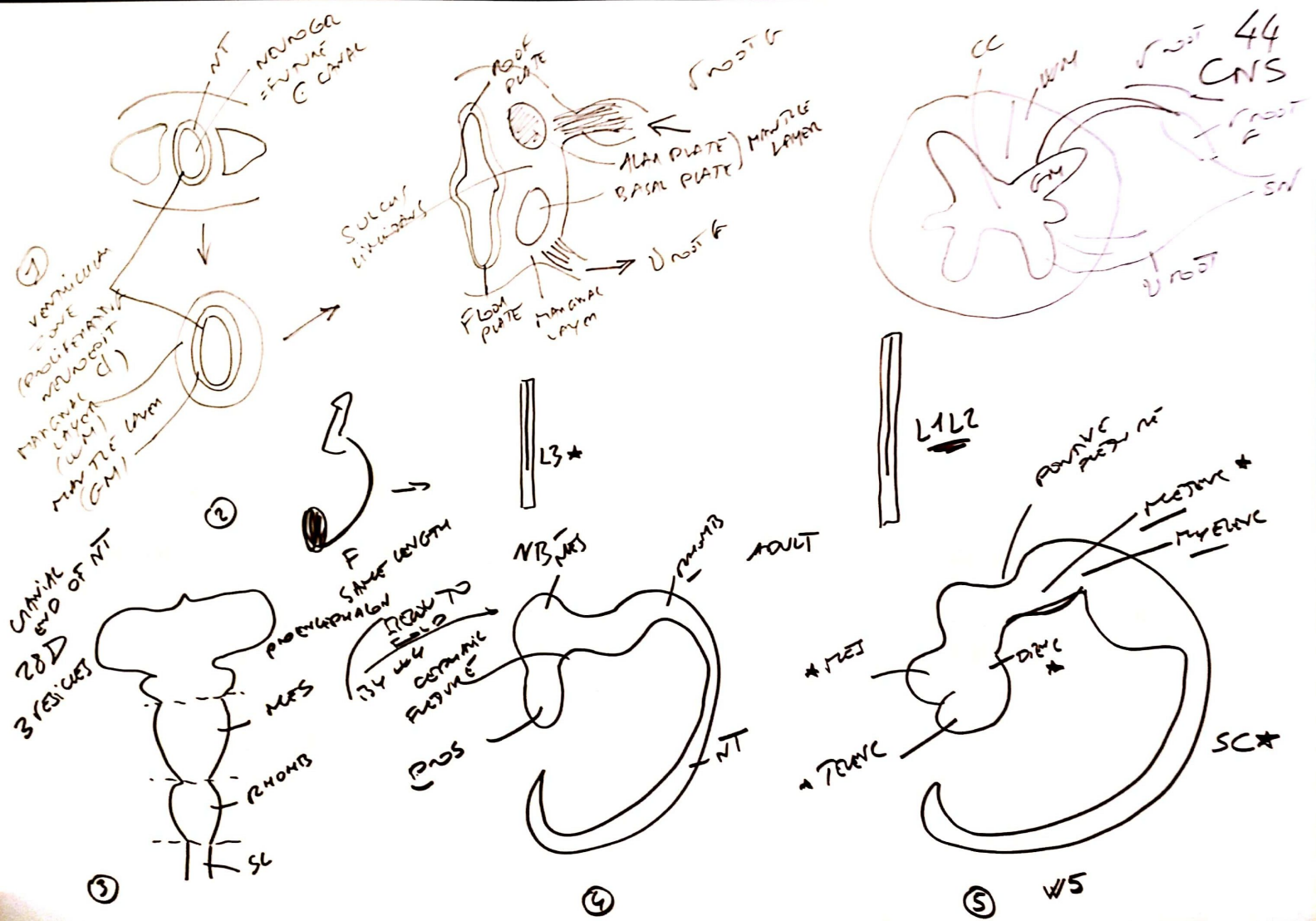

G5
PNS



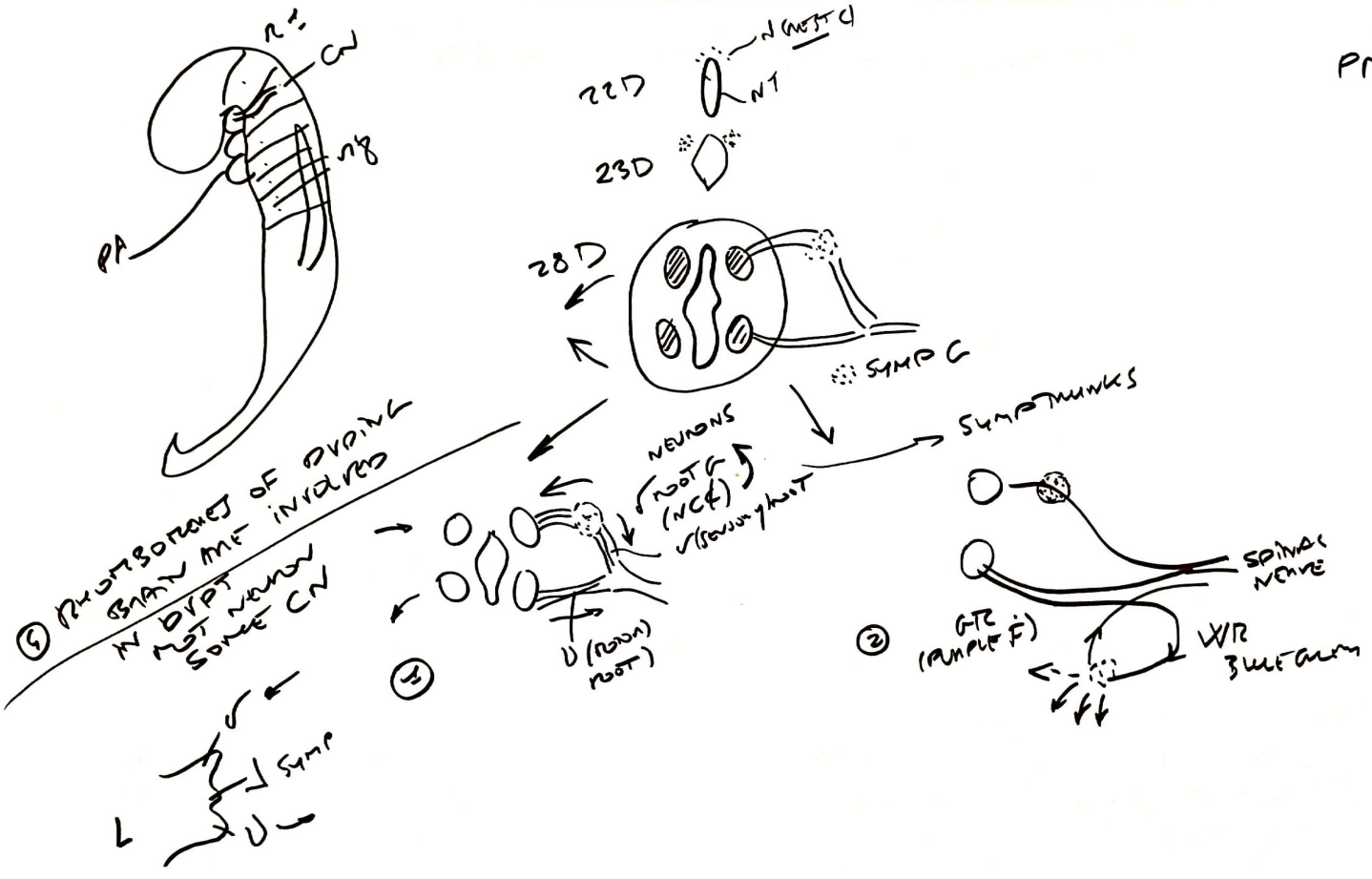

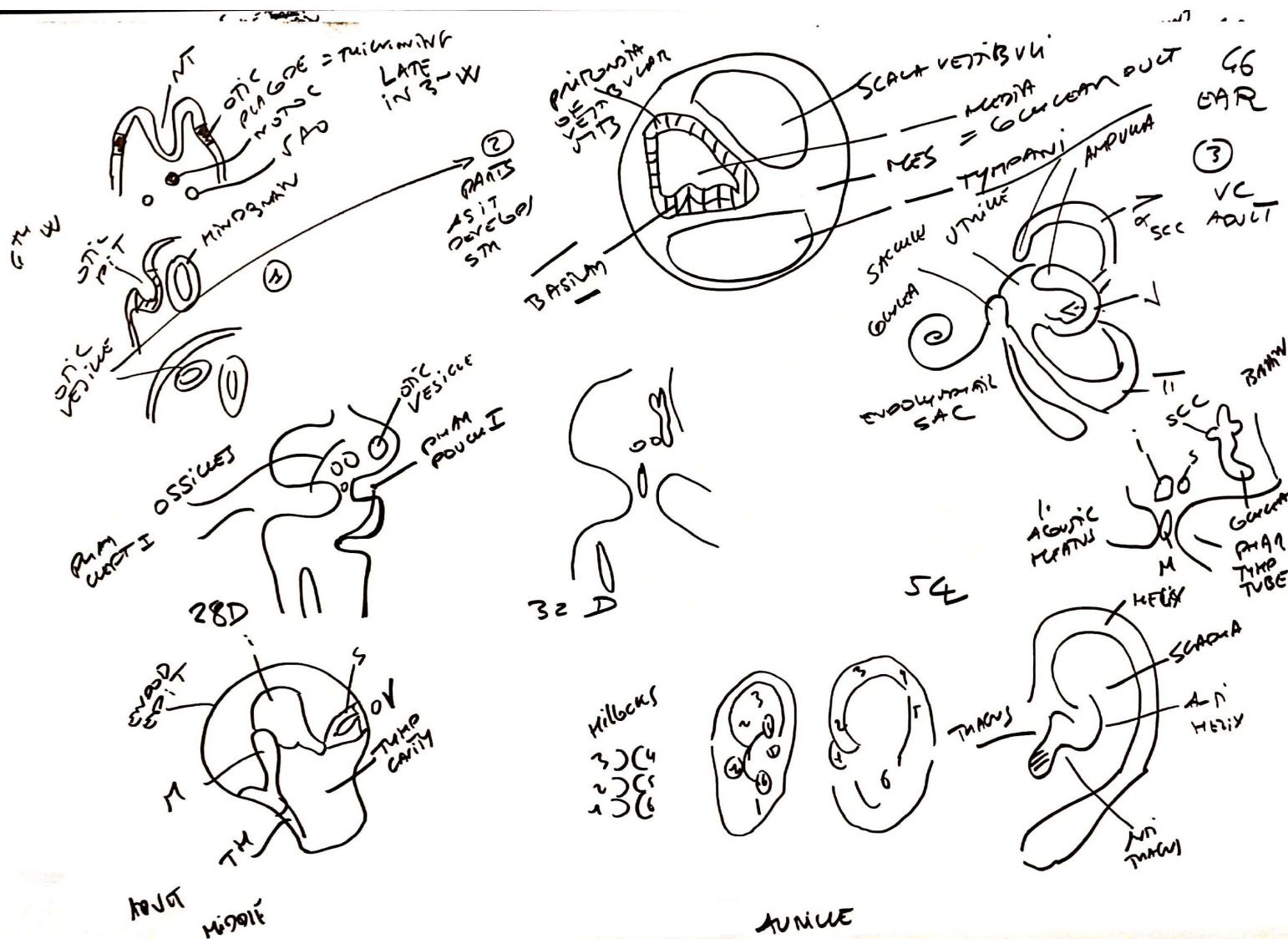

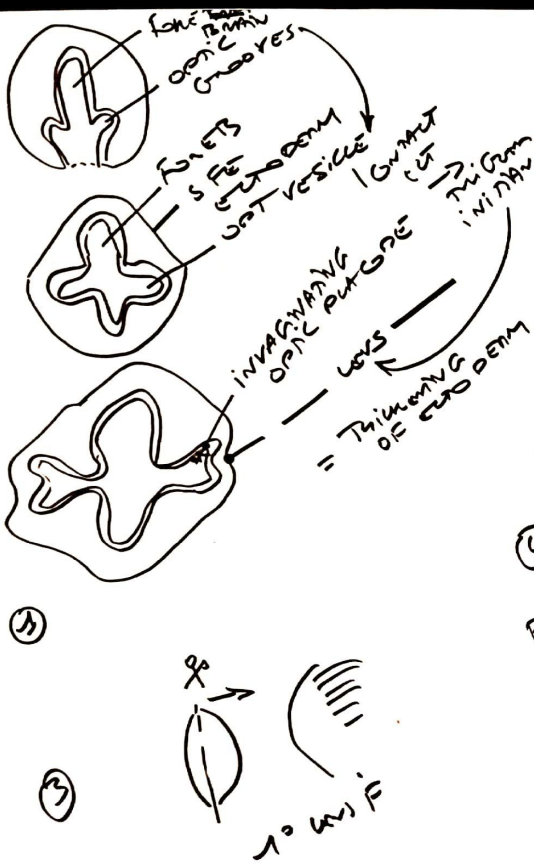

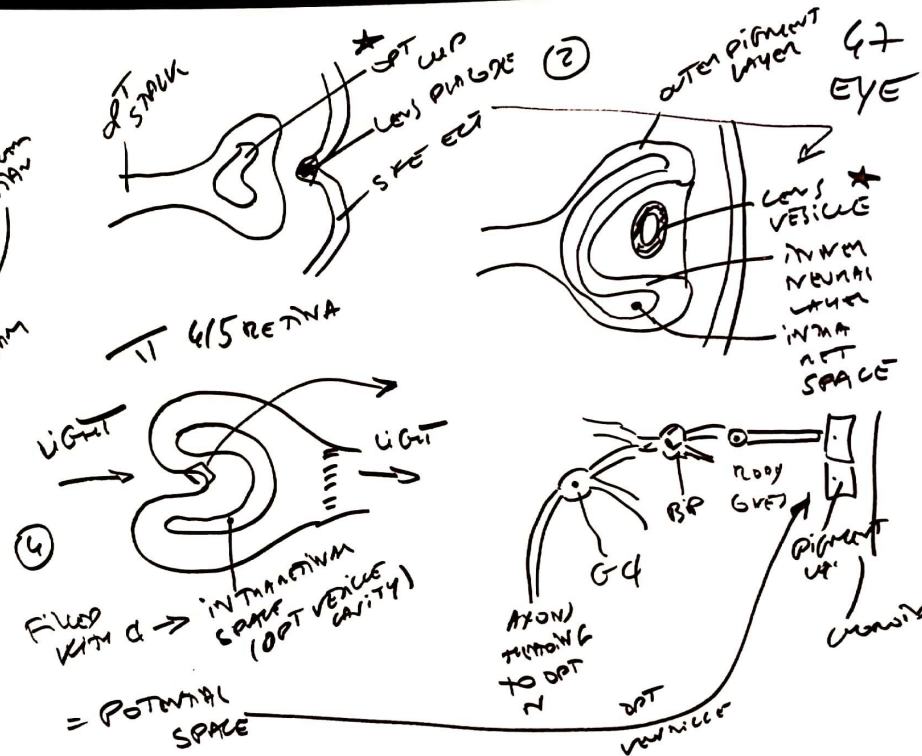

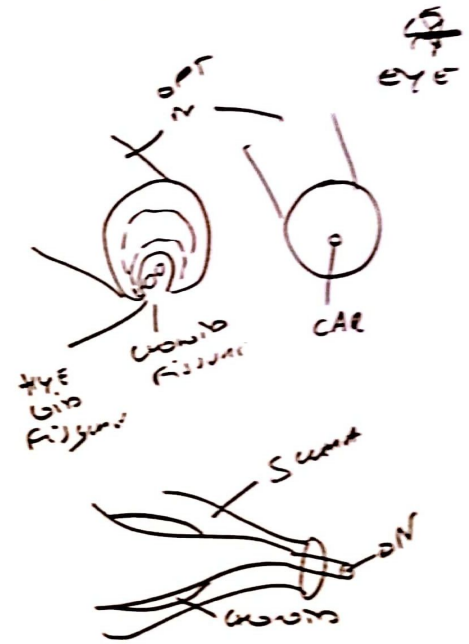

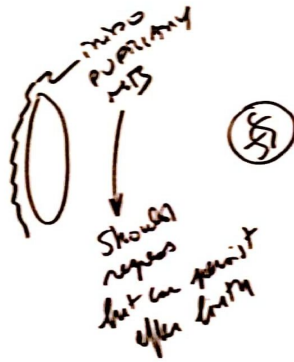

2

① FOET VS SCAN



② 1 & 2nd TRIM SCAN DATES

CE →
PARITY →
④

