HAR

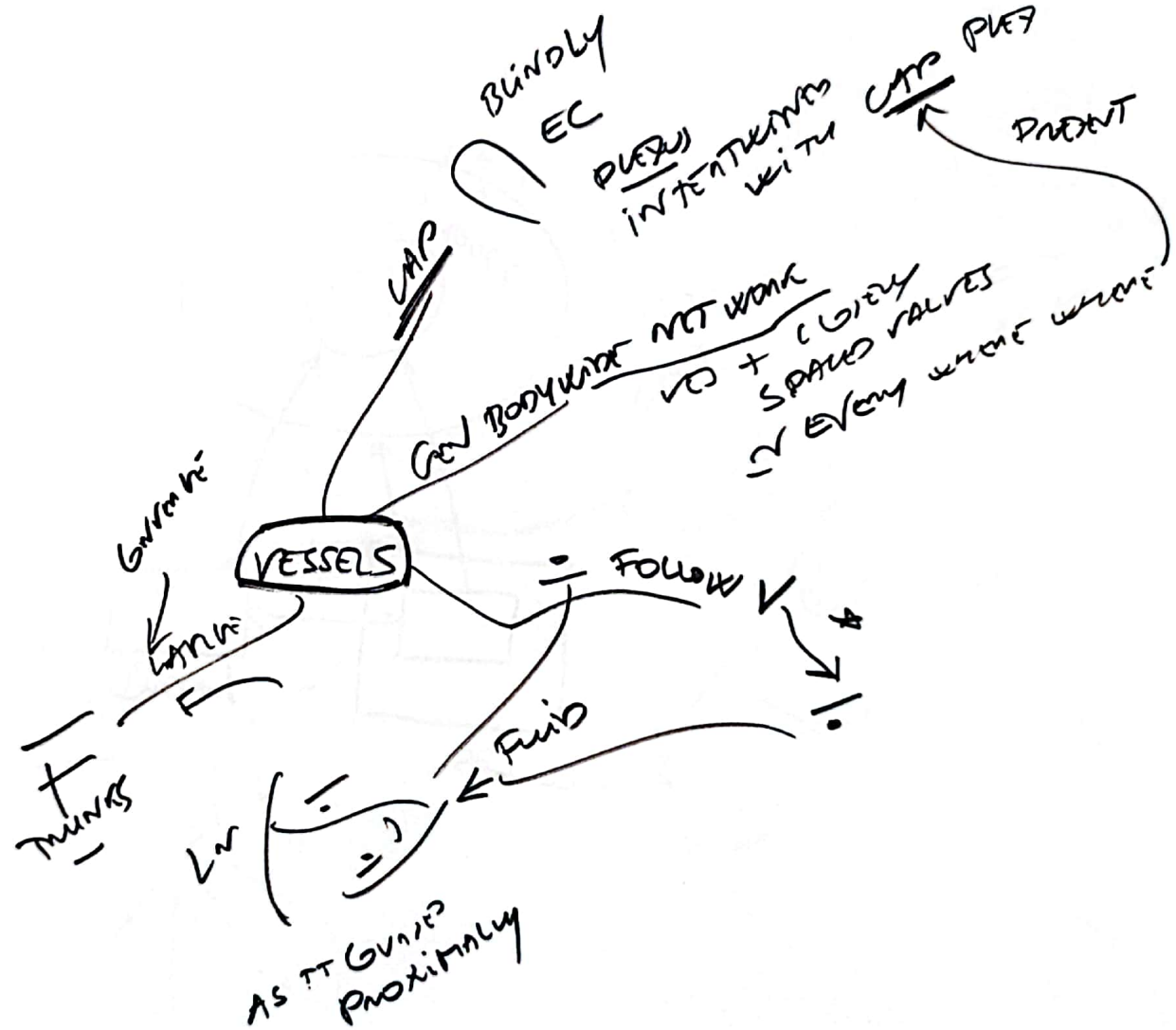

HAR

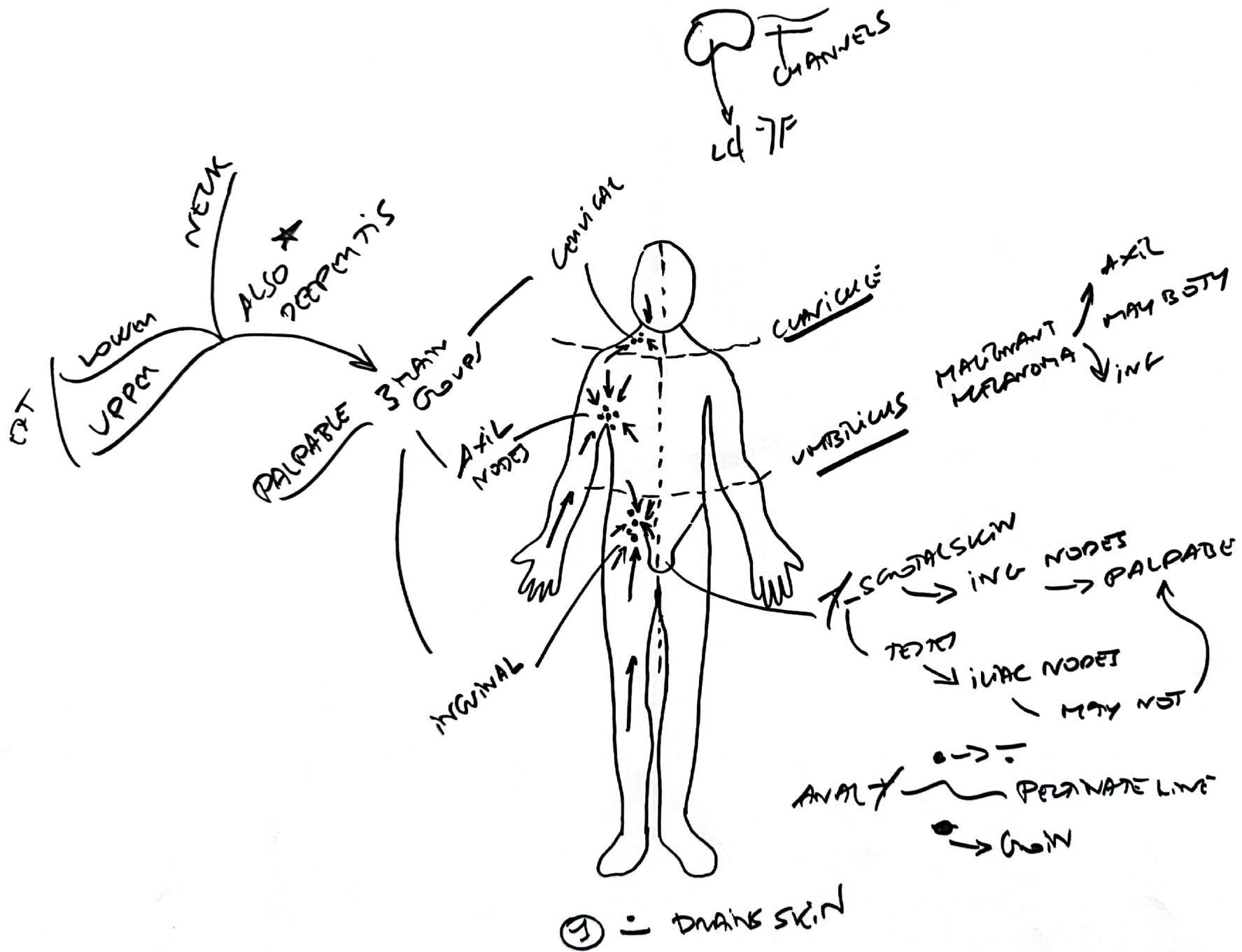

GOL

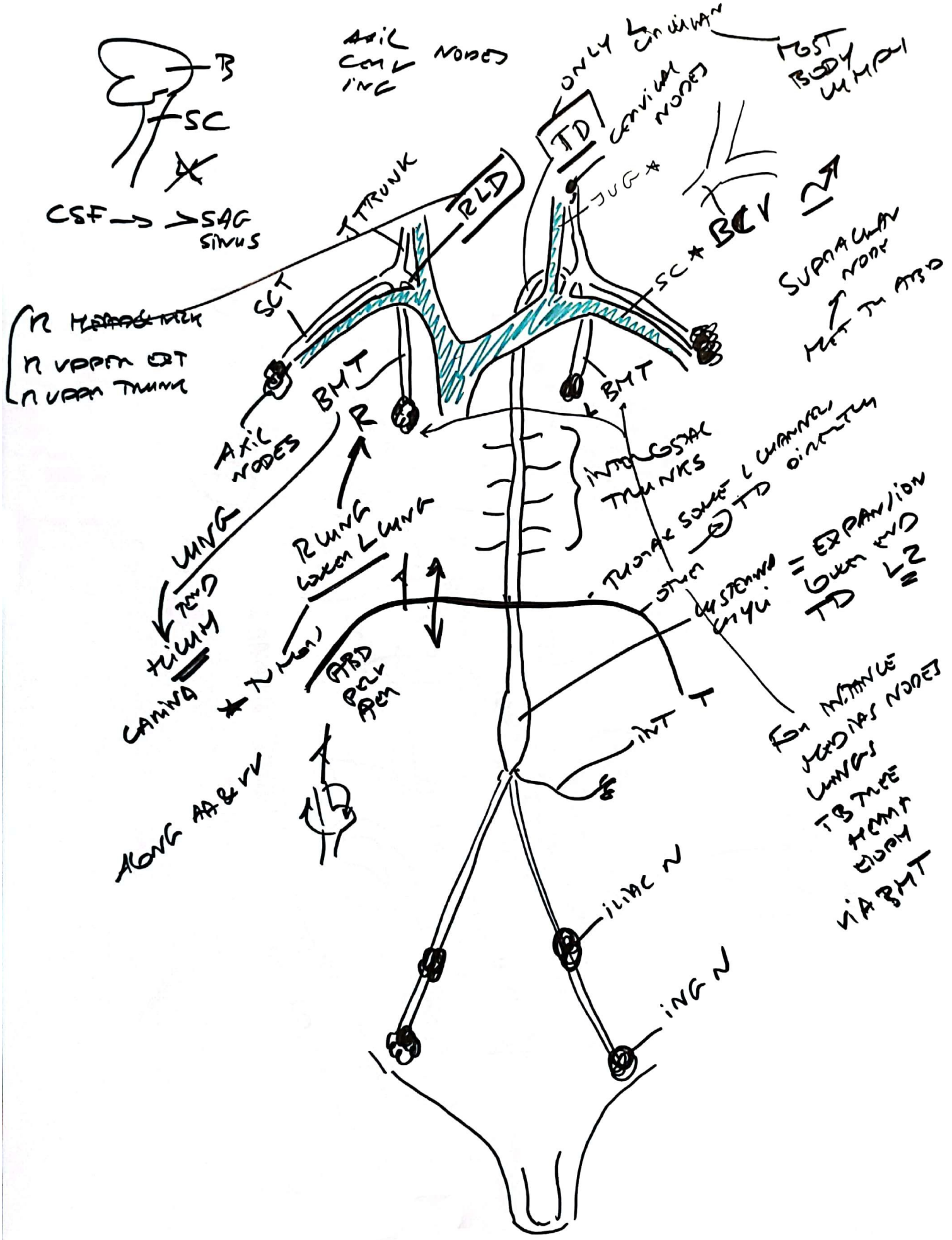

② - → Direct

②

INTRAMAMMARY  
 TUMORS OF MAMMARY GLANDS  
 FOLLOW A TUMOR BULVES  
 & GROWTH OR JOINING  
 OF JOINTS  
 → BACK DIRECTION  
 ↳ IN VISION







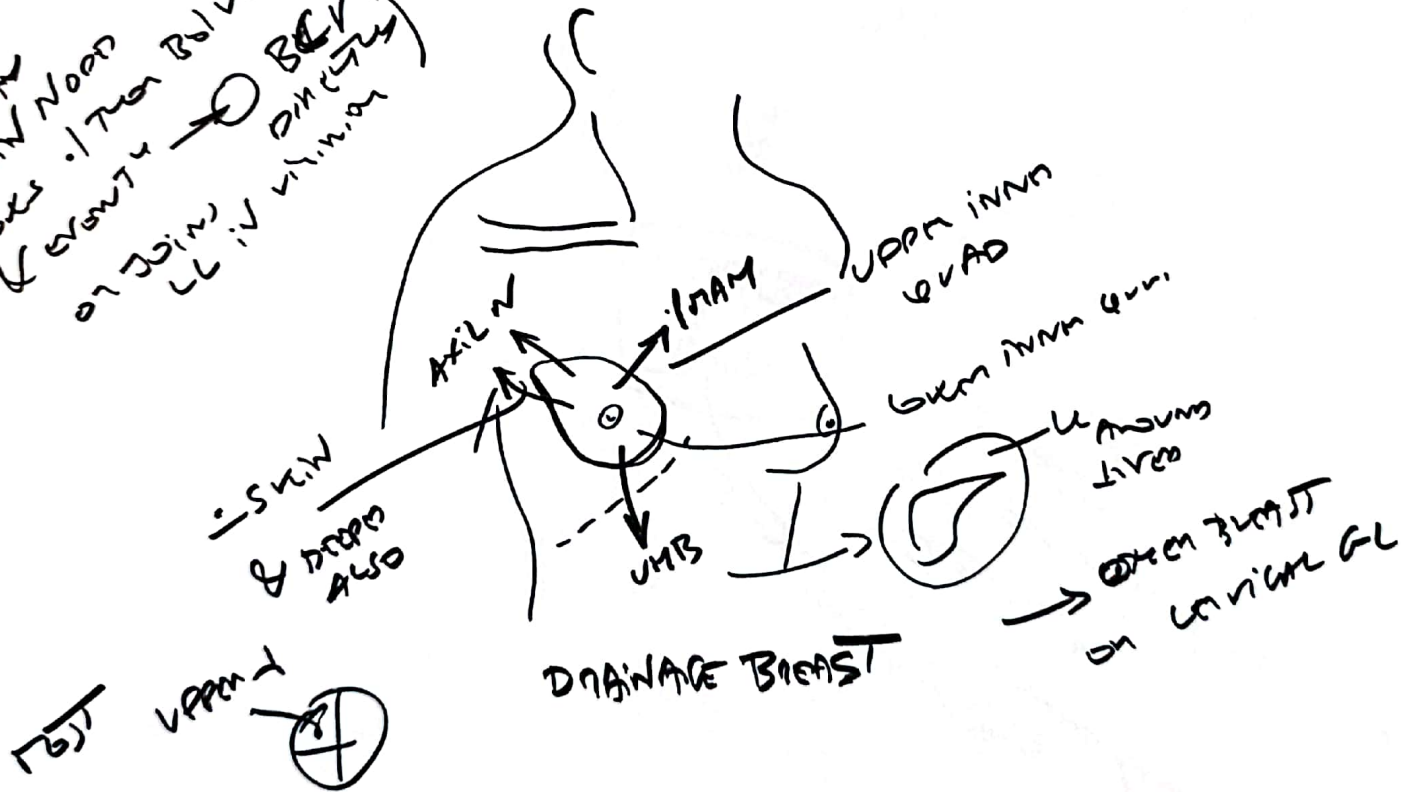

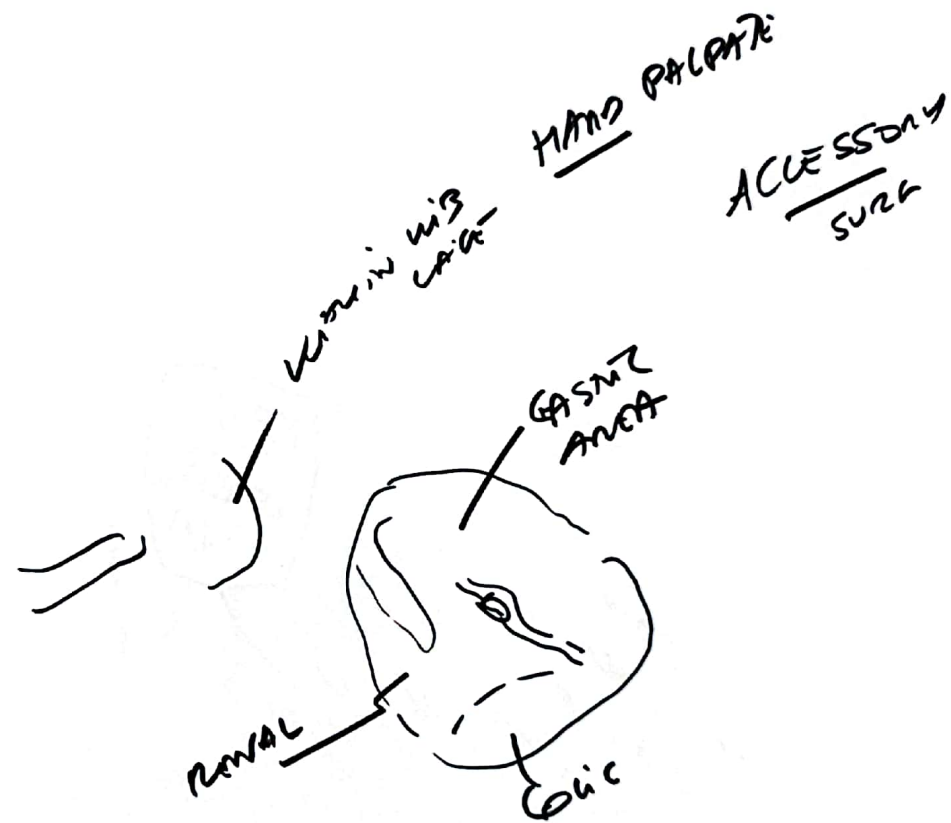

- R SIDE H&N
- RB BCAST (M&A Q)
- RUL / THOR ABD WALL
- R LUNG



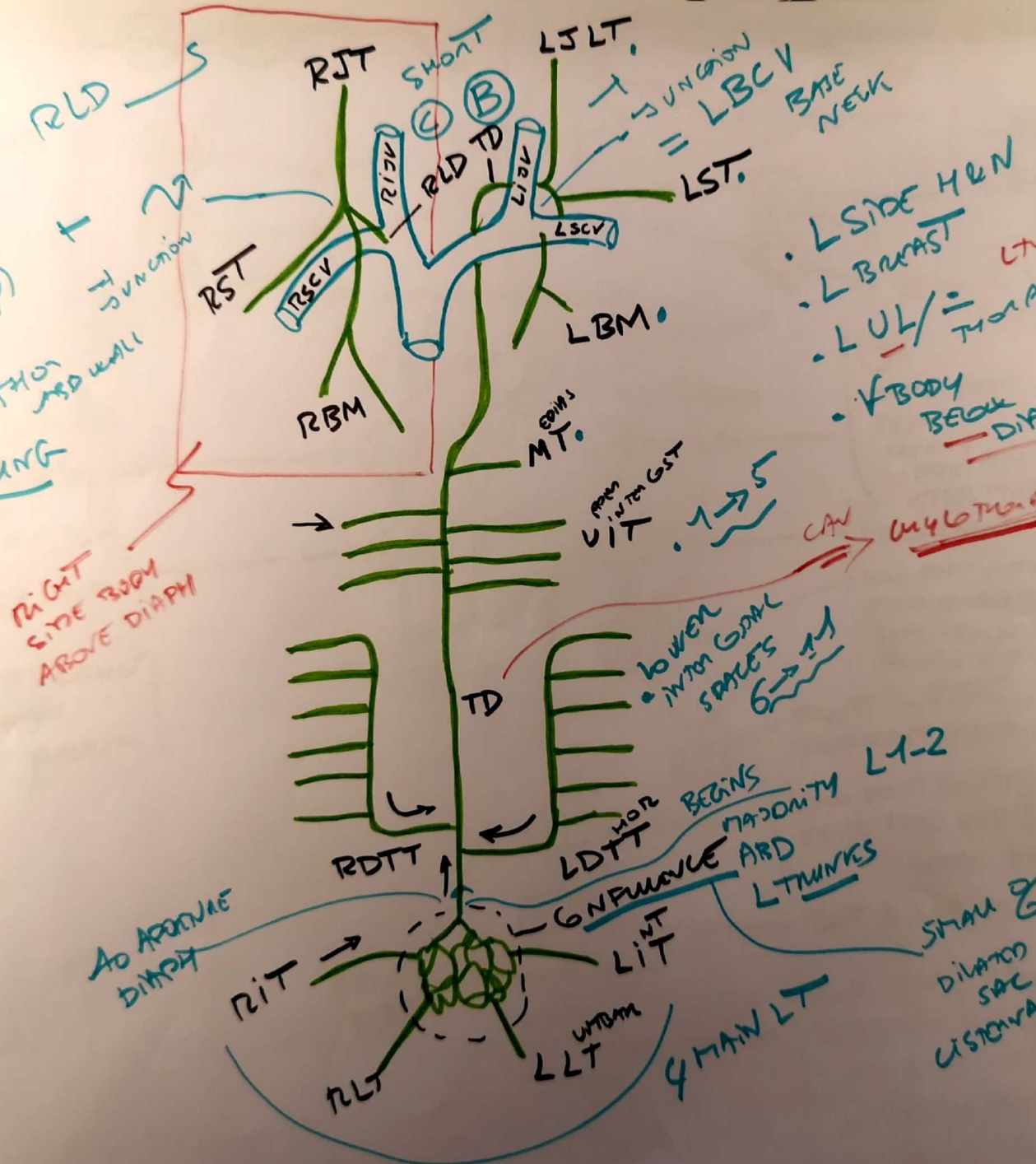

RIGHT SIDE BODY ABOVE DIAPH

FROM VIT 1-5

CAN myo THOR AX

LOWER INTOR SPACES 6-11

BEGINS MAJORITY L1-2

GN PULMONARY ABD LTRUNKS

SHAN & DILATED SAC CISTERNA chyli

- L SIDE H&N
  - L BCAST
  - LUL / THOR ABD WALL
  - V BODY BELOW DIAPH
- GENERAL FEATURES DRAW ECF
- ↓
- VENOUS
- BLOW SC

R

UPPER

R LUNG



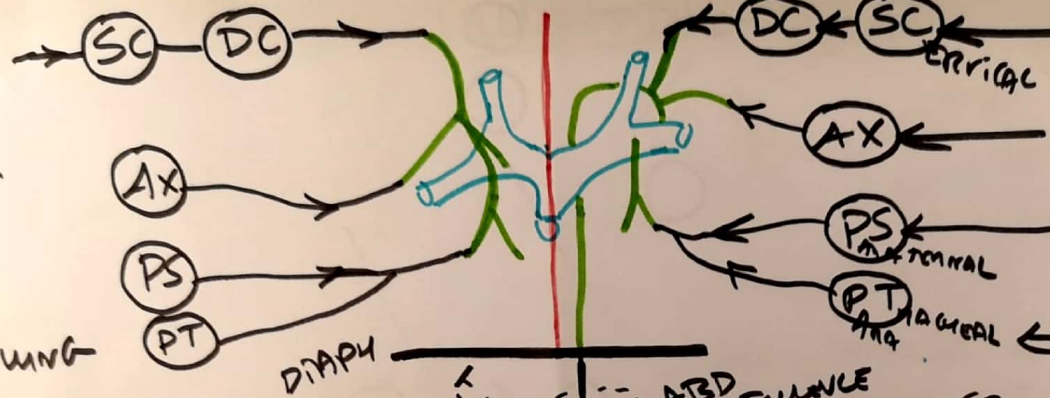

L HEAD & NECK  
 L UPPER LIMB  
 L BREAST (A & QUA D)  
 L BREAST (M -)  
 OD  
 L LUNG (LOWER LOBE)  
 HEART

STOM & DUOD  
 LIVER  
 GALL B & BD  
 PANCREAS

TEST + ILIUM

APP & COLON  
 GLOW  
 UPP RECTUM

DIAPHR  
 ABD CONFERENCE  
 LT LUMBAR



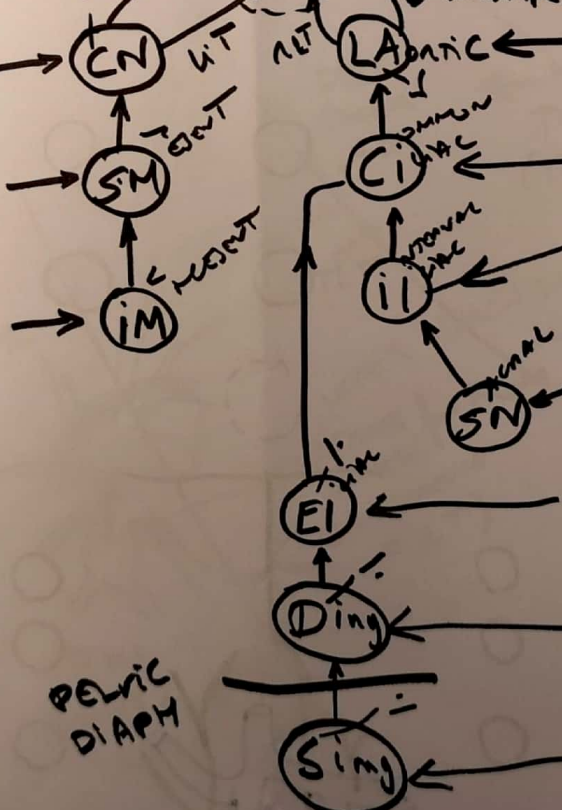

UPPER PART UTERUS  
 TESTO  
 ORARY  
 UPP PART UTERUS  
 UTER TUBES  
 MID PART UTERUS  
 LOW PART UTERUS / VAIN BROAD / LOW PART RECTUM  
 ANAL CANAL / ABOVE PL / DUCTUS DEF SEM /  
 SEM VESICLE / EDAC DUCT / PROSTATE /  
 PENILE ENITLES & URETHRA / LOW  
 PART UT & VENVIX - VAGINA - UPP  
 - MID  
 LOW PART UTERUS / VAIN BROAD / DUCTUS DEF SEM  
 VESIC EDAC DUCT / UPP PART UTERUS & CERVIX  
 UPP PART VAGINA  
 LIT & LAB MIN / T. GLOW LIMB  
 ANAL CAN (BELOW PL)  
 SCROTUM & SKIN PERIS  
 LOW PART VAG (BELOW HYM)  
 VULVE & PENIS SKIN  
 LOWER LIMB

PELVIC  
 DIAPHR

DUD



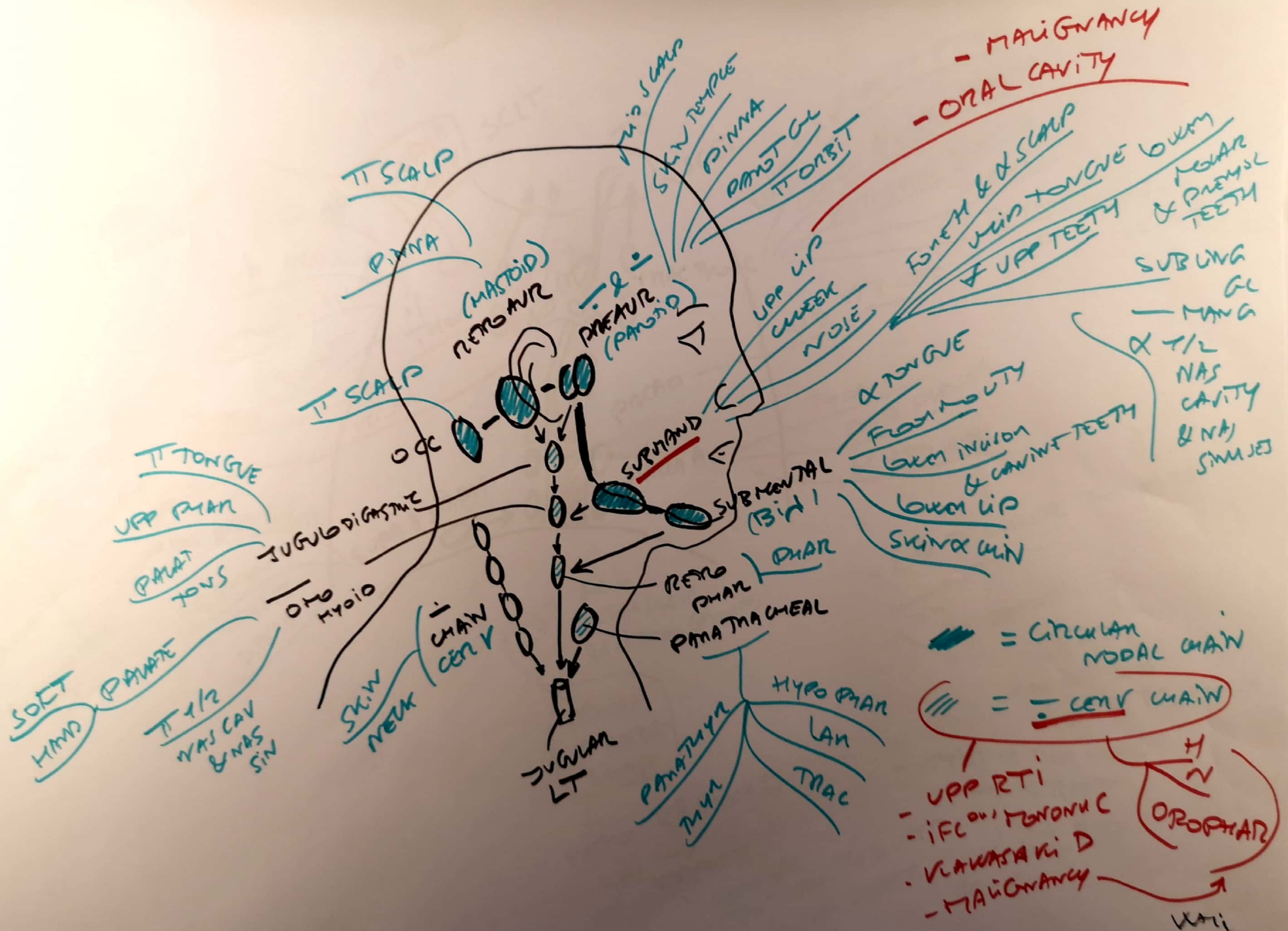

= CIRCULAR NODAL CHAIN  
 = CERV CHAIN

- UPPER RTI  
 - IFC OR TONGUE  
 - KAWASAKI D  
 - MALIGNANCY  
 OROPHAR  
 H  
 V  
 Wti





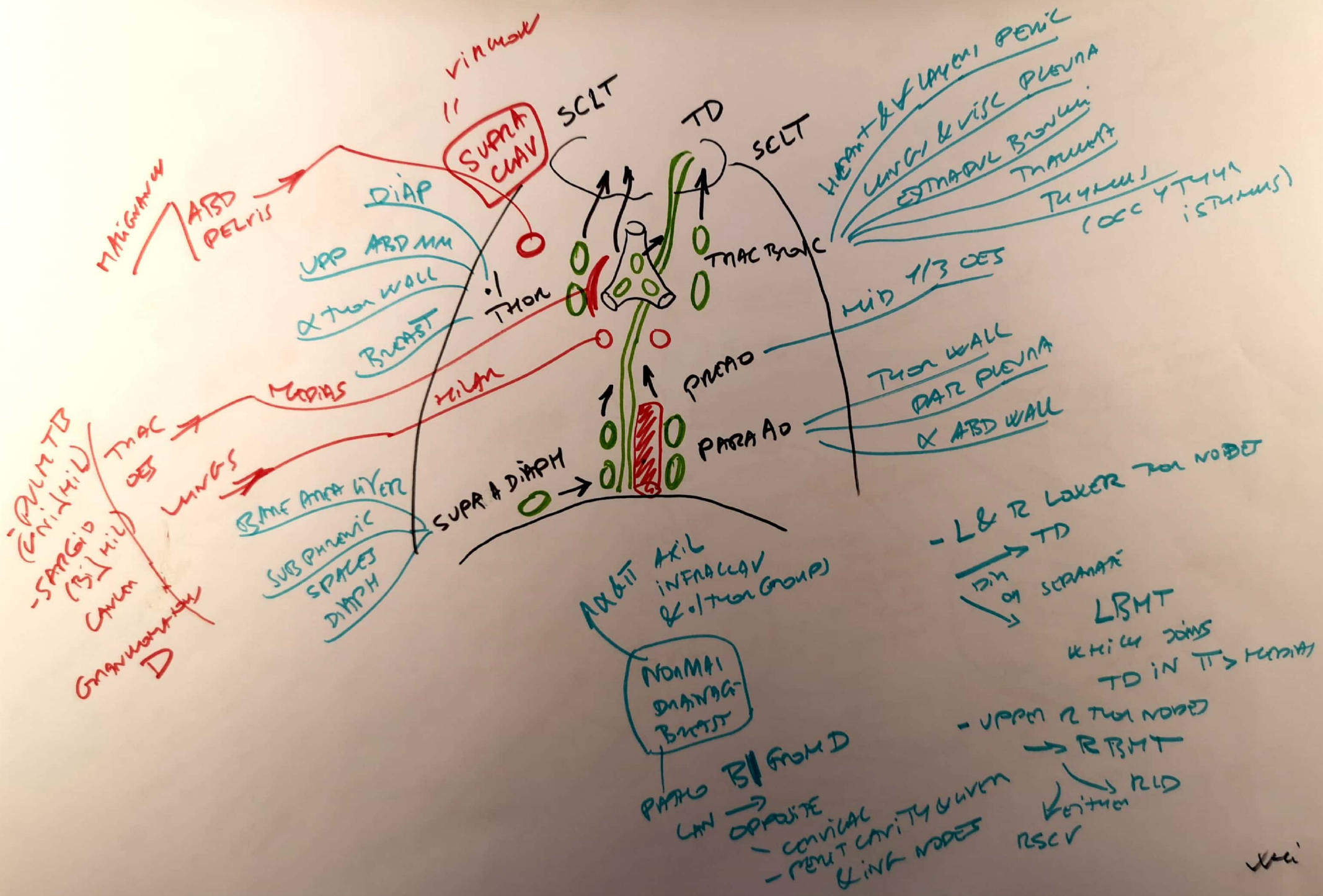

# ACROSSORY X1





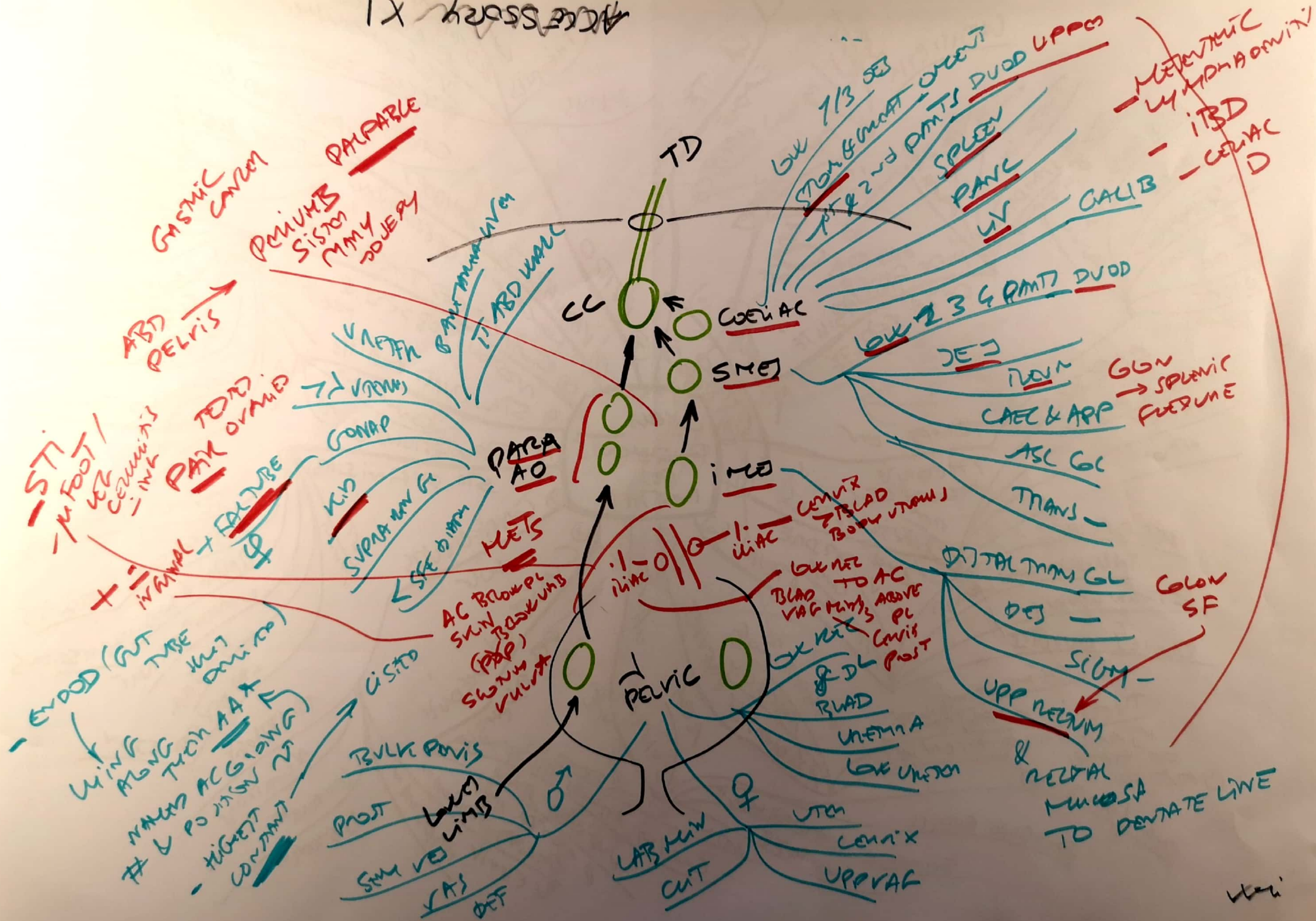

Met EMP  
MASITIS

SKIN ABOVE UMB  
BREAST  
UL

AXIL GROUPS

LOW NECK  
SKIN  
UPP  
T101 WALL  
BREAST

INFRA CLAV

SC LT

APICAL ATT NF  
MINDS

HAND  
FORE ARM  
ARM

PERICLAV

BREAST  
& T101 WALL  
UPP & ABD WALL

SUPRA T101

(SUB SCAPULAR)

T101 WALL  
TAIL BREAST

SKIN &  
FOREARM  
& HAND

UPP  
TT ABD WALL

OPIT T101  
HAMB  
FOREARM  
ZOSYPHUS

mi

~~Sketchy~~

